



OPR. DR.

ENES AGAH
KODALAK

ESTETİK VE PLASTİK CERRAHİ



- KARADENİZ TEKNİK ÜNİVERSİTESİ TIP FAKÜLTESİ
- ONDOKUZ MAYIS ÜNİVERSİTESİ TIP FAKÜLTESİ

PLASTİK REKONSTÜKTİF VE
ESTETİK CERRAHİ A.D.

- TPRECD- TÜRKİYE PLASTİK REKONSTÜKTİF VE ESTETİK CERRAHİ DERNEĞİ
- EPCD- ESTETİK VE PLASTİK CERRAHİ DERNEĞİ
- ISAPS- INTERNATIONAL SOCIETY OF AESTHETIC PLASTIC SURGERY



Dr. Enes Agah Kodalak,

[Profile Link](#)

Associate Member

ISAPS Directory Clinic/Hospital/Office:

MedicalPark Hospital

ISAPS Directory Department: Plastic Surgery

ISAPS Directory Address Country: Turkey



ISAPS MEMBERSHIP

ESTETİK CERRAHİ

After



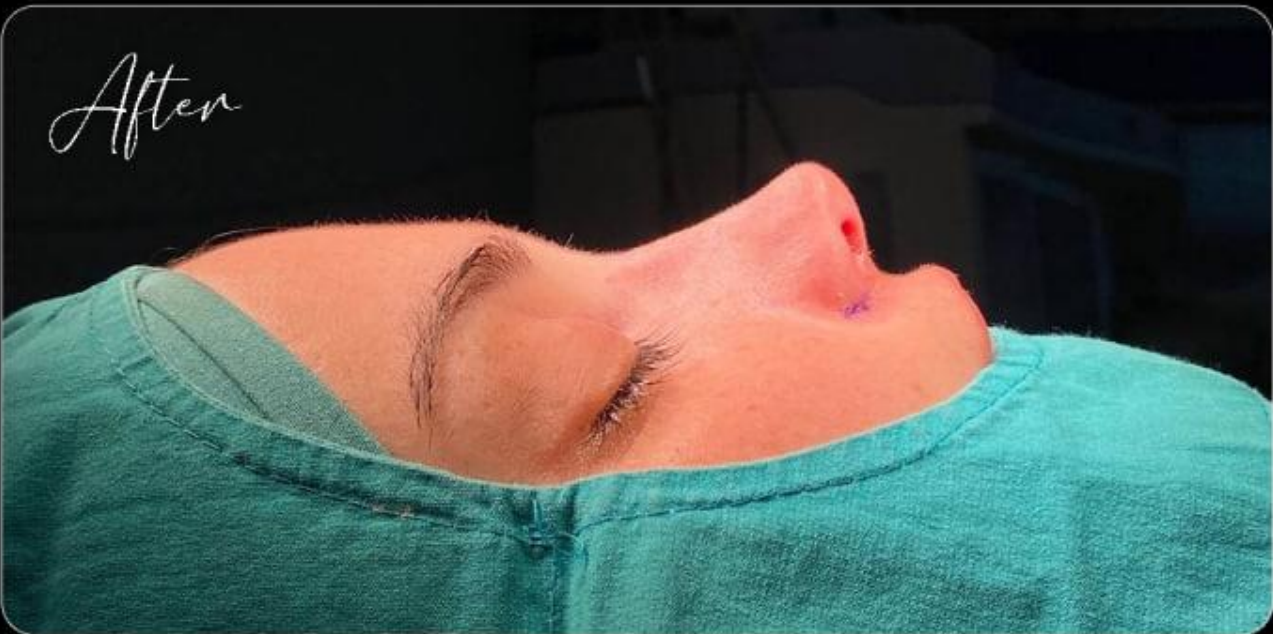

Before



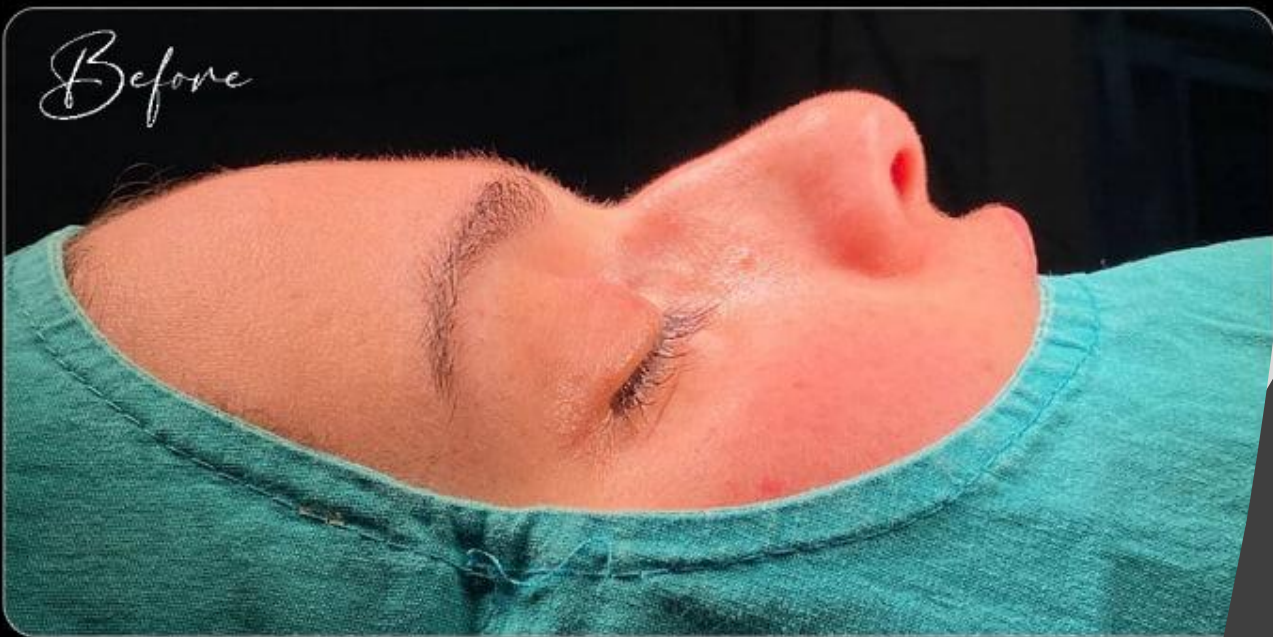

Rinoplasti



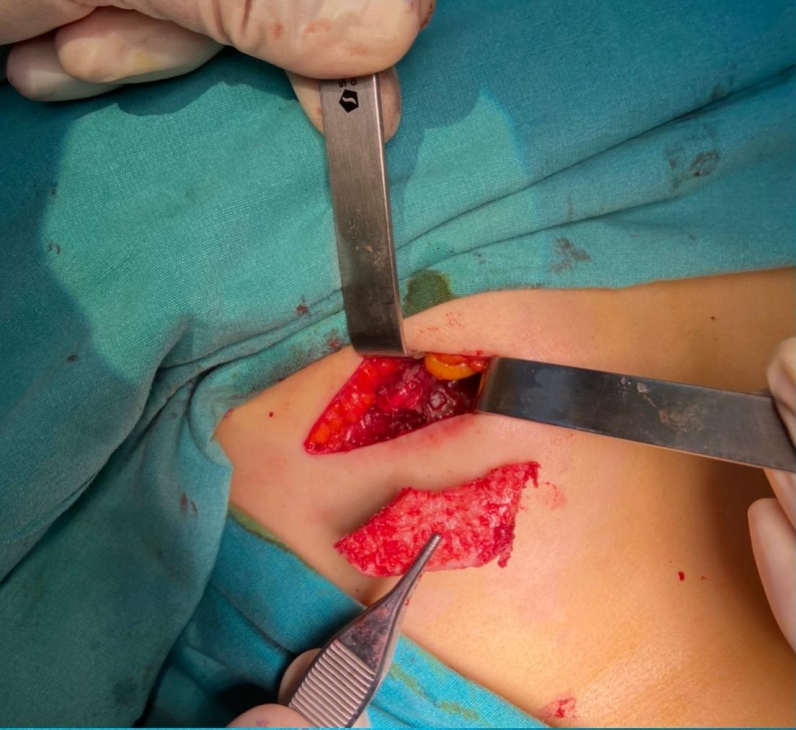

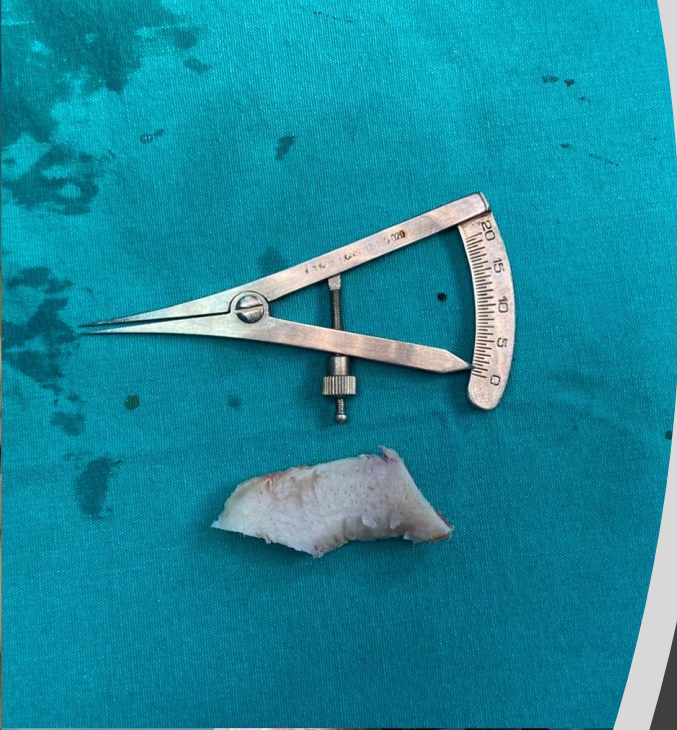

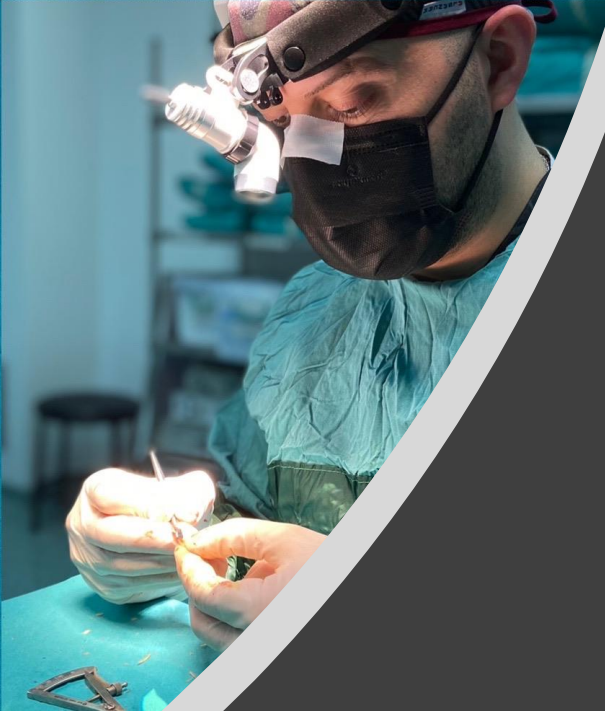

Revizyon
Rinoplasti-
Kaburga/kosta
grefti

Profiloplasti

1. AY



Profiloplasti

Profiloplasti

• Alın • Burun • Çene • Gıdı Esteti



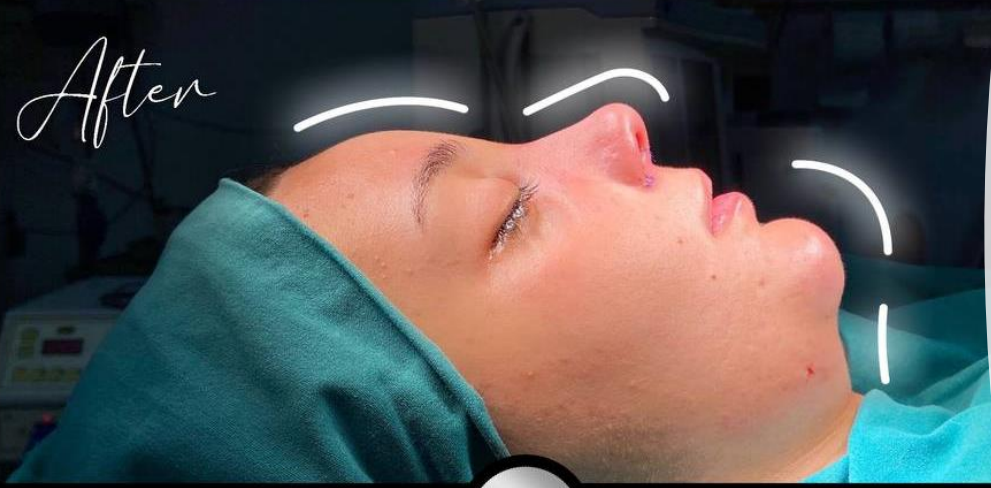

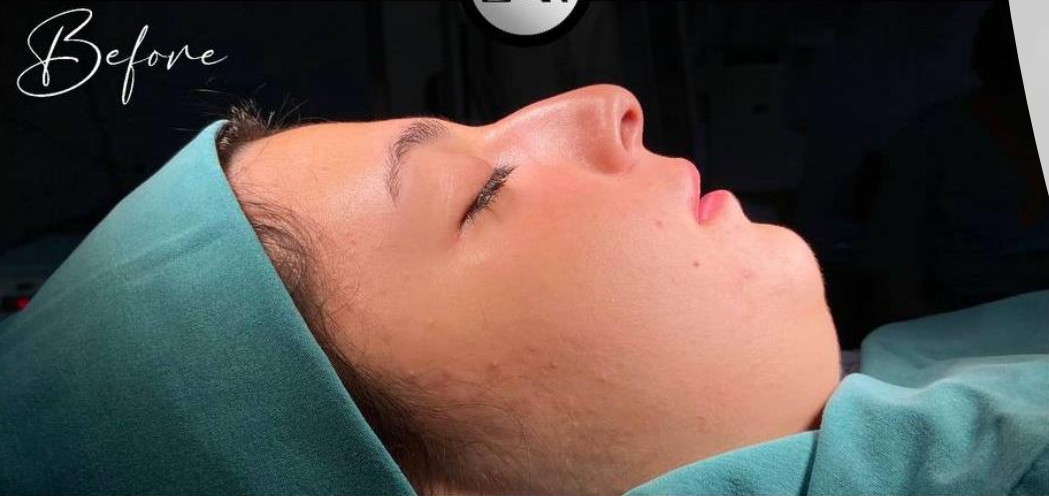

#saklıgüzelliğinikeşfet

Profiloplasti



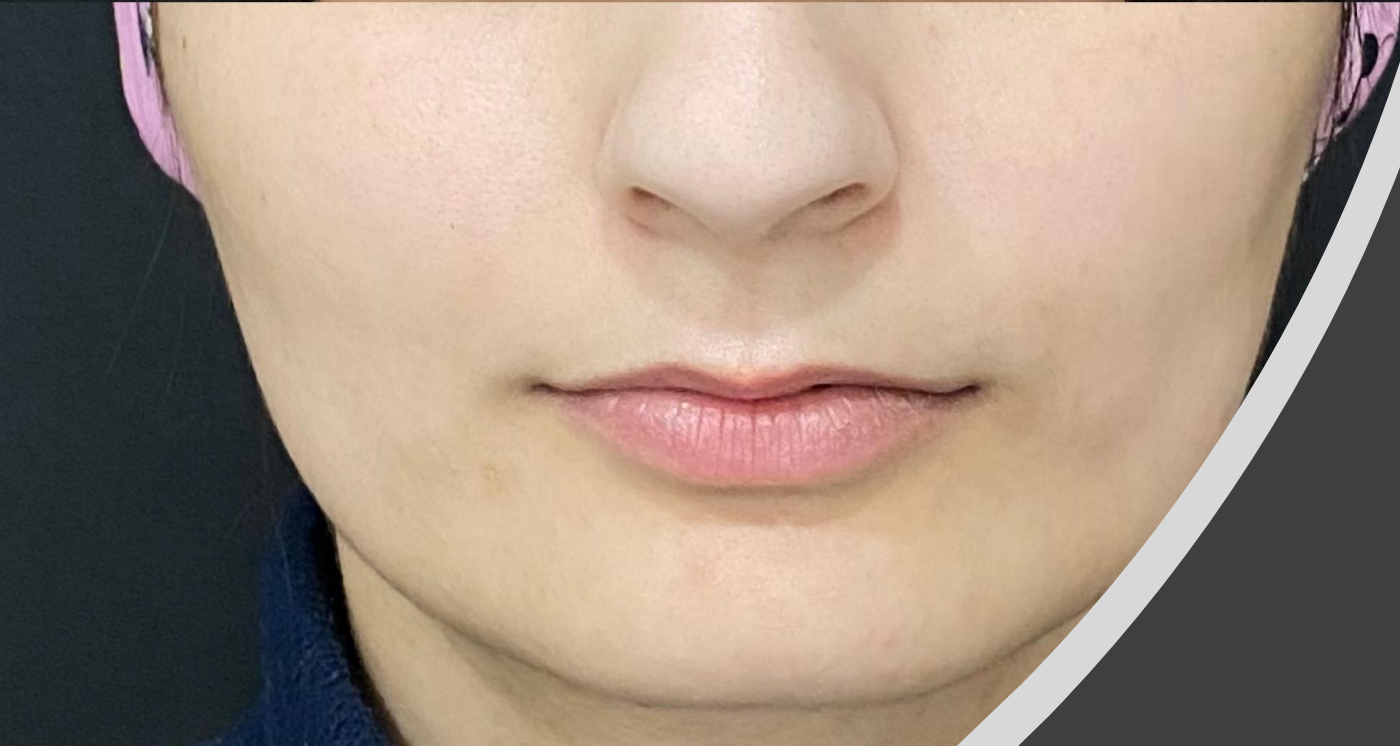

Liplift

Blefaroplasti

1.
AY



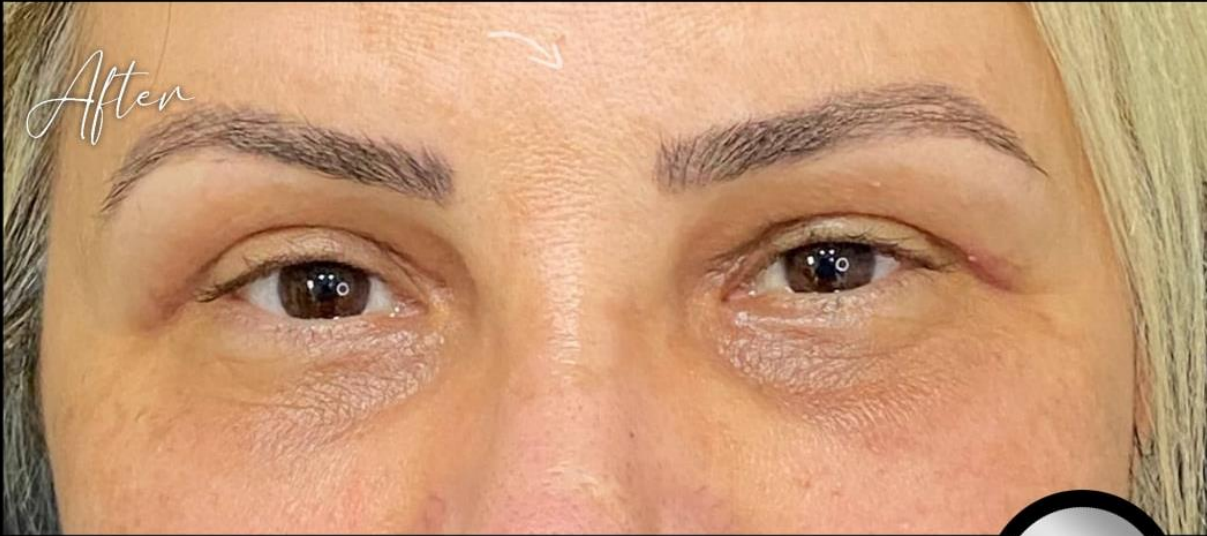

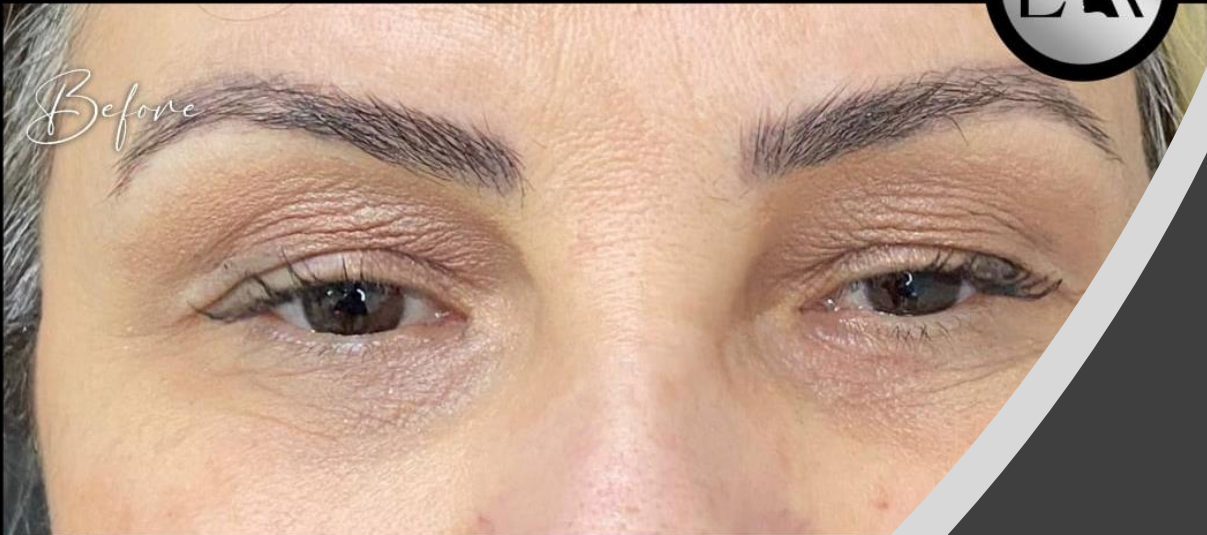

Blefaroplasti



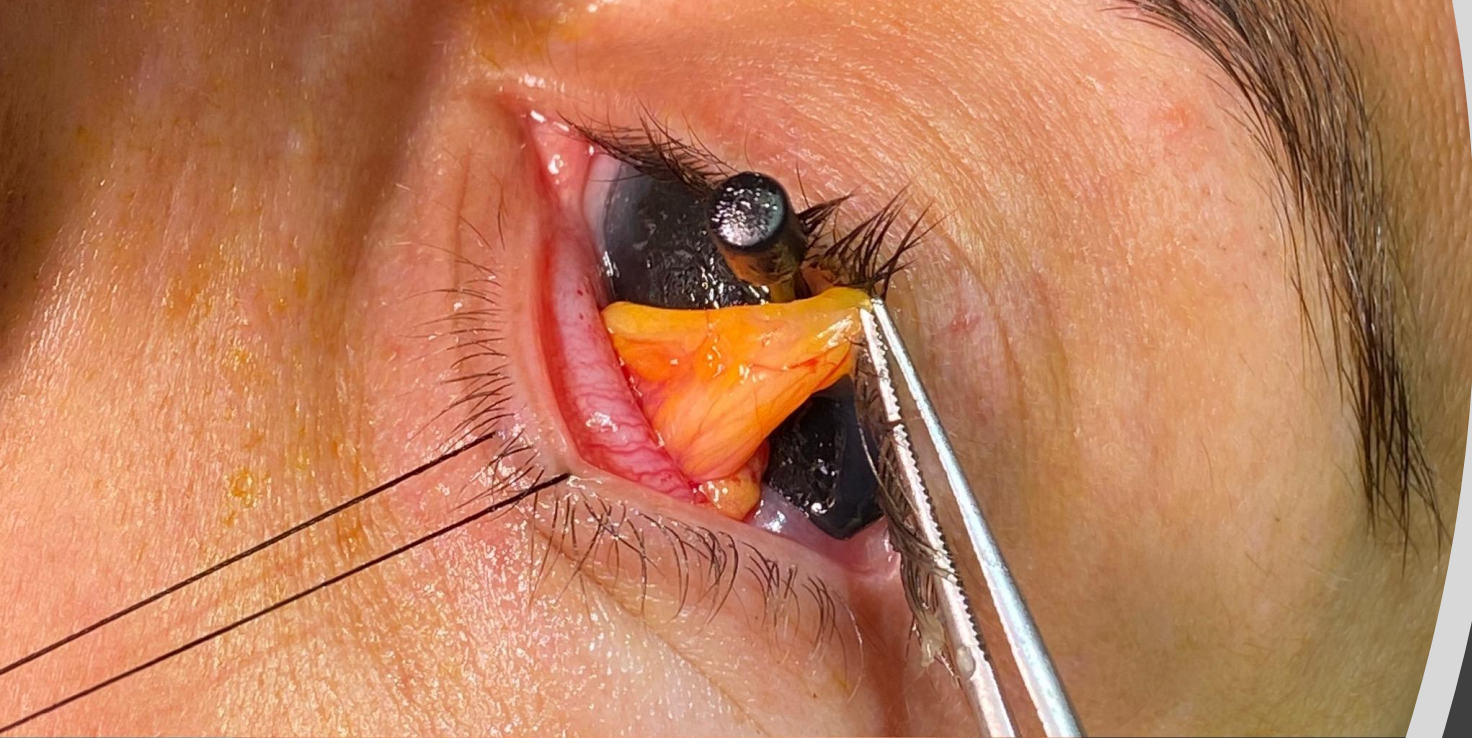

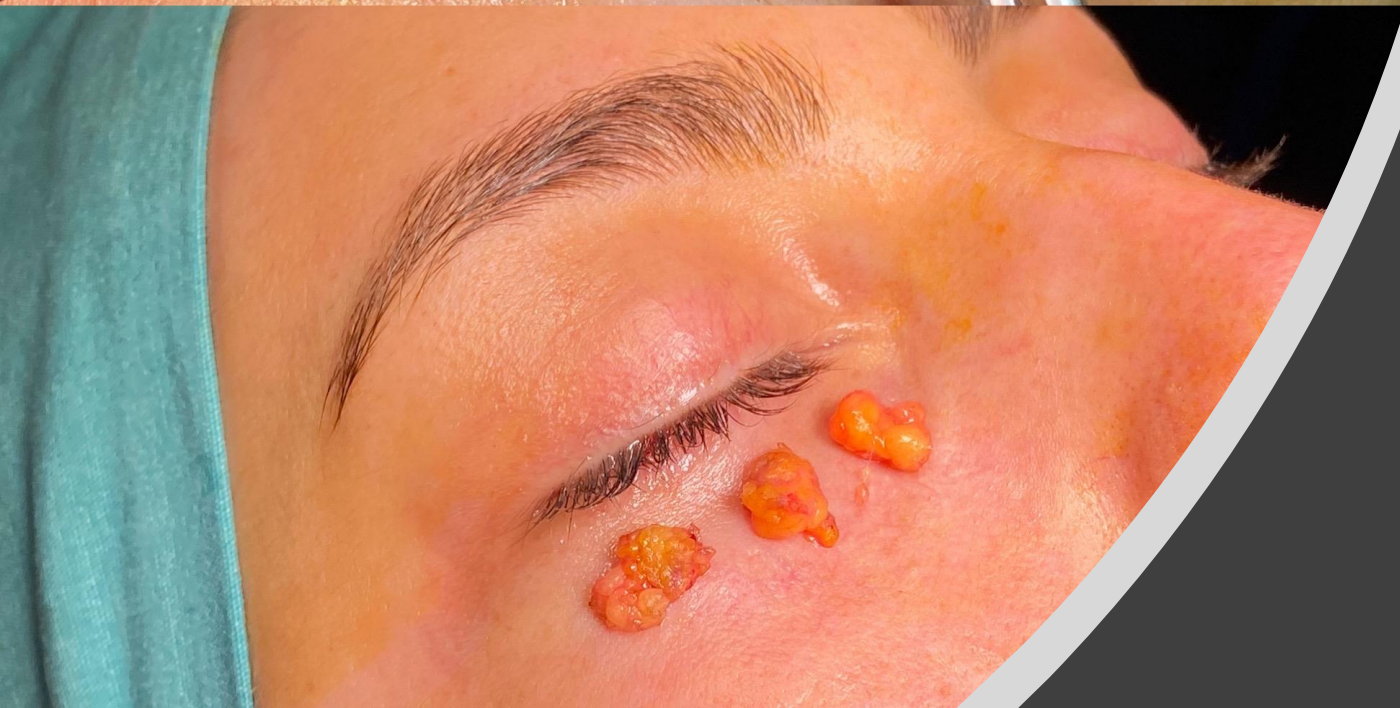

Transkonjunktival
Blefaroplasti



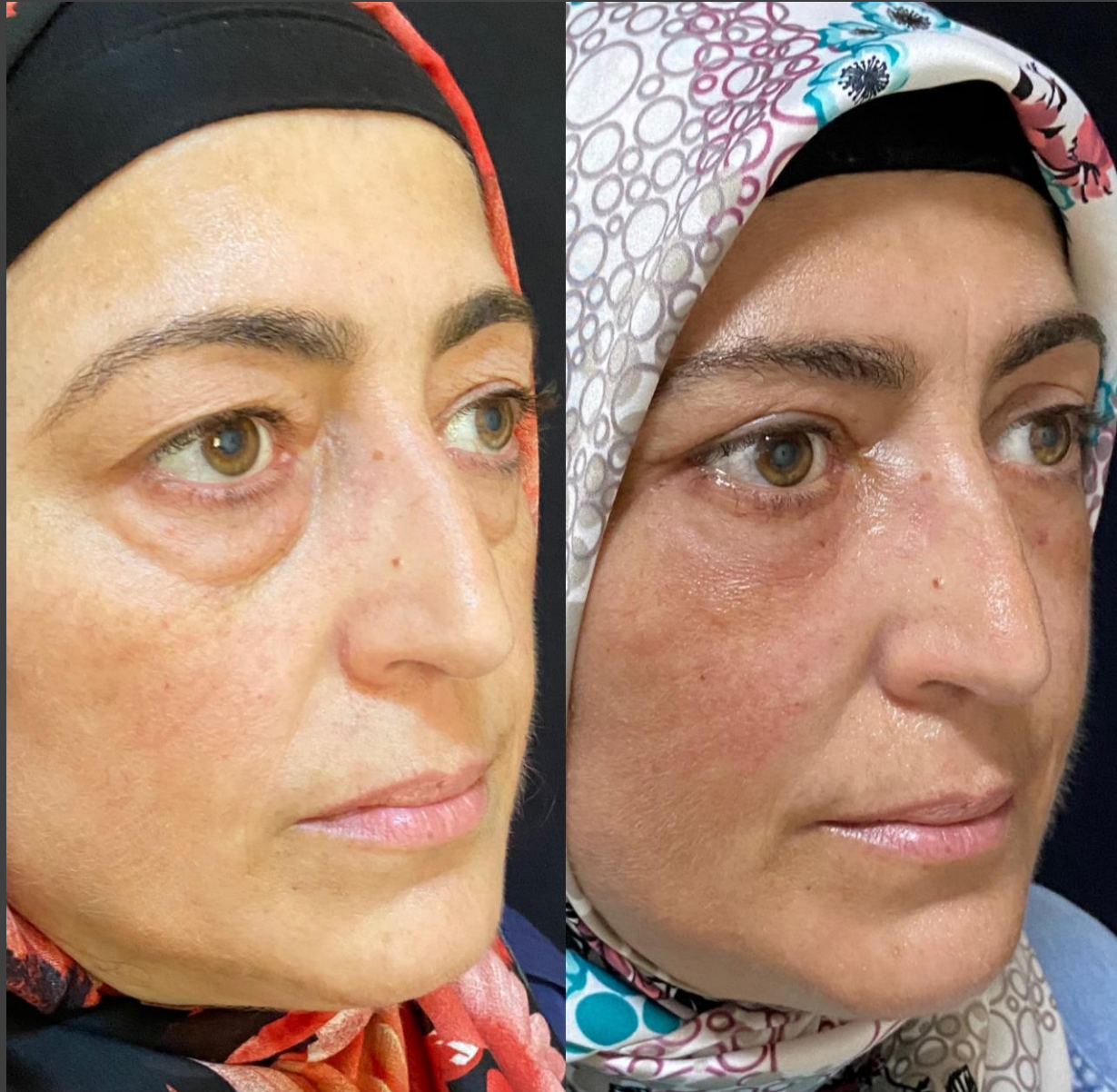

Alt
Blefaroplasti
(subsilier)

*Endoskopik Üst-Orta Yüz Germe
Şakak germe
Alın germe
Fox eyes-Badem göz
Midfacelift*









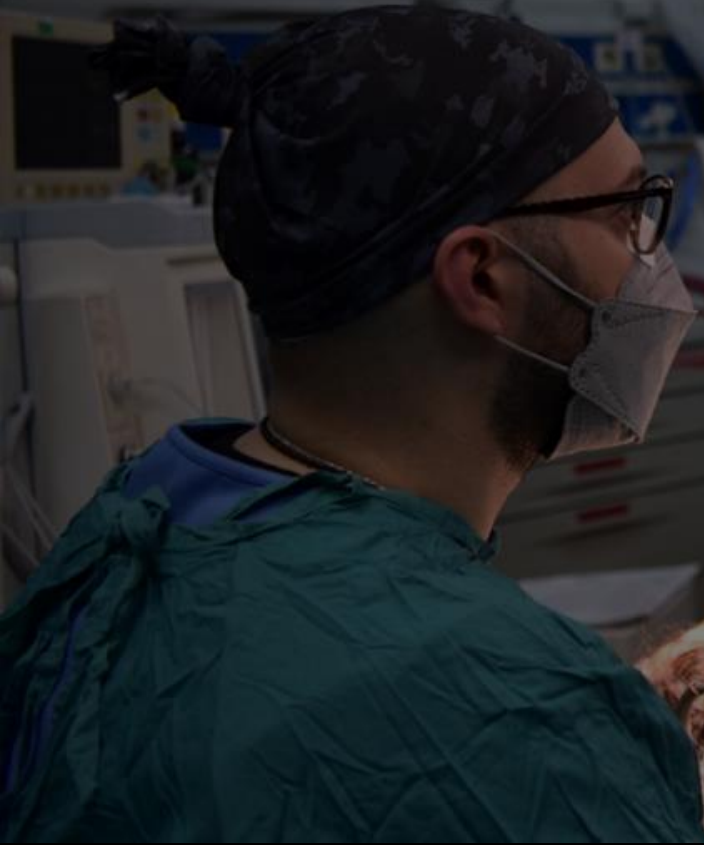

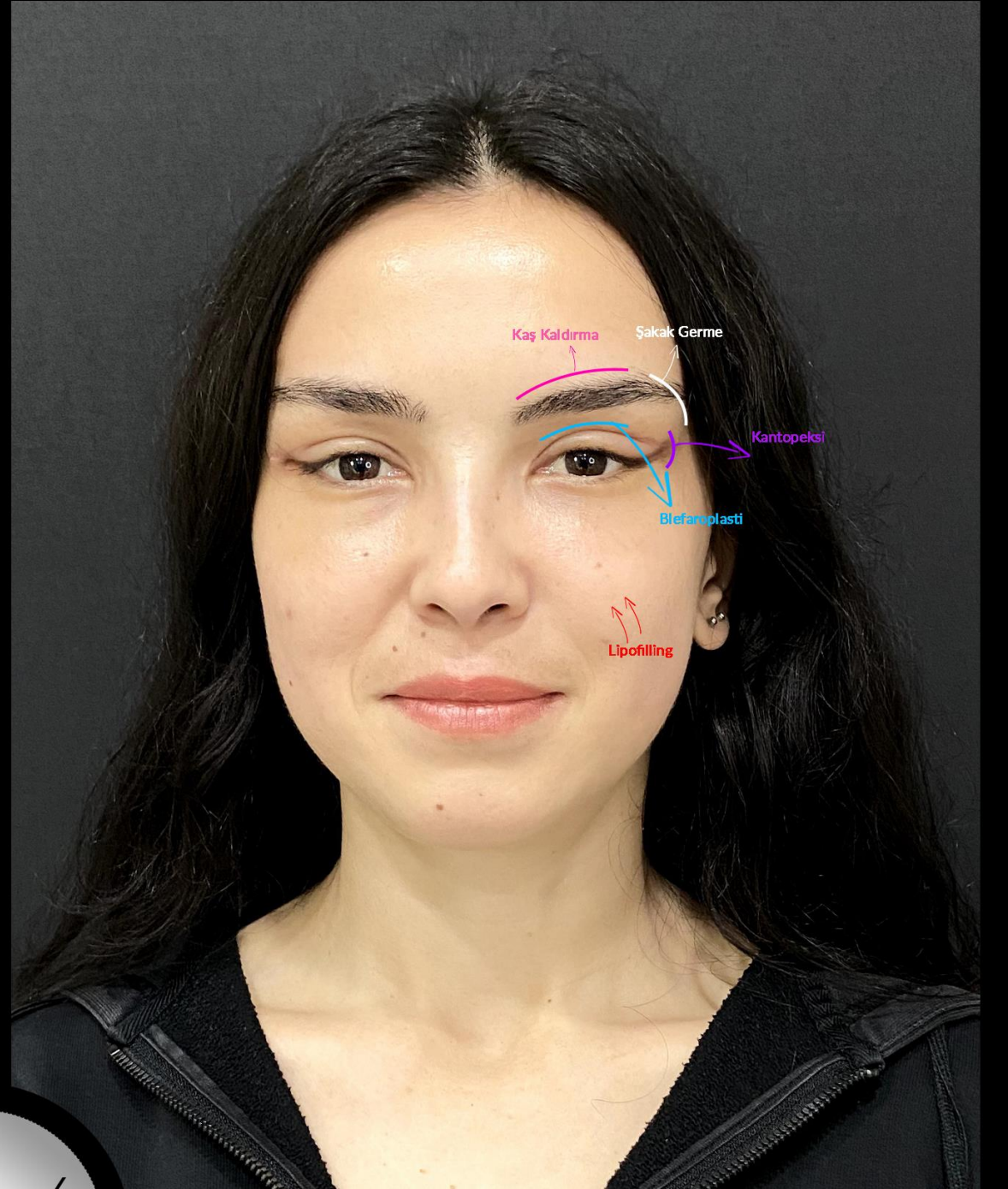

BEFORE

- Endoscopic brow lift,
- temporal lift
- blepharoplasty
- cantopexy
- rhinoplasty
- liplift
- bicheckotomy



AFTER 1. YIL

- Endoskopik kaş kaldırma+şakak germe
- kantopeksi (foxeye)
- üst blefaroplasti
- rinoplasti
- liplift
- bişektomi



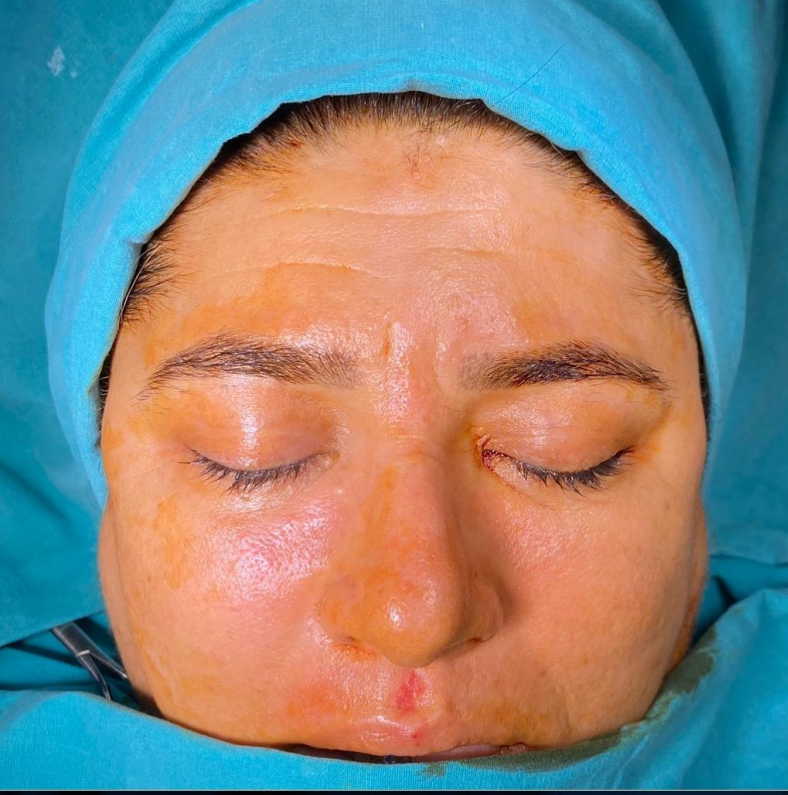

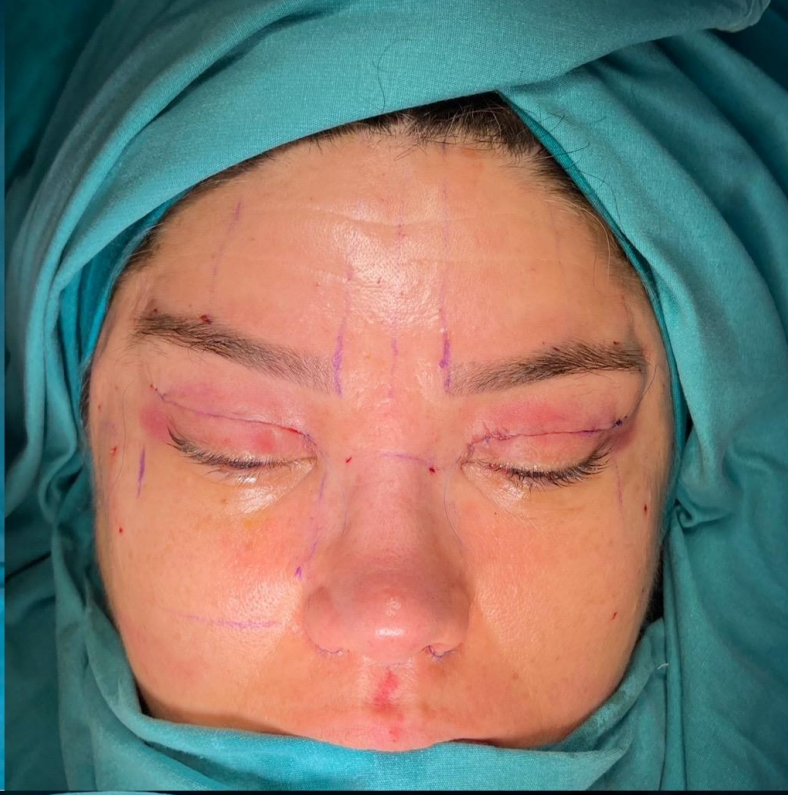

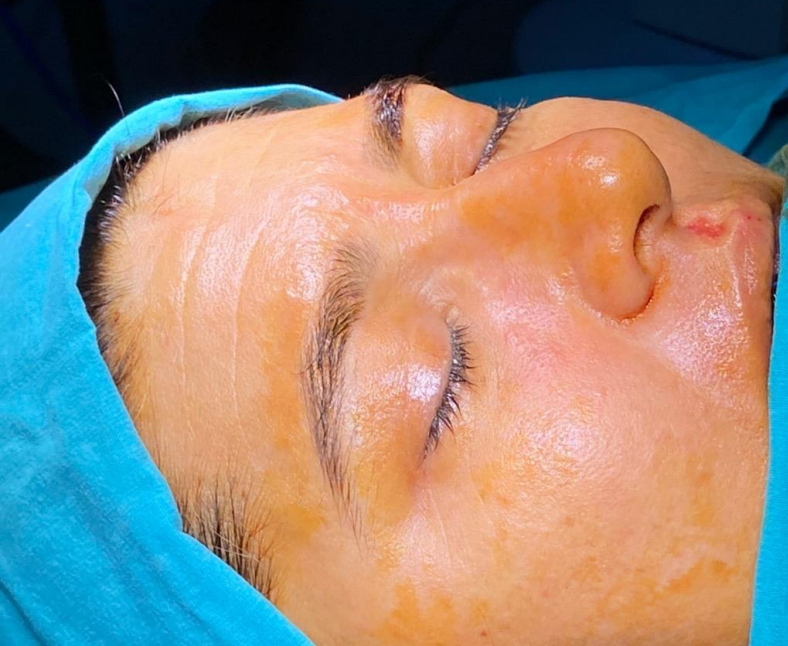

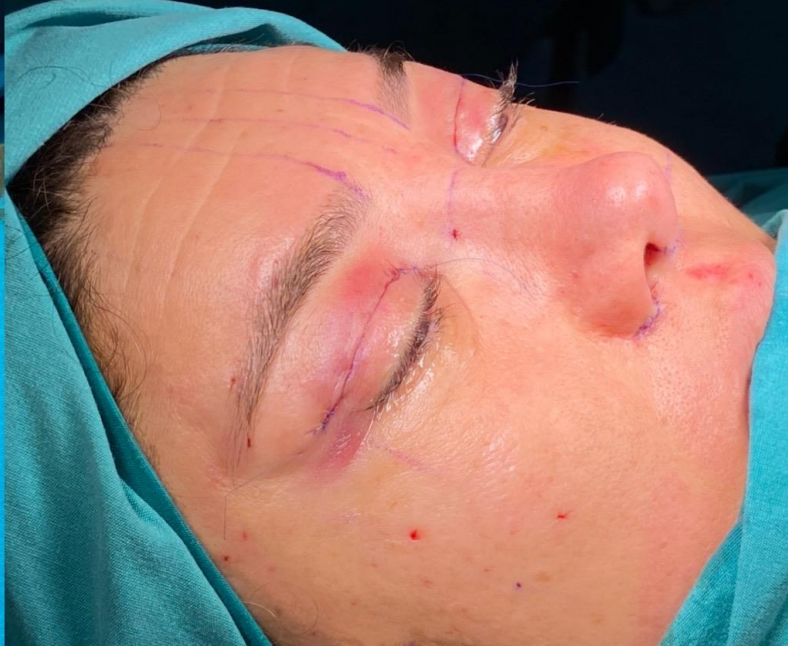

- Endoskopik total alın germe
- Corrugator eksizyonu
- kaş kaldırma
- şakak germe
- kantopeksi
- üst blefaroplasti
- rinoplasti





BEFORE

FOX EYES
(ENDOSKOPIK KAŞ
KALDIRMA
ŞAKAK GERME
BADEM GÖZ)



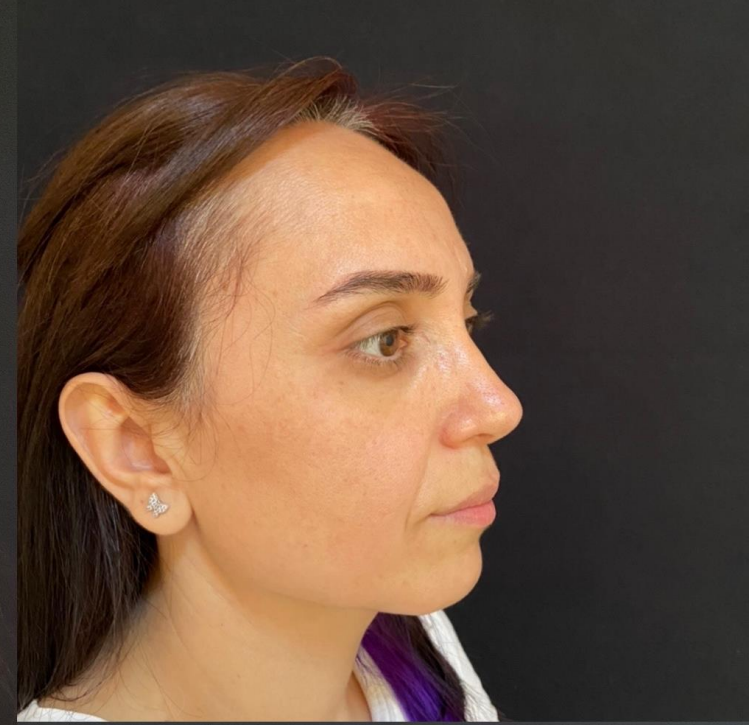

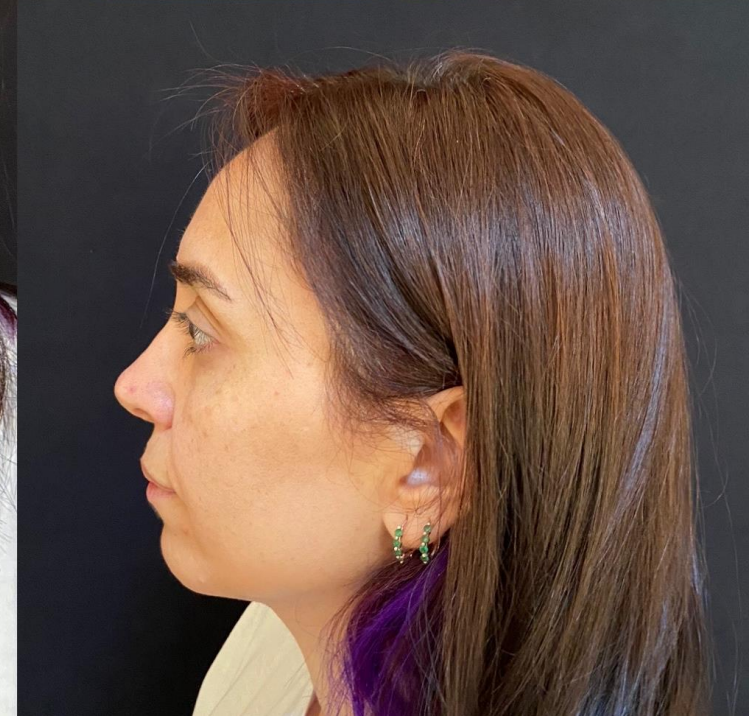

AFTER

FOX EYES
(ENDOSKOPİK KAŞ
KALDIRMA
ŞAKAK GERME
BADEM GÖZ)



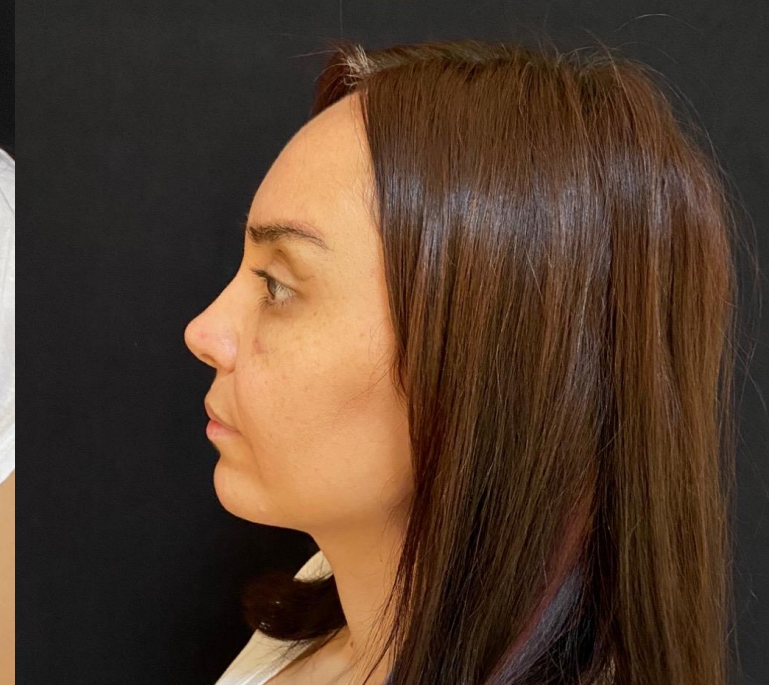

Fox Eyes



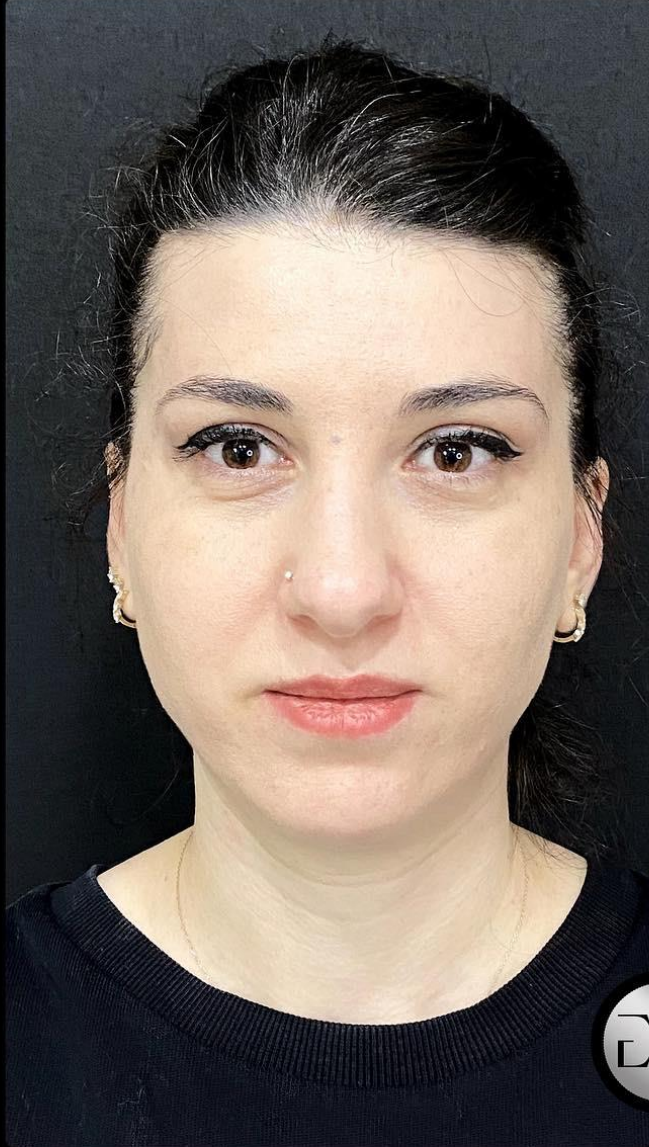

Before



After

FOX EYES
(ENDOSKOPIK KAŞ
KALDIRMA
ŞAKAK GERME
BADEM GÖZ)
+
ENDOSKOPIK ORTA
YÜZ KALDIRMA

Fox Eyes



Before



After



FOX EYES
(ENDOSKOPIK KAŞ
KALDIRMA
ŞAKAK GERME
BADEM GÖZ)
+
ENDOSKOPIK ORTA
YÜZ KALDIRMA



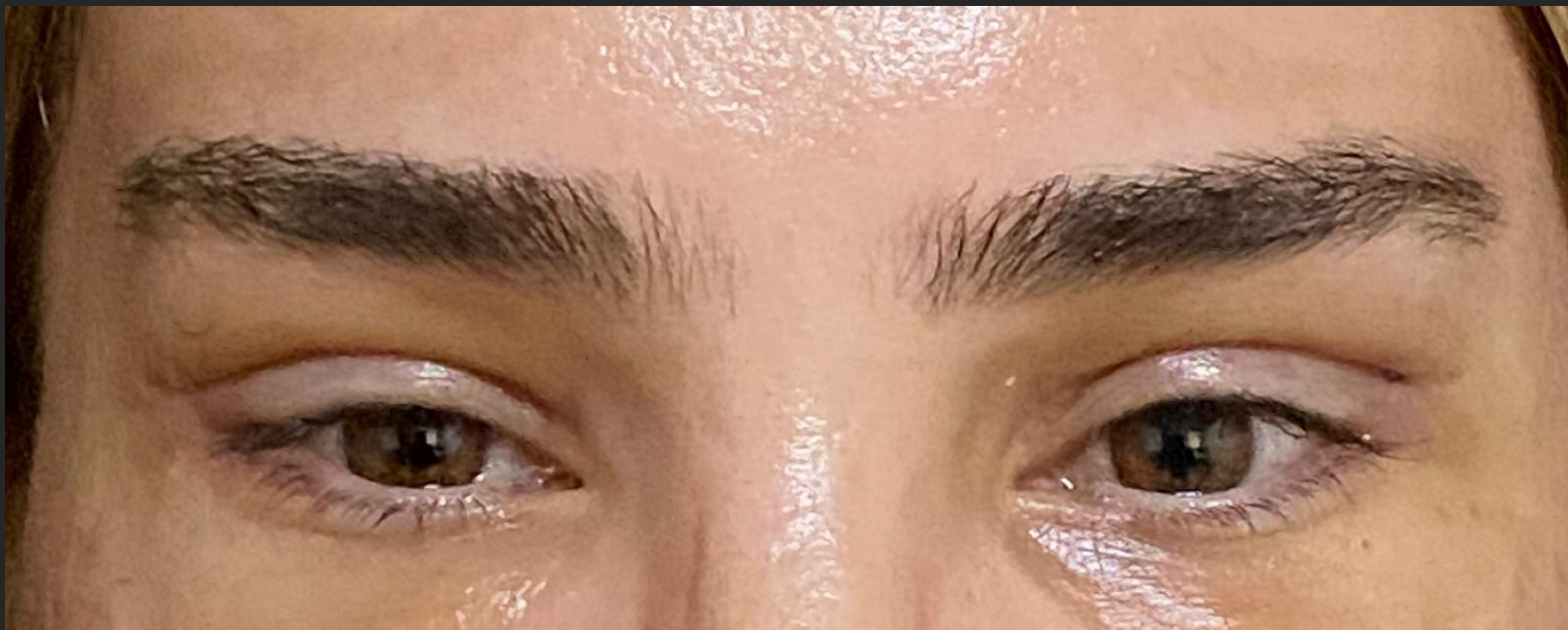

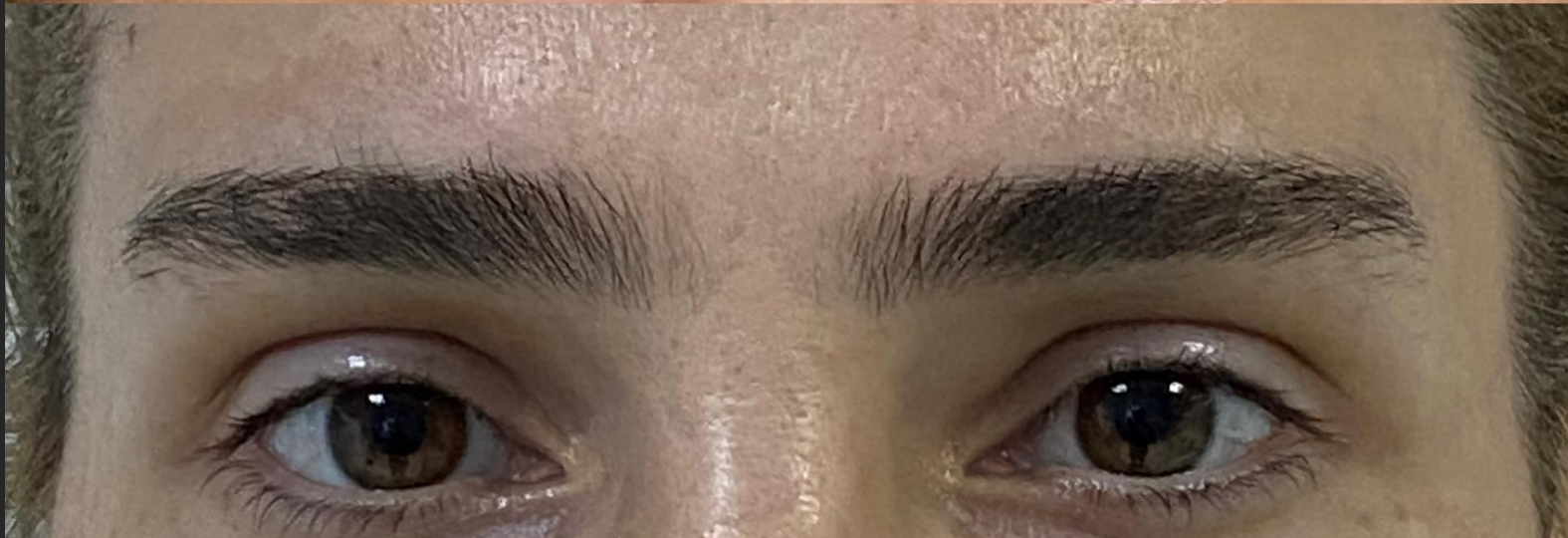

Yüz Germe

MACS Lift • Gıdı Estetiđi • Göz Çevresi Gençleştirme • Yağ Dolgusu

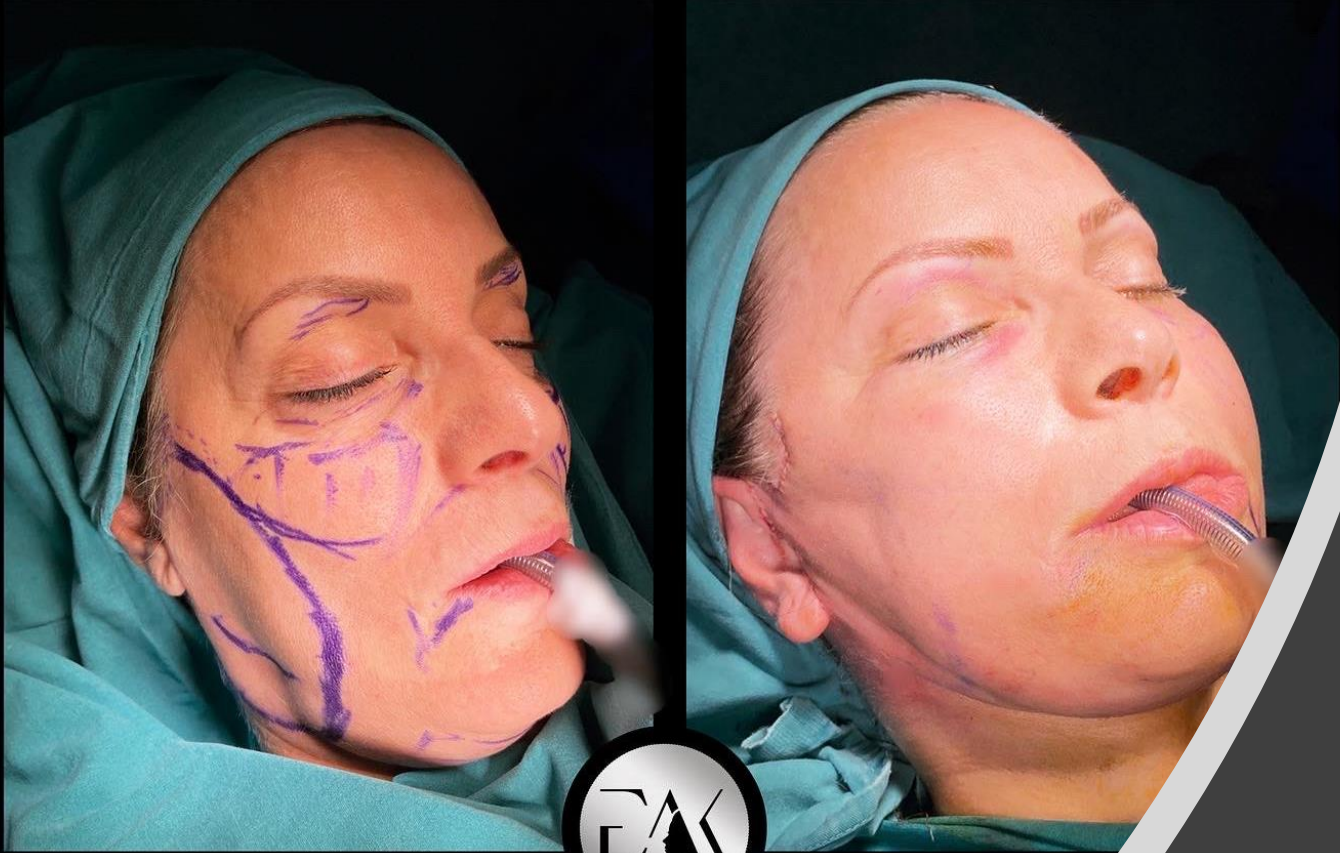

Yüz Germe FACELIFT

Before

#sokligüzelliđinikeşfet

After





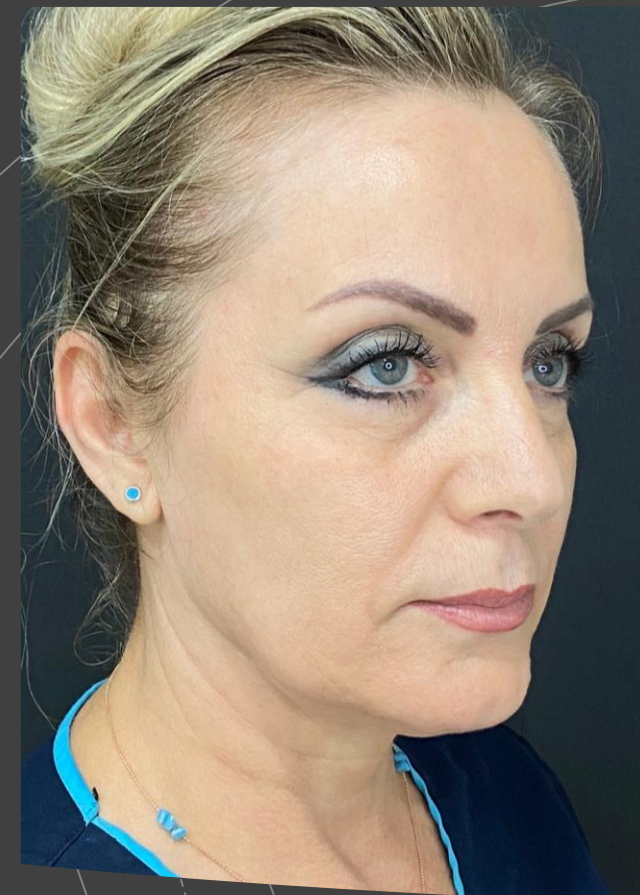

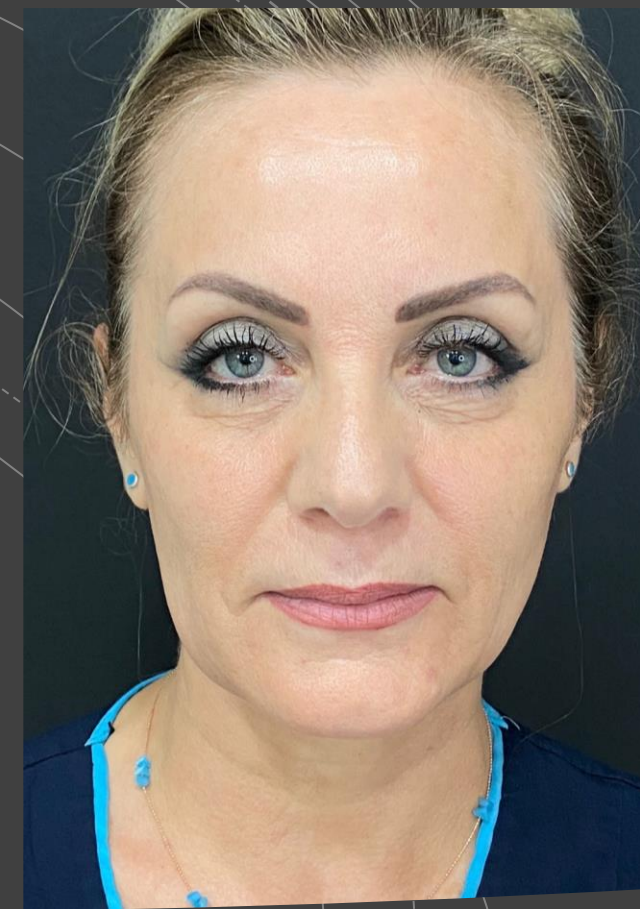

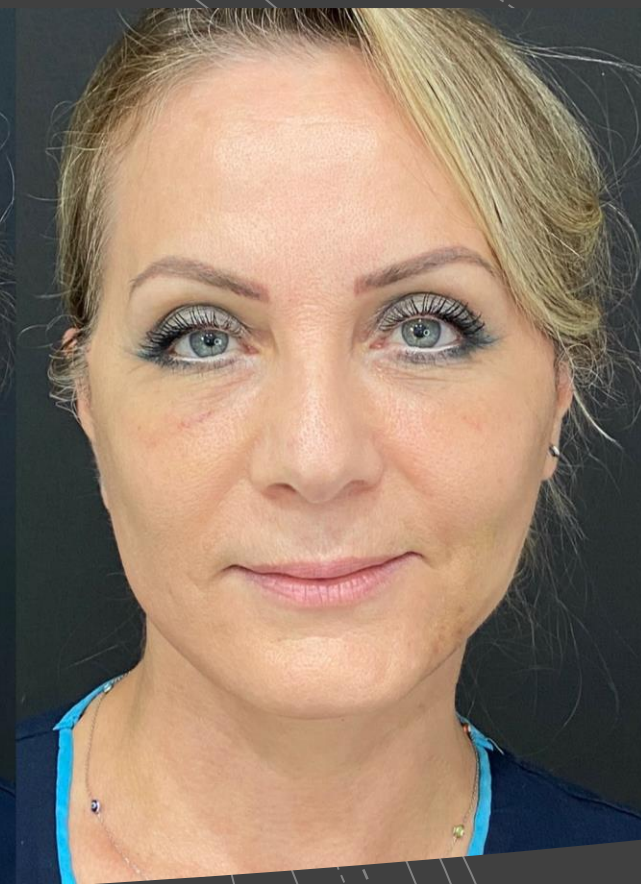

Bişektomi



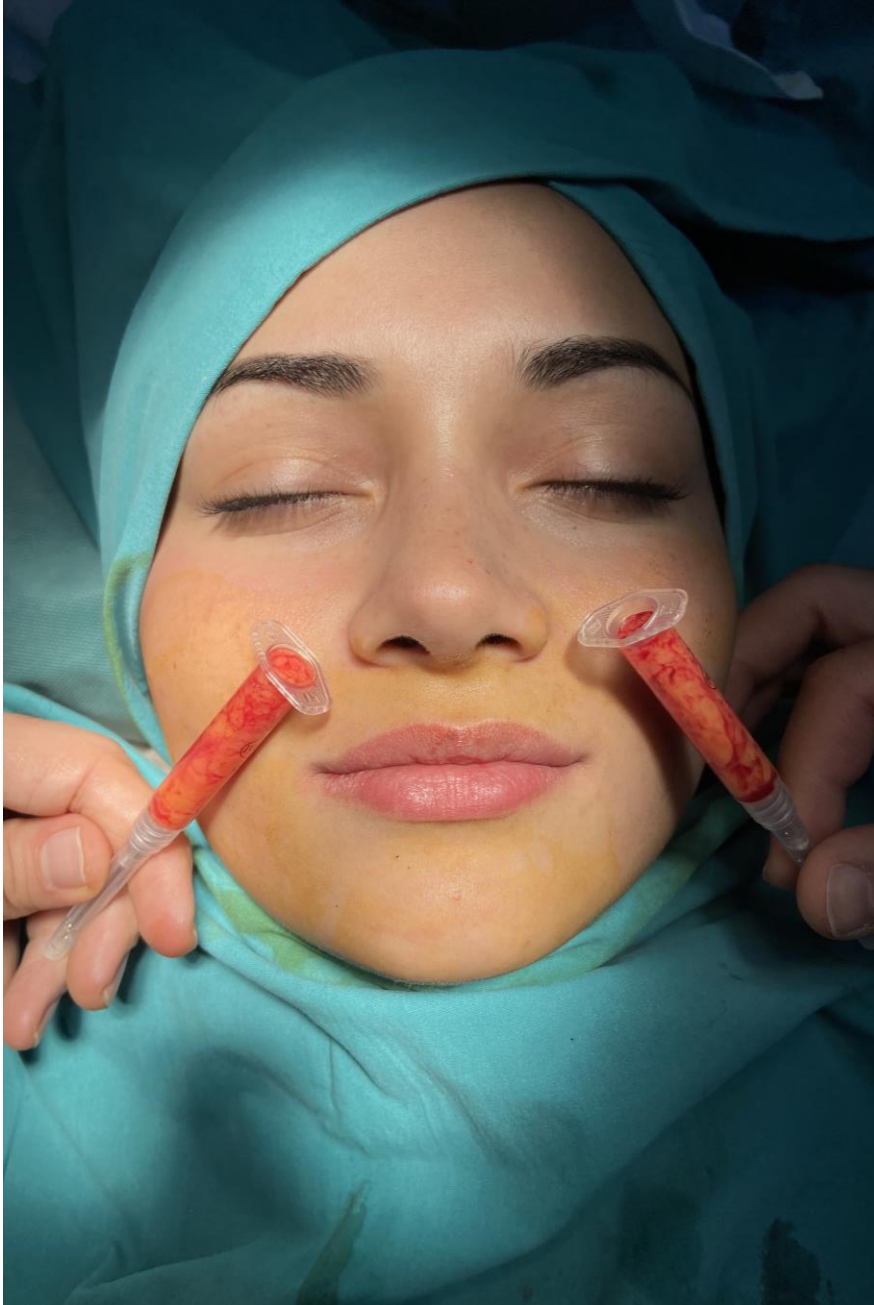

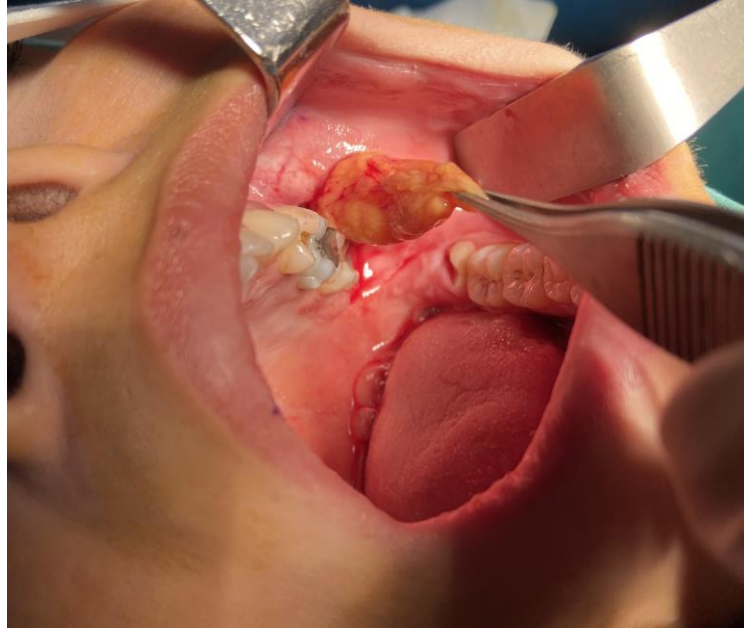

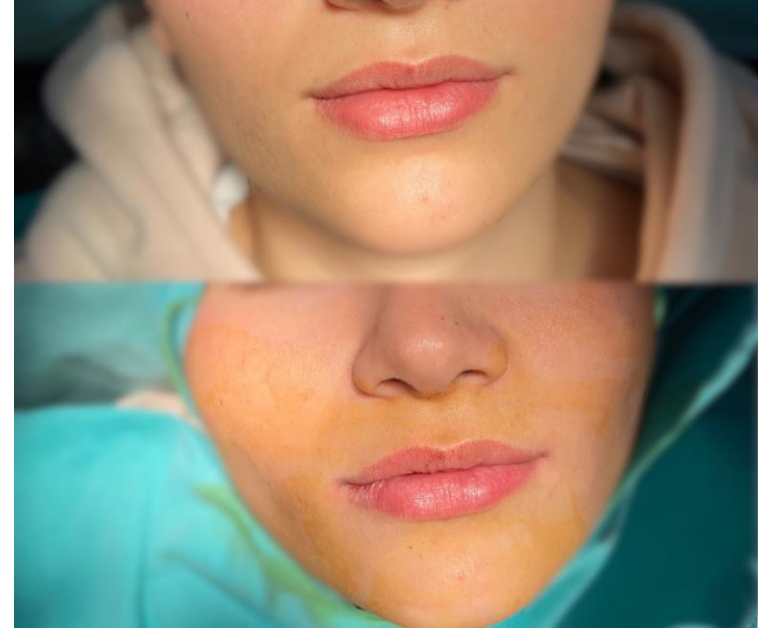

Bişektomi

Gıdı estetiđi + Bişektomi



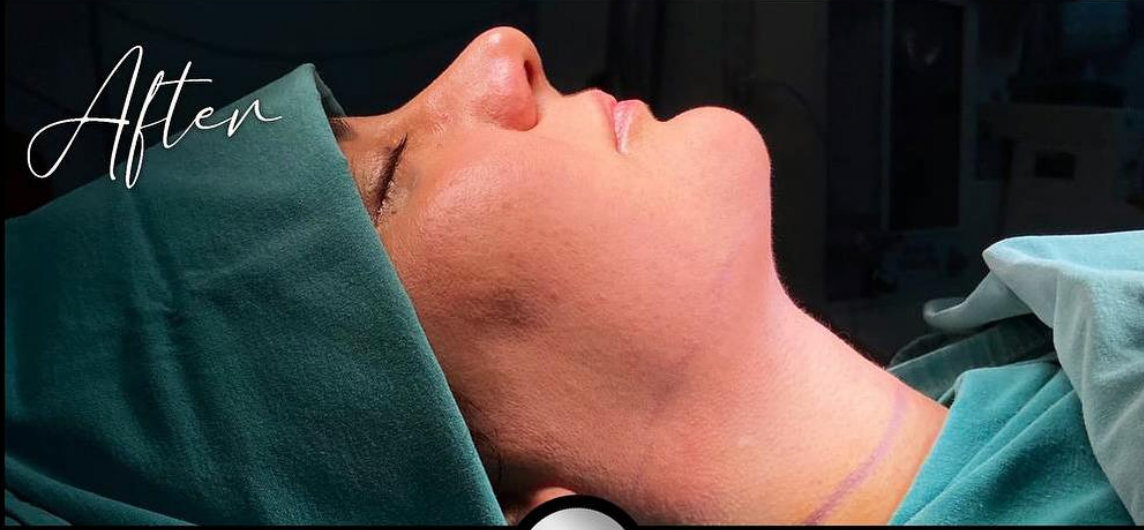

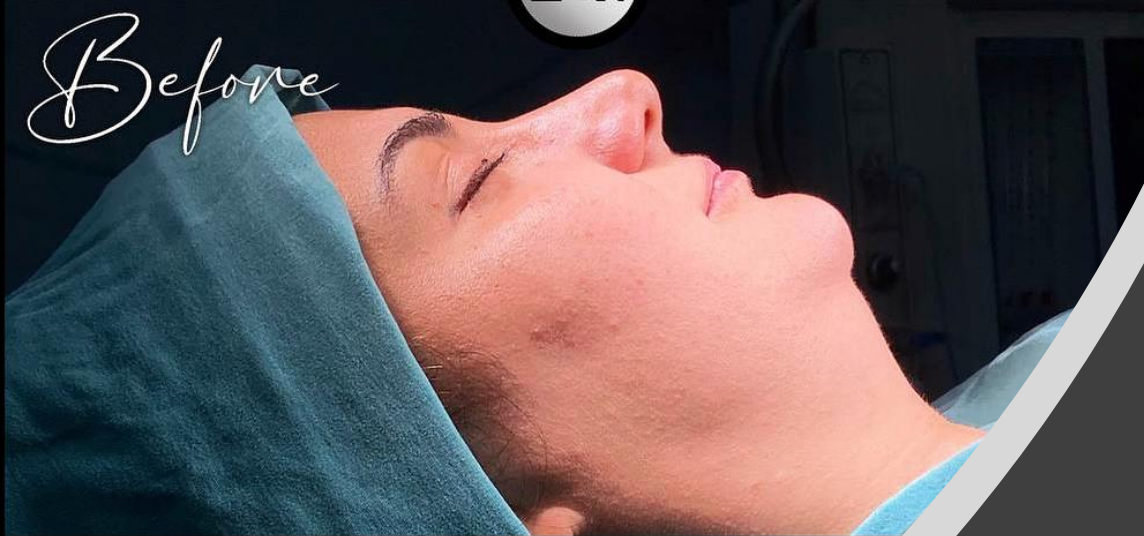

Gıdı Estetiđi

#saklıgüzelliđinikeşfet

Gıdı Estetiđi

Biřektomi + Çene dolgusu



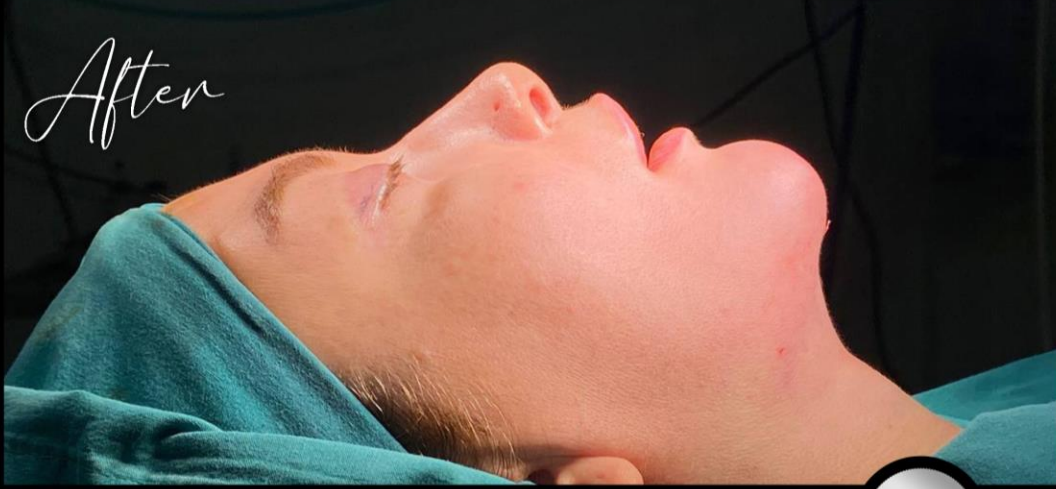

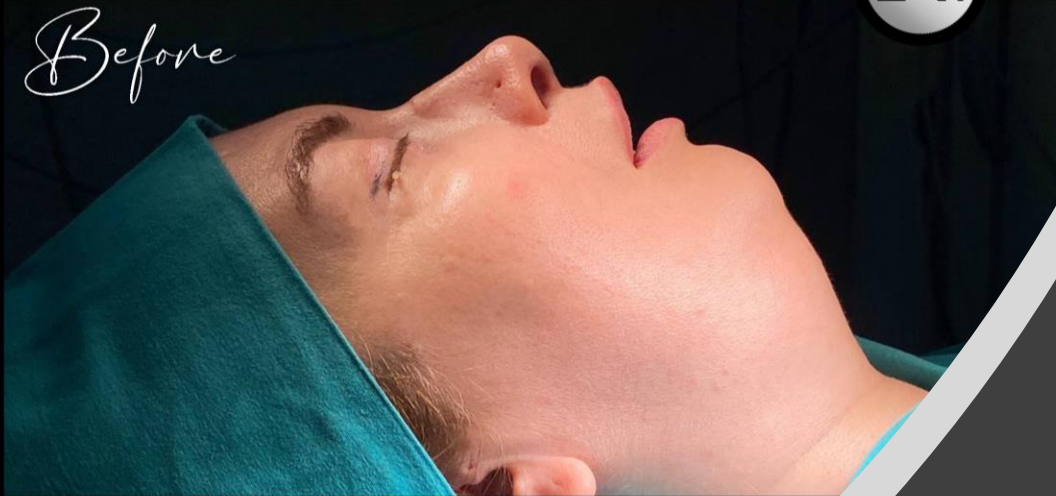

Gıdı Estetiđi

Rinoplasty

+ Gıdı Estetiđi + Bişektomi



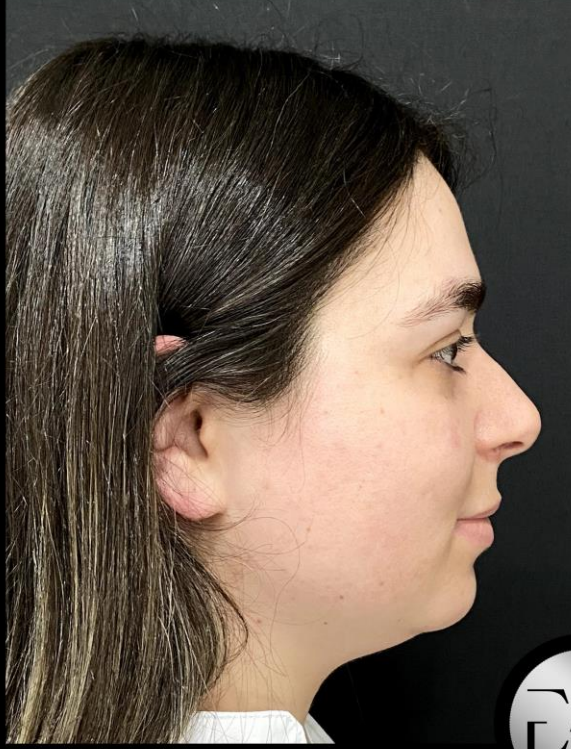

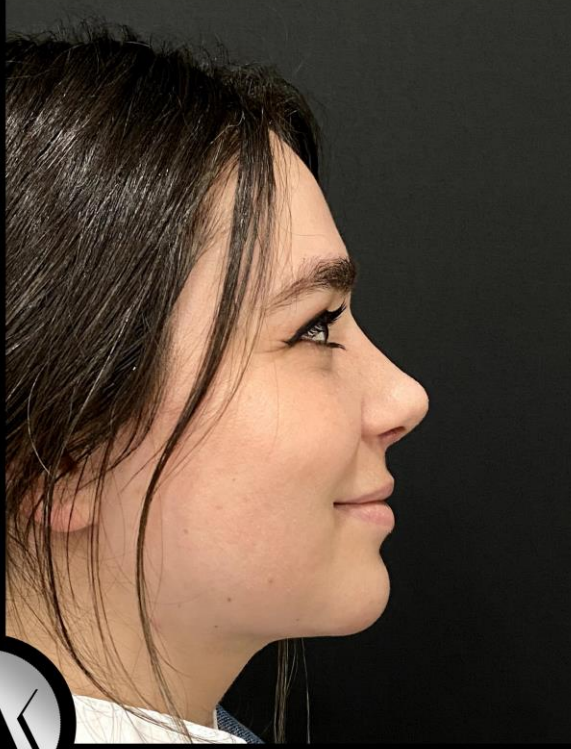

Before

#saklıgüzelliđinikeşfet

After

Rinoplasty

+ Gıdı Estetiđi + Bişektomi



Before

#saklıgüzelliđinikeşfet

After



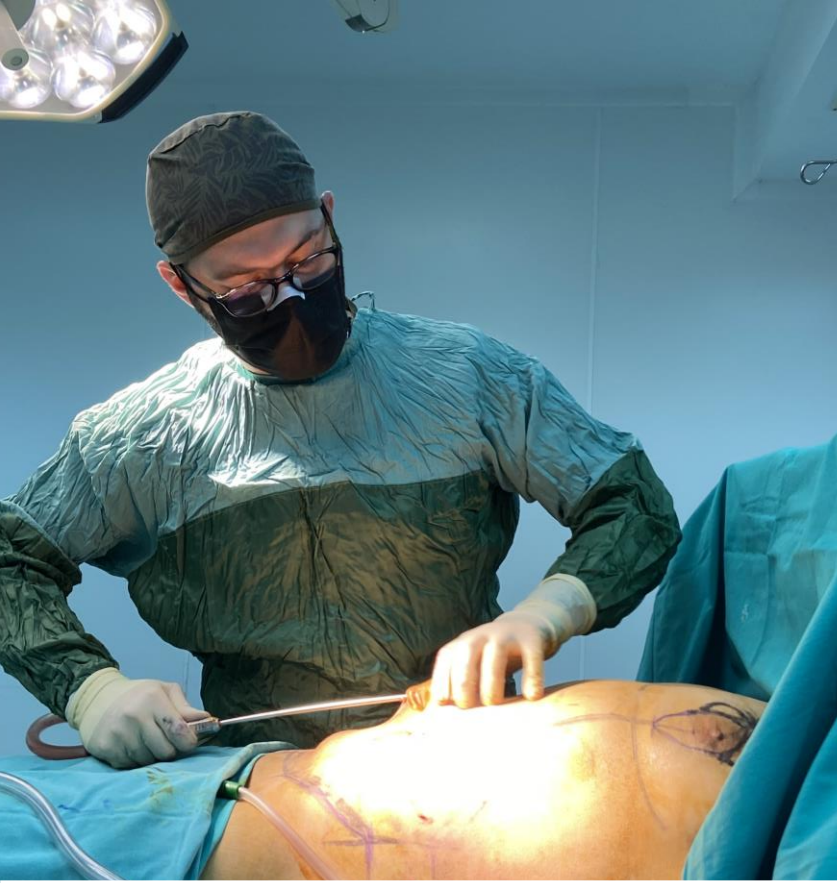

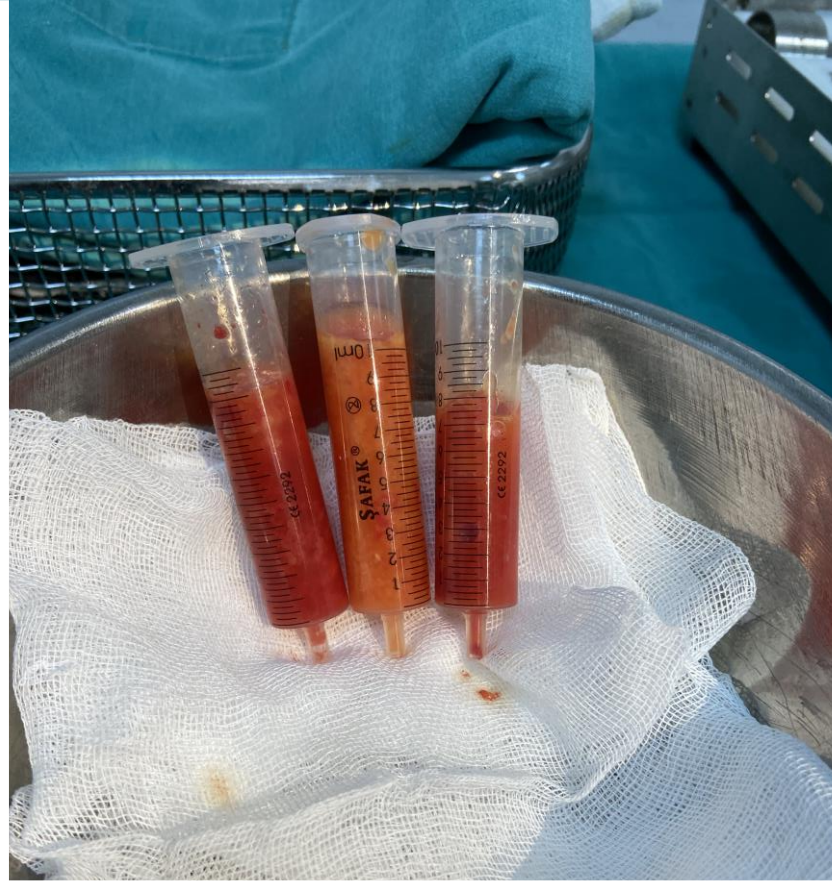

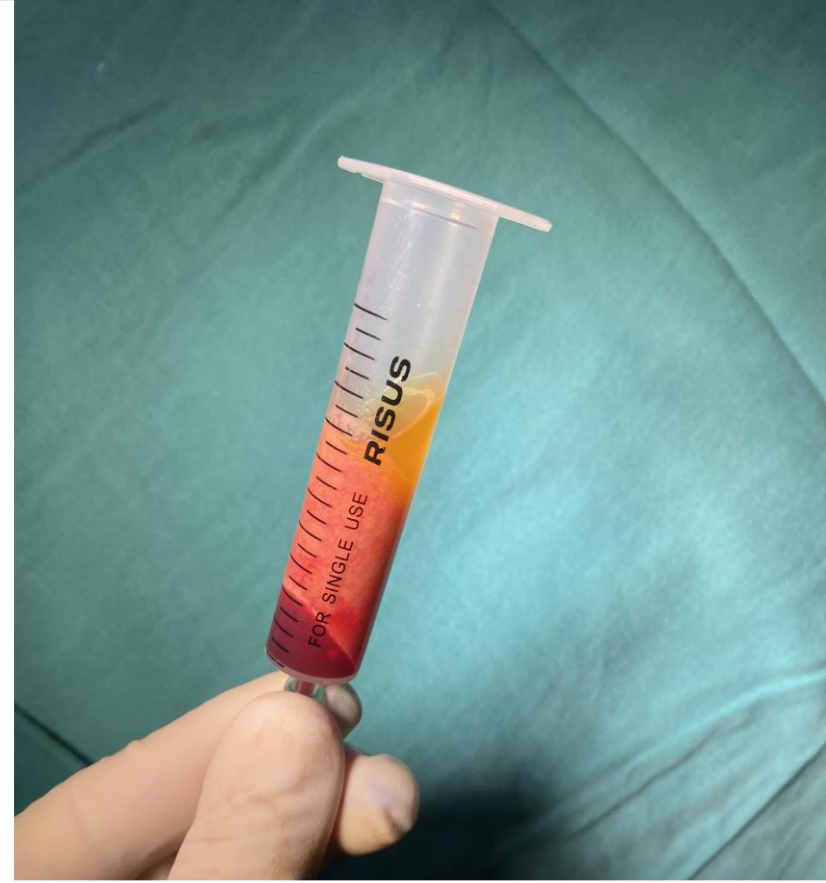

Yağ Dolgusu

Kulak Estetiđi





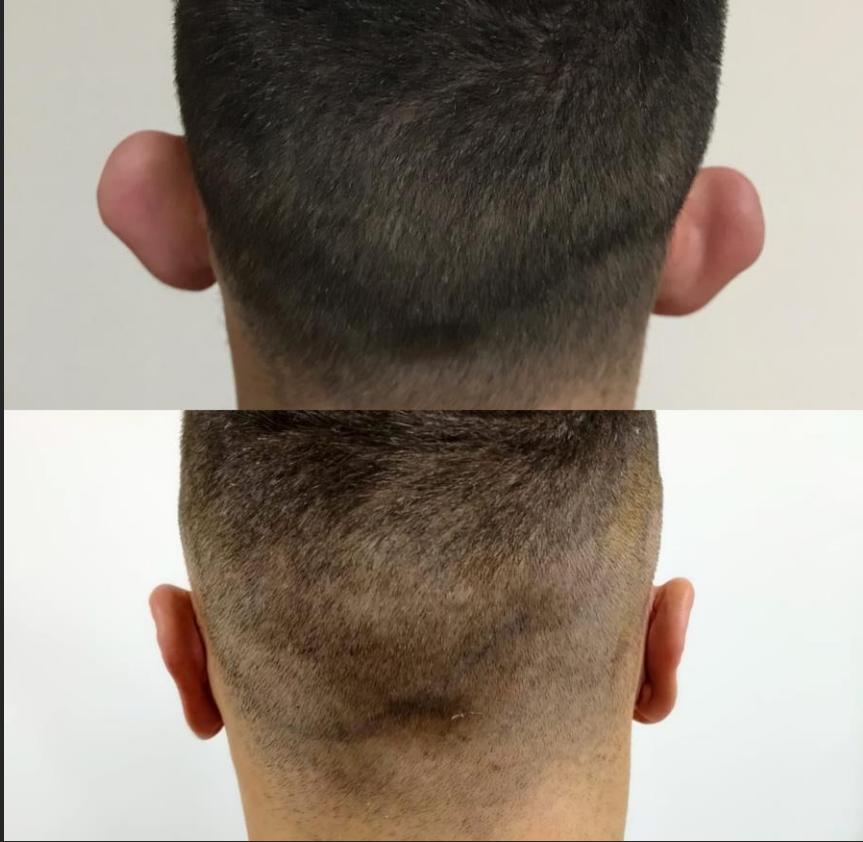

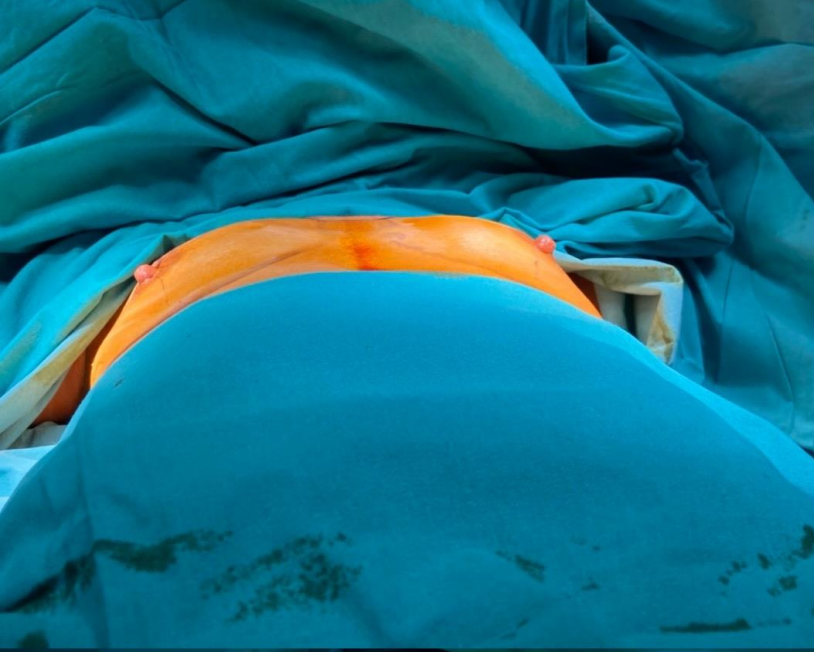

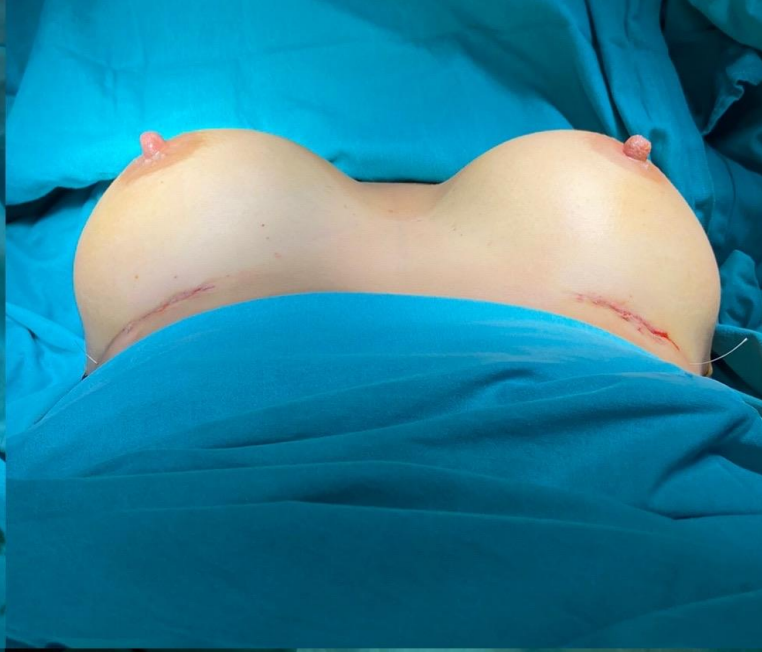

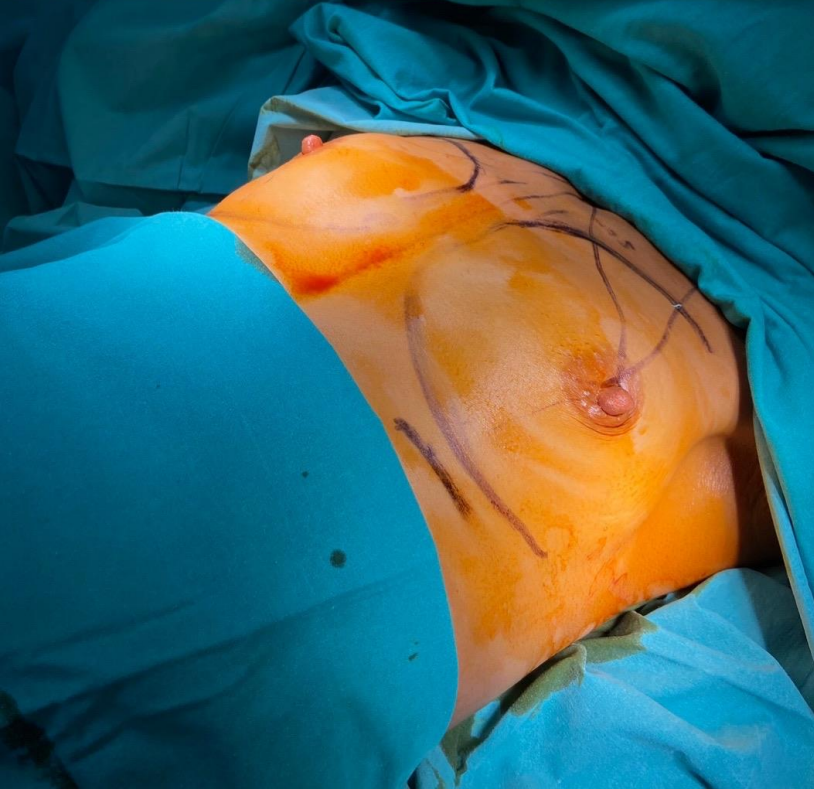

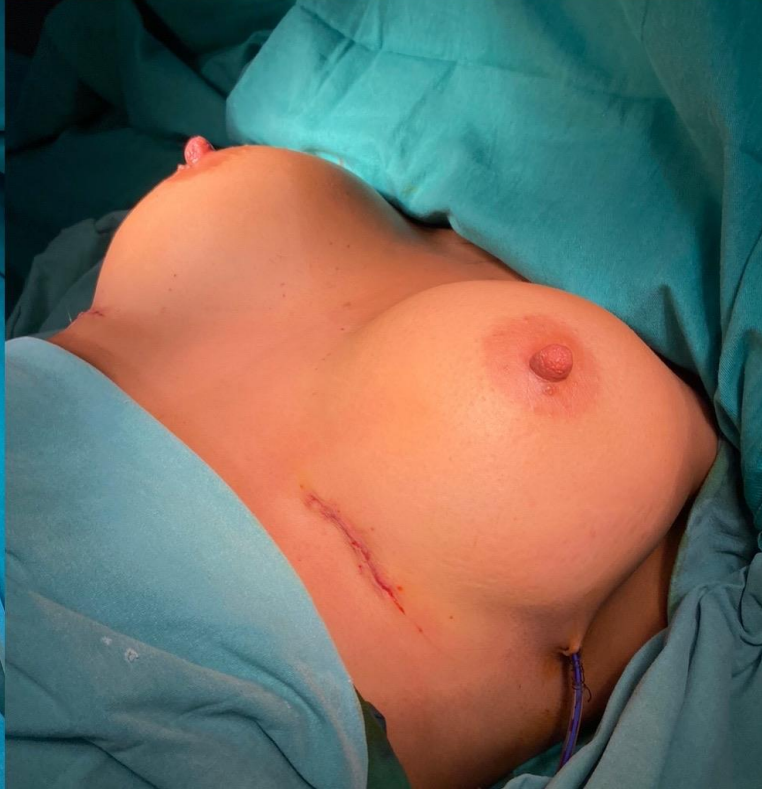

Meme Büyütme
-
Meme
Augmentasyonu



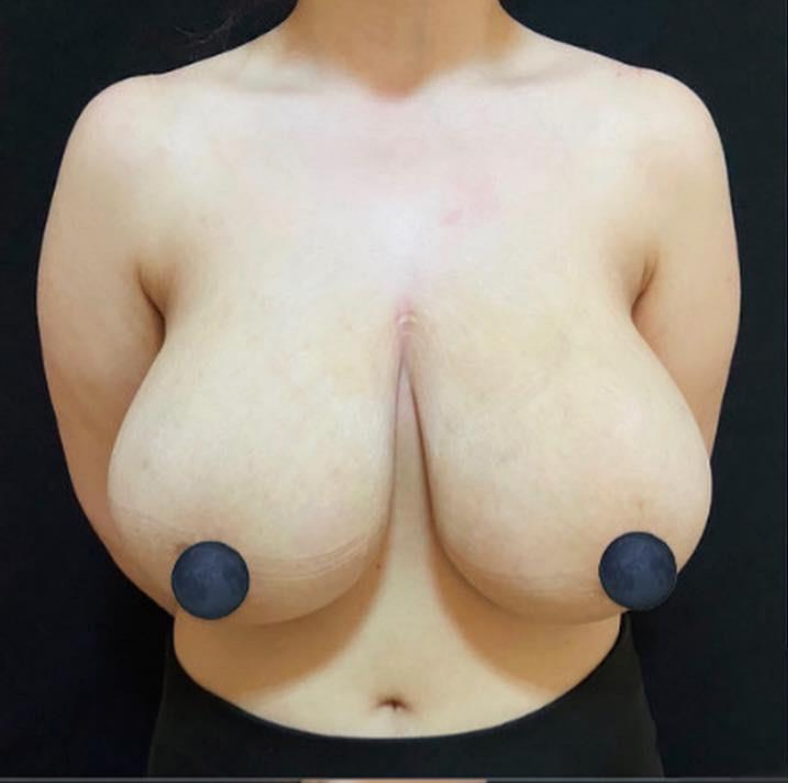

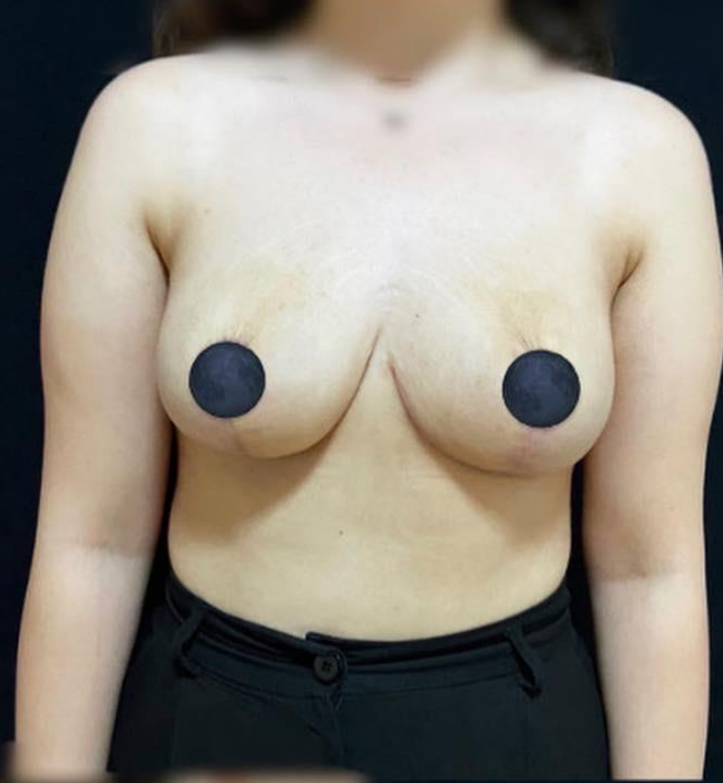

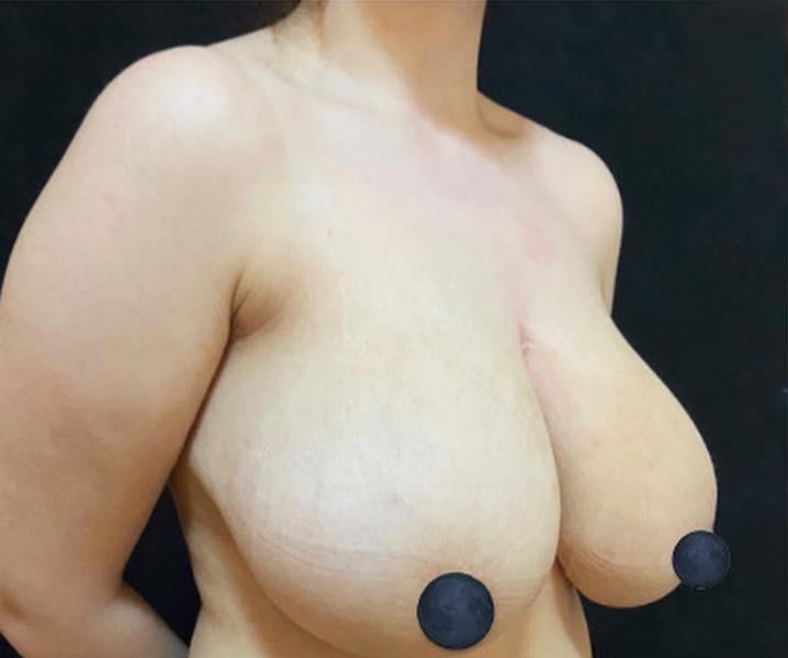

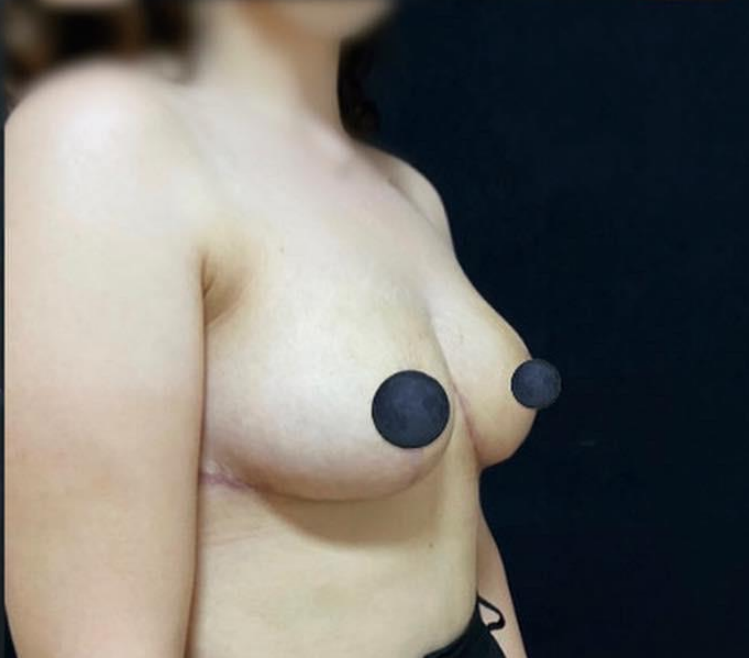

Meme
dikleřtirme/
Küçültme

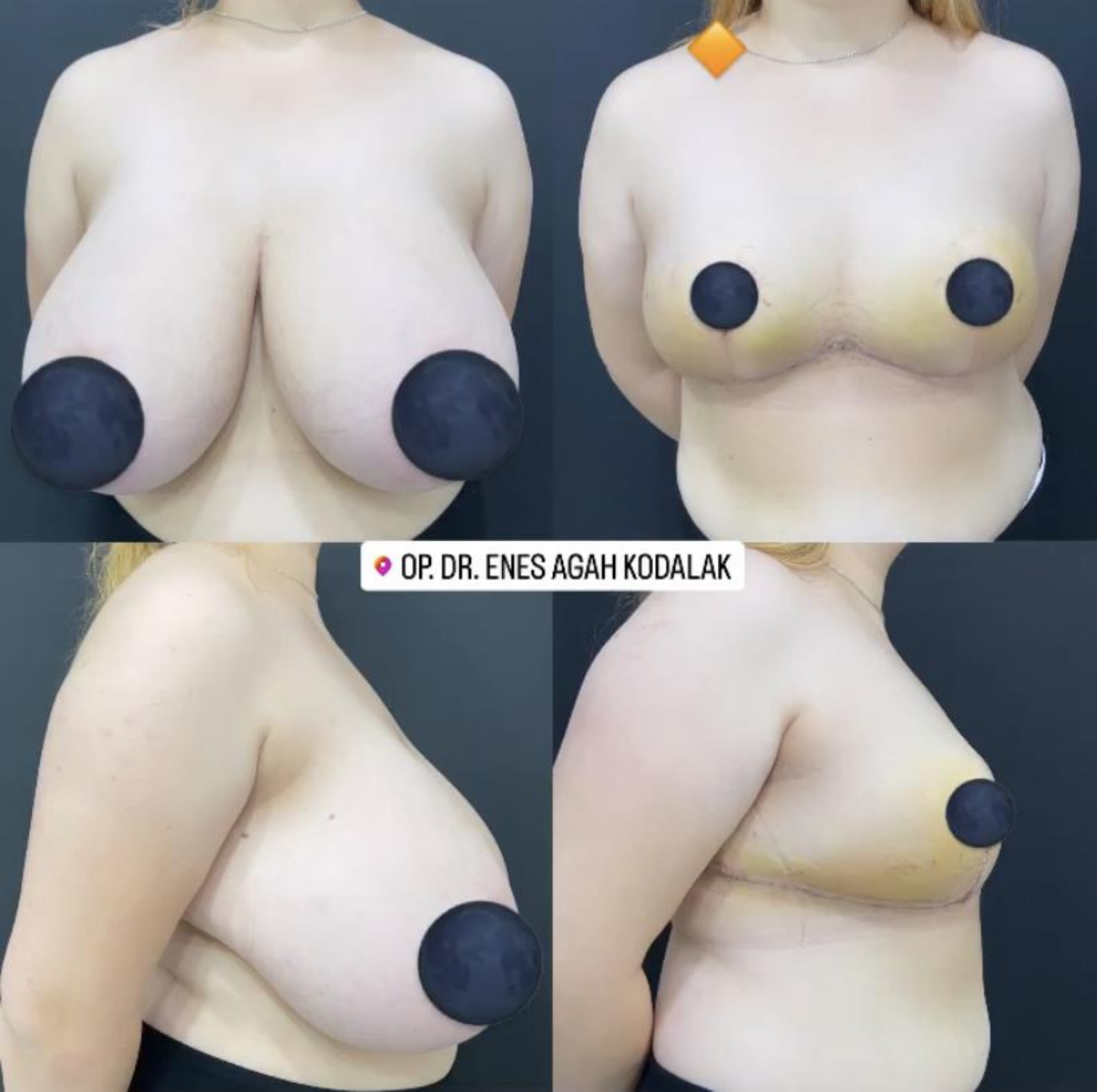

- Meme
dikleřtirme/
Küçültme



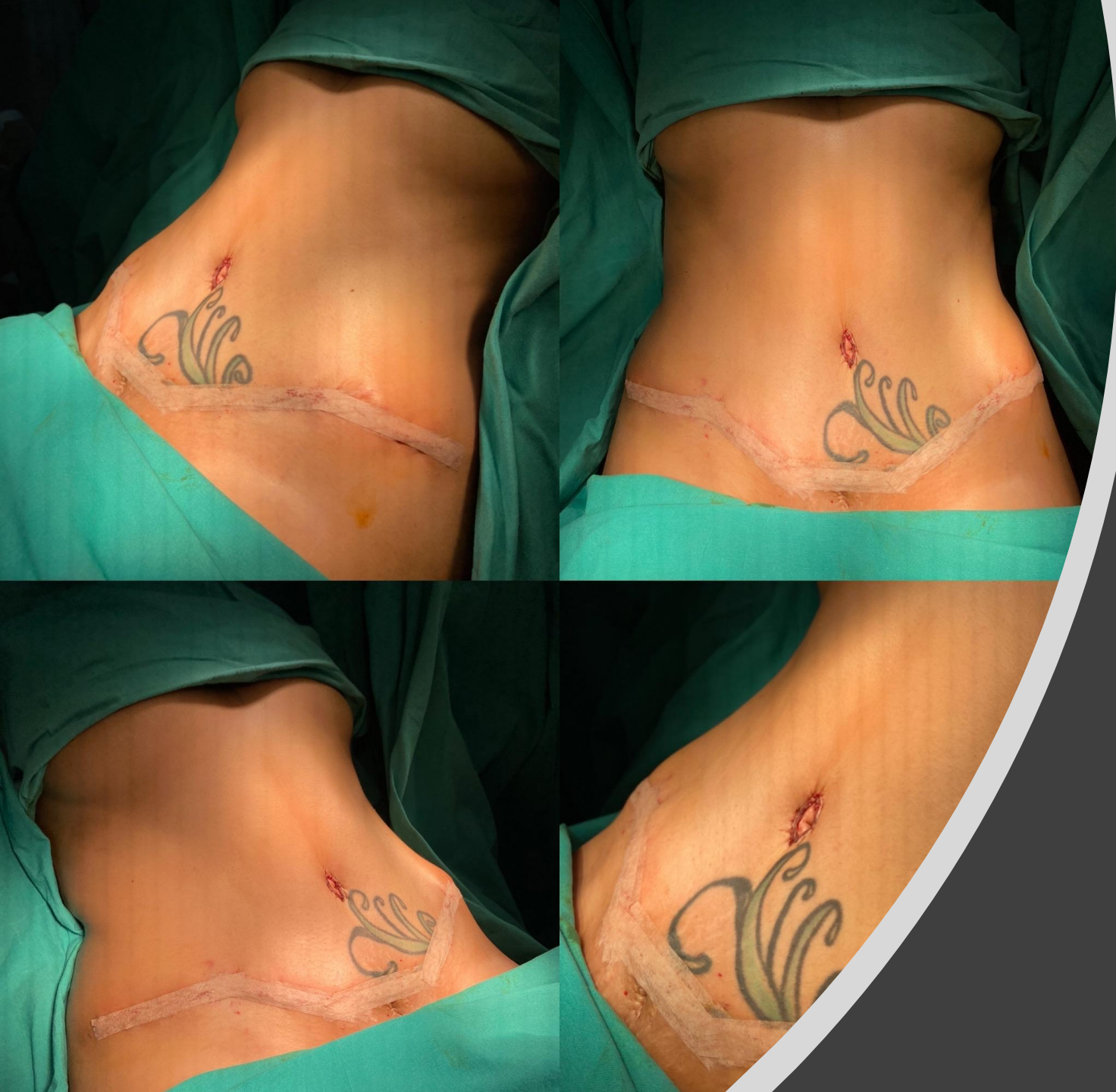

Karin germe/
Abdominoplasti

Karın Germe + MEME DİKLEŞTİRME



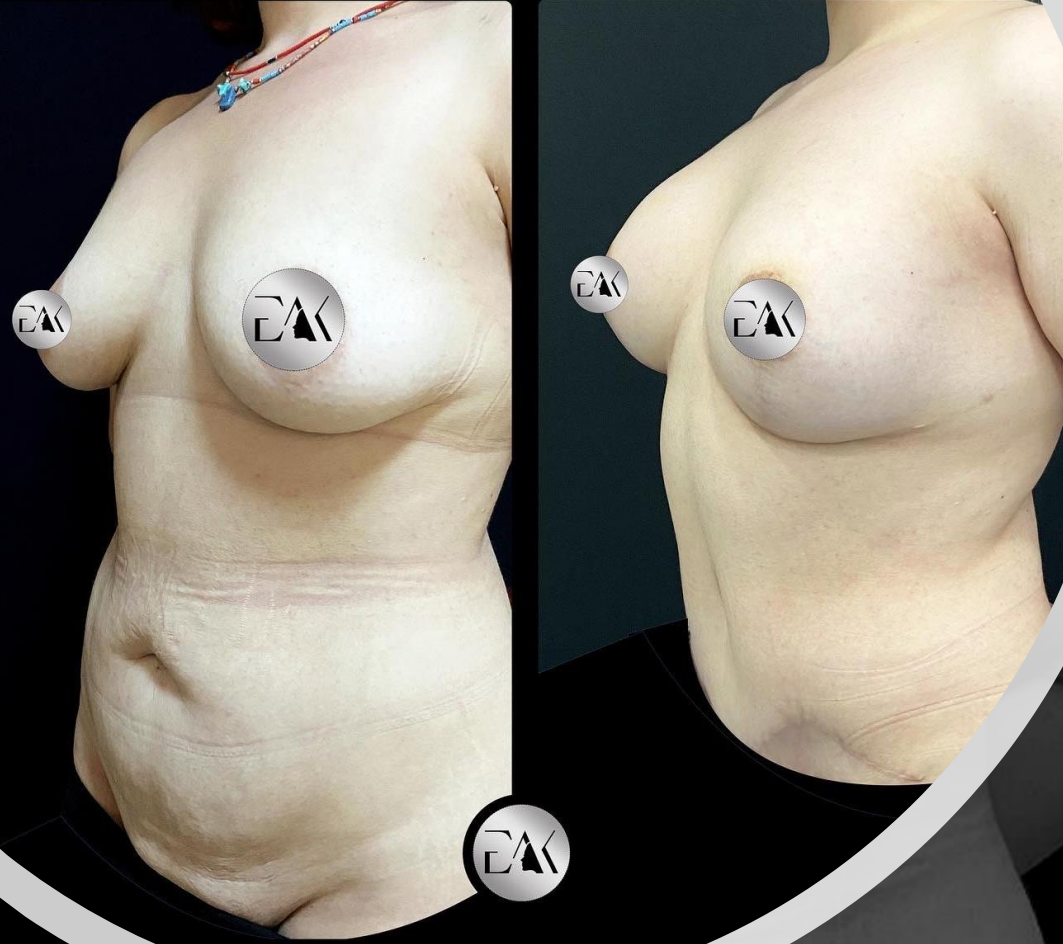

KARIN GERME + MEME
BÜYÜTME DİKLEŞTİRME

Meme
BÜYÜTME + KARIN
GERME



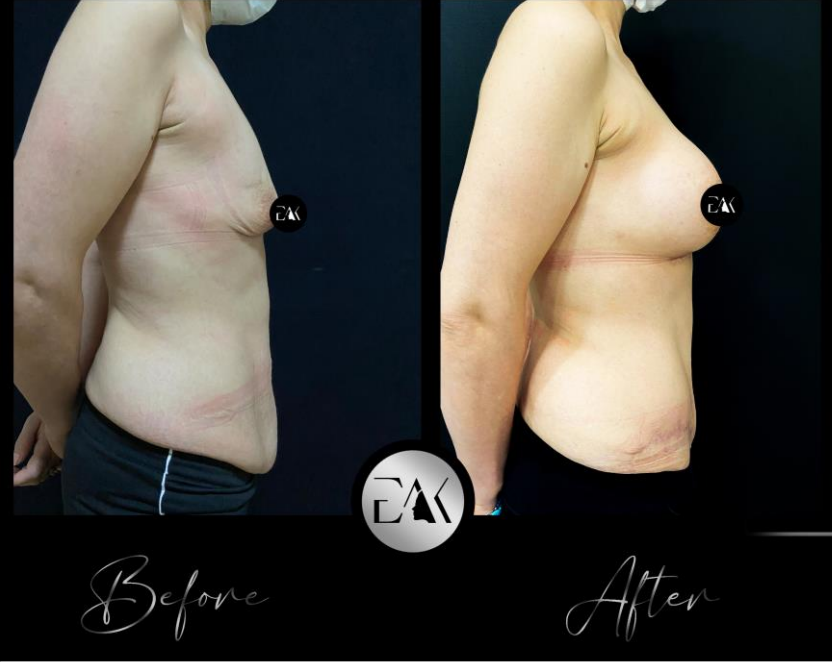

Meme
BÜYÜTME + KARIN
GERME



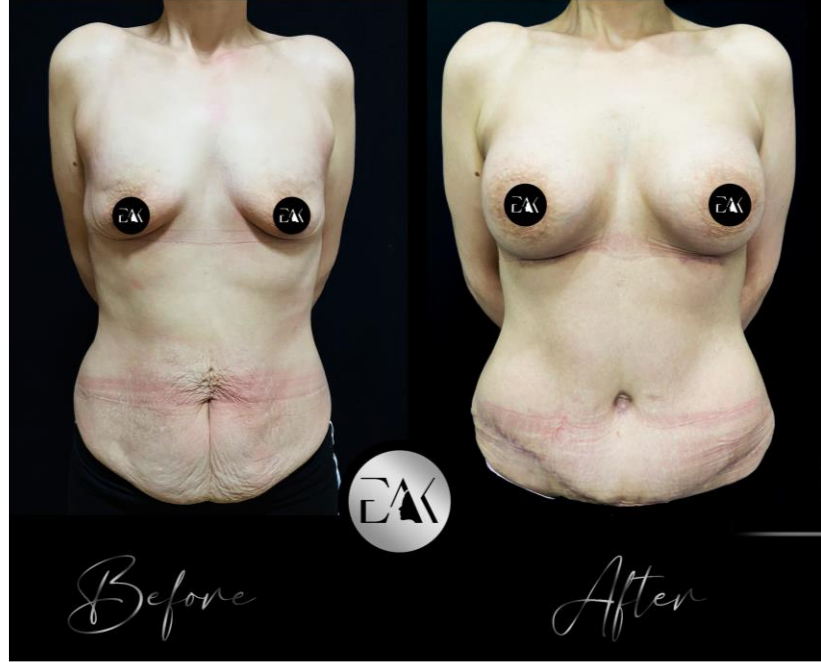

Meme
BÜYÜTME + KARIN
GERME



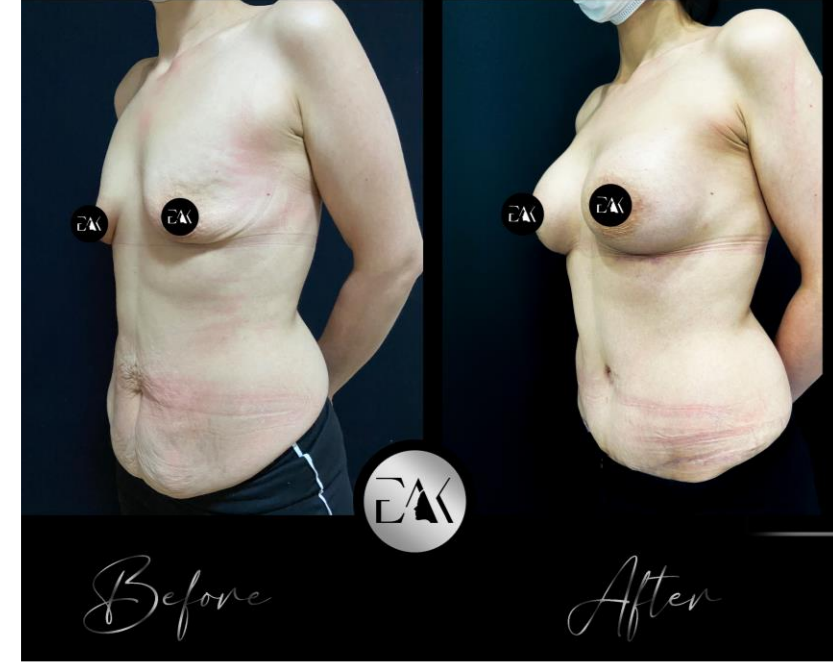

- POSTBARİATRİK CERRAHİ

KARIN GERME + MEME BÜYÜTME DİKLEŞTİRME



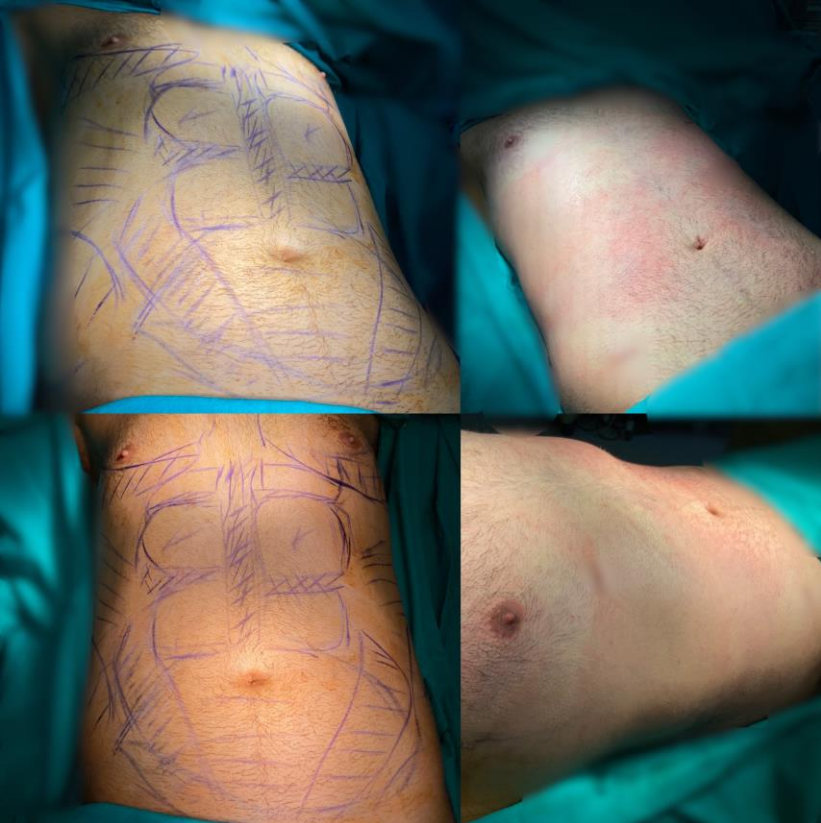

LIPO MD PRIME

LIPOSCULPTURE

MD LIPO TEAM FROM
BRASIL

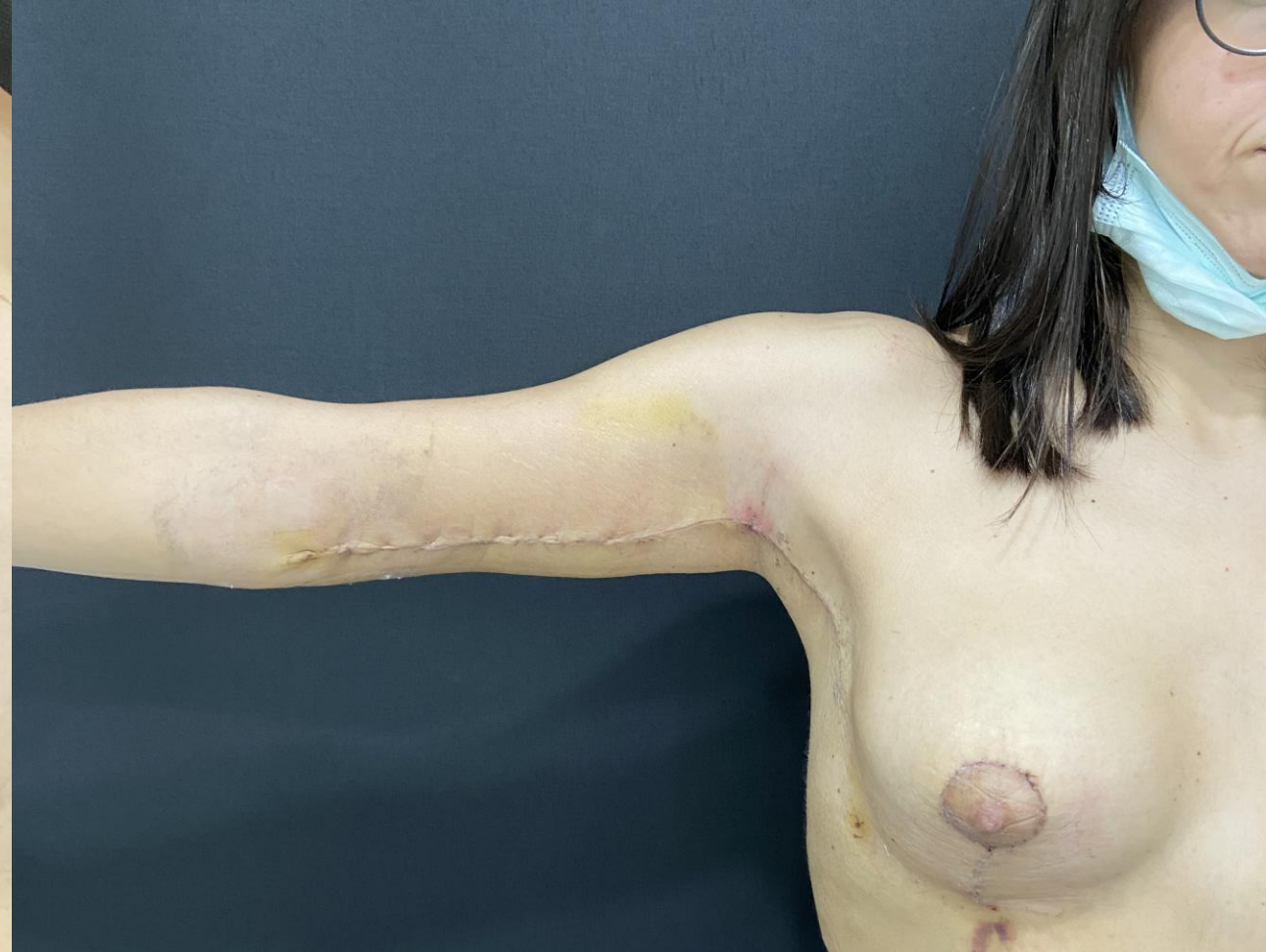

Kol germe

Onkoplastik Meme
Cerrahisi,
Meme Rekonstrüksiyonu

ERKEN VE GEÇ MEME REKONSTRÜKSİYONU

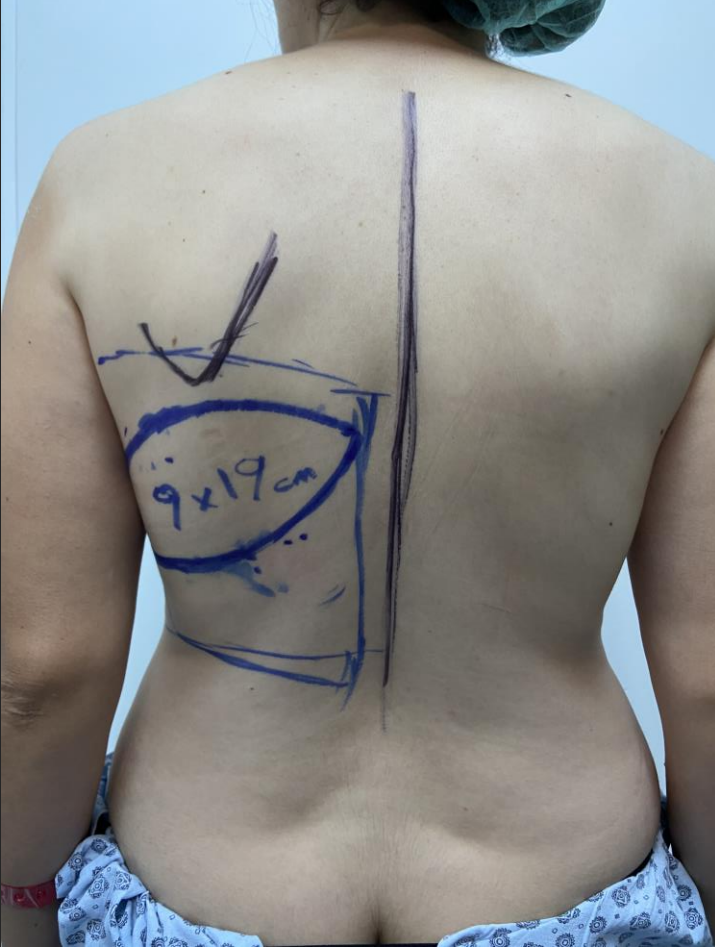

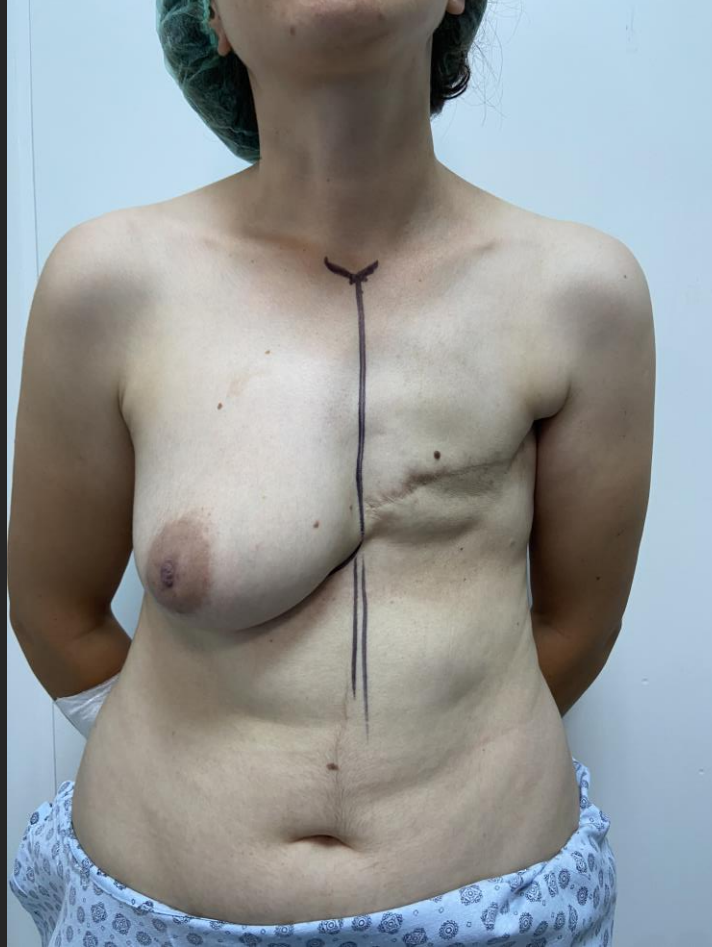

- 35 YAŞ K
- BRCA1-2 GENİ +
- SOL 3 YIL ÖNCE MODİFİYE RADİKAL MASTEKTOMİ
- CERRAHİ PLANI;
- SAĞ NİPPE VE CİLT KORUYUCU MASTEKTOMİ
- SOL TARAF LATİSSİMUS DORSİ KAS-DERİ FLEBİ+ MEME PROTEZİ
- SAĞ TARAF DİREKT İMPLANT İLE ONARIM



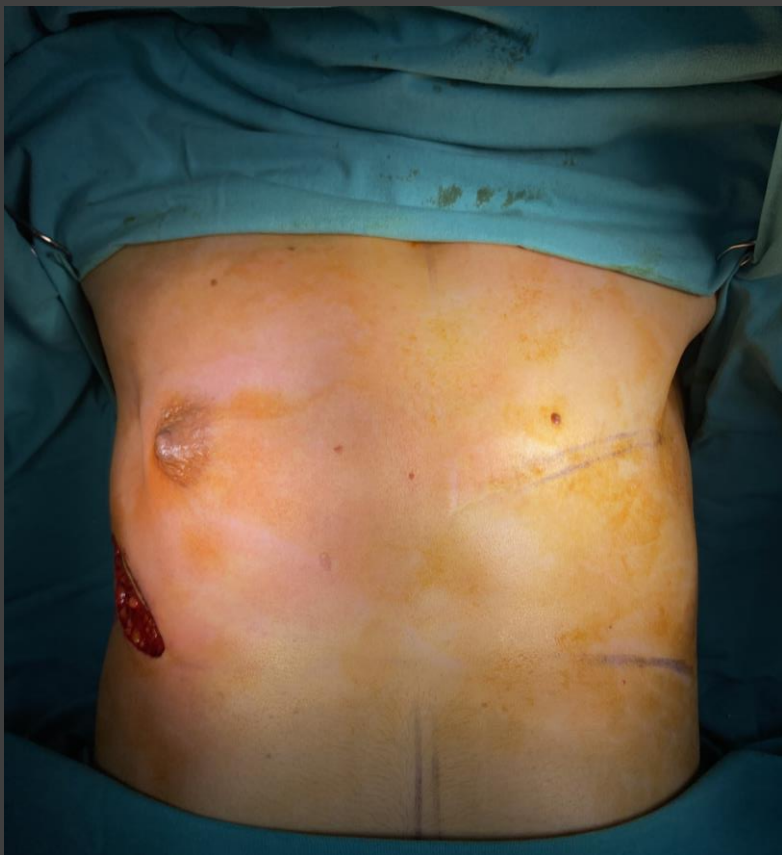

SAĞ İMMEDIATE RCN
SOL LATE RCN





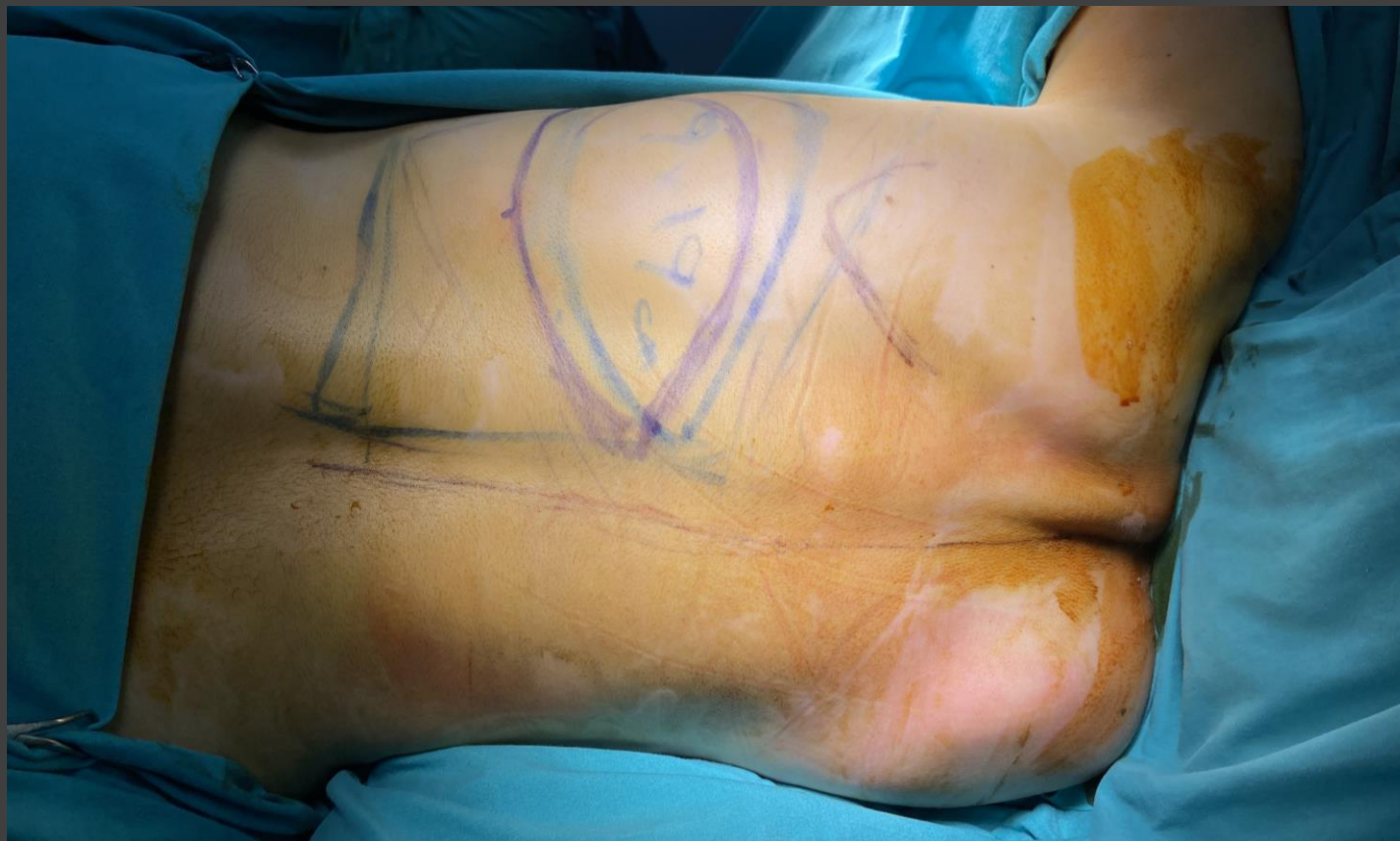

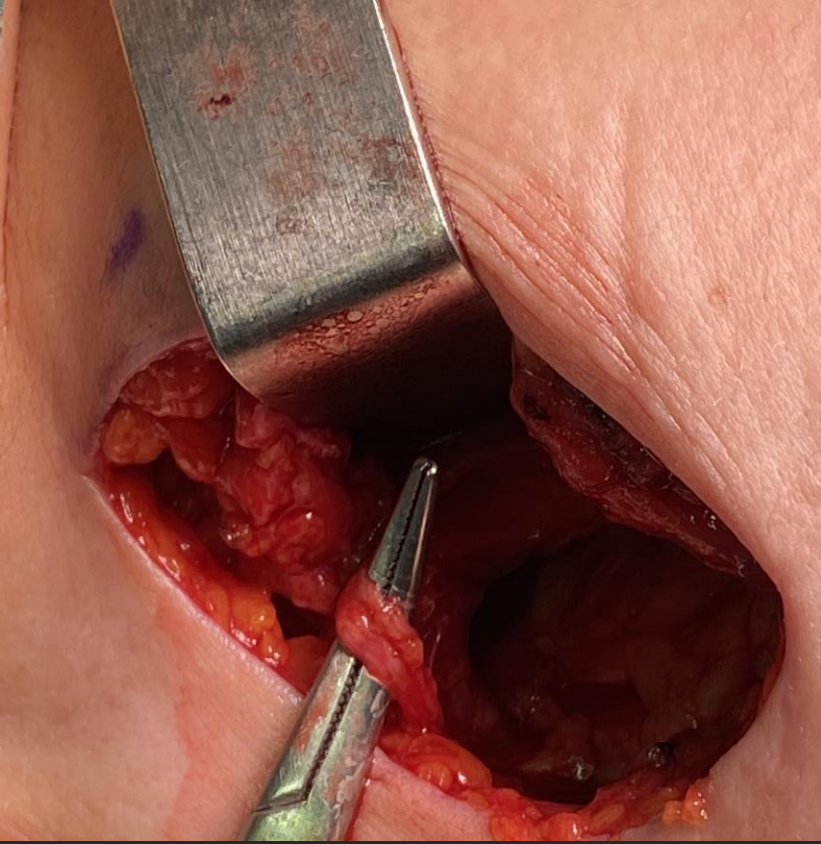

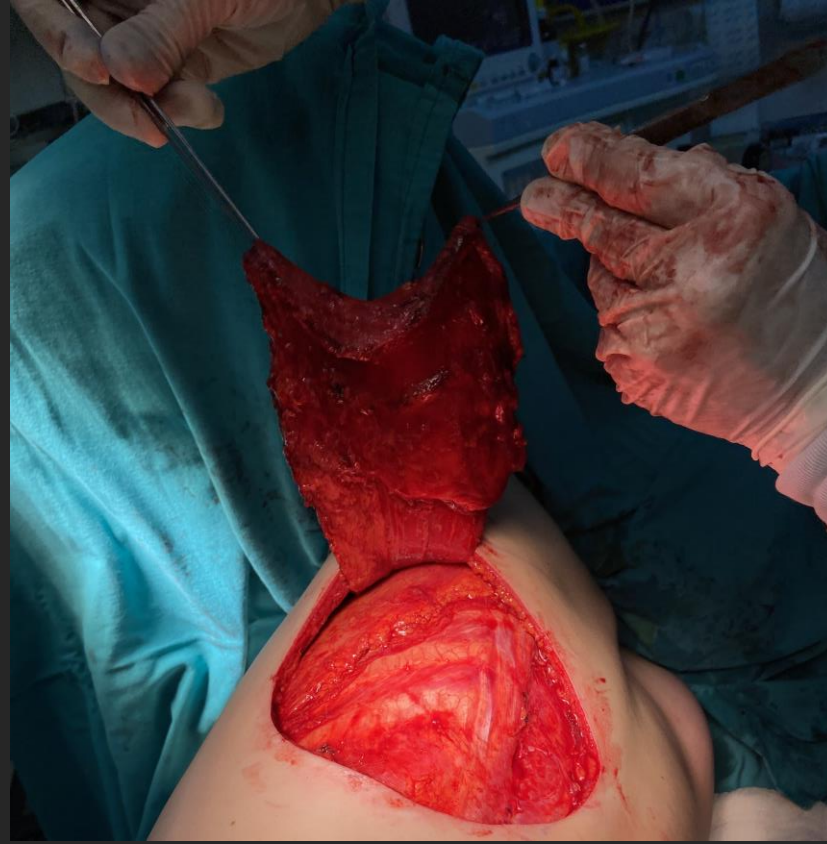

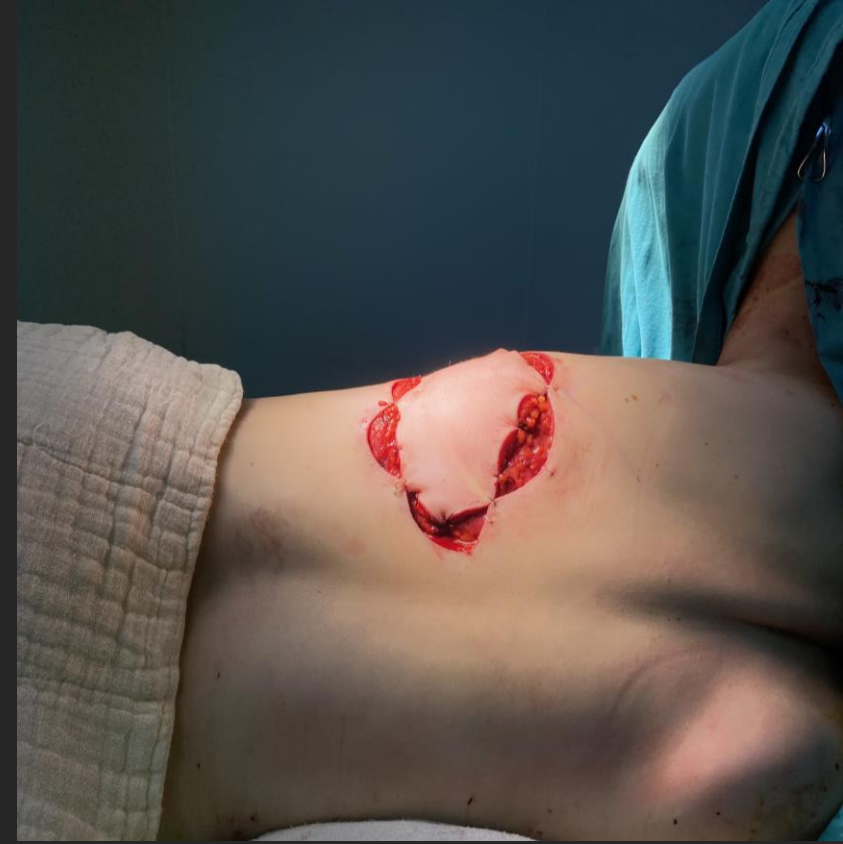

NERVUS
TORACODORSALIS

- LATİSSİMUS DORSİ MYOKUTANÖZ FLEBİ



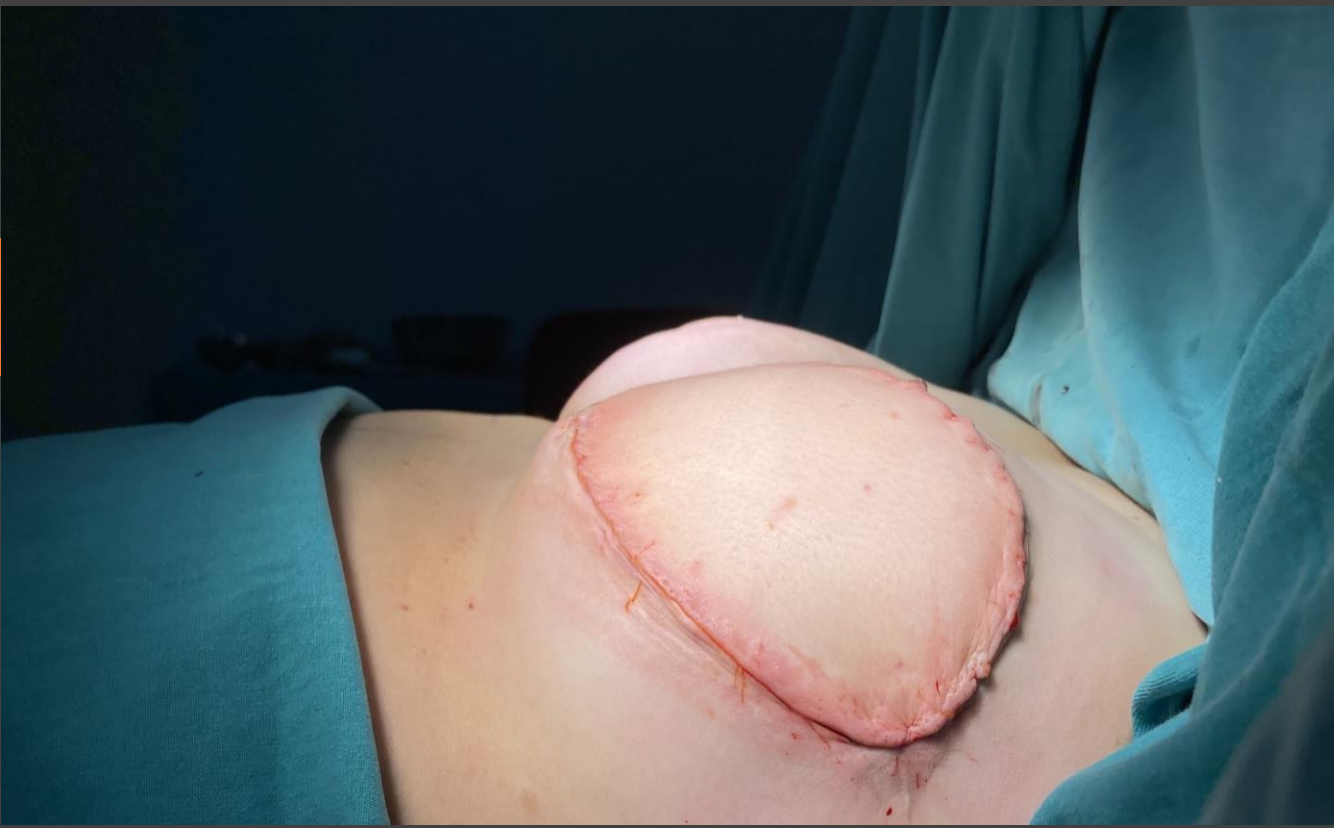

-SAĞ 350 CC MODERATE PLUS
YUVARLAK İMPLANT

-SOL 250 CC MODERATE PLUS
YUVARLAK İMPLANT





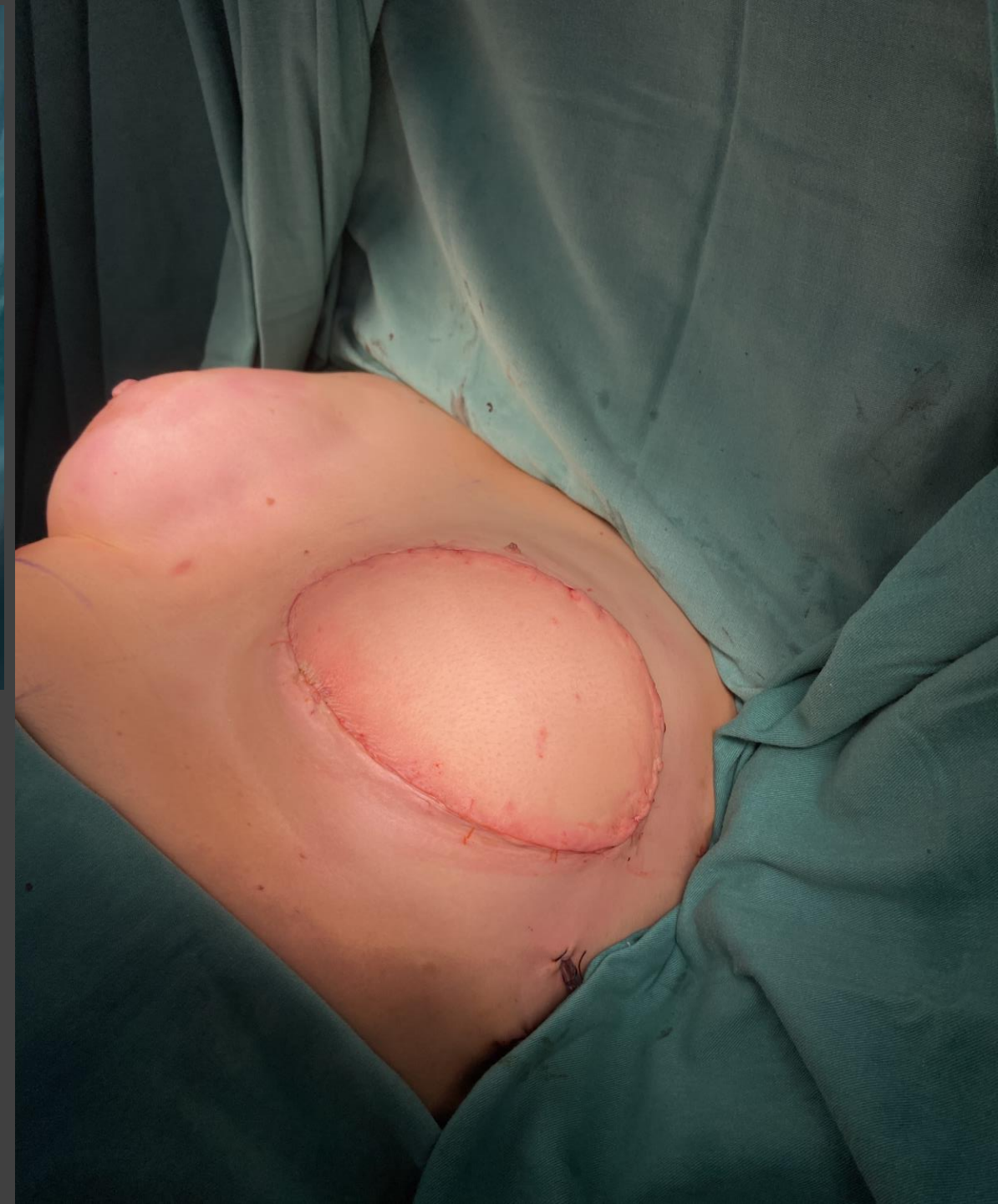

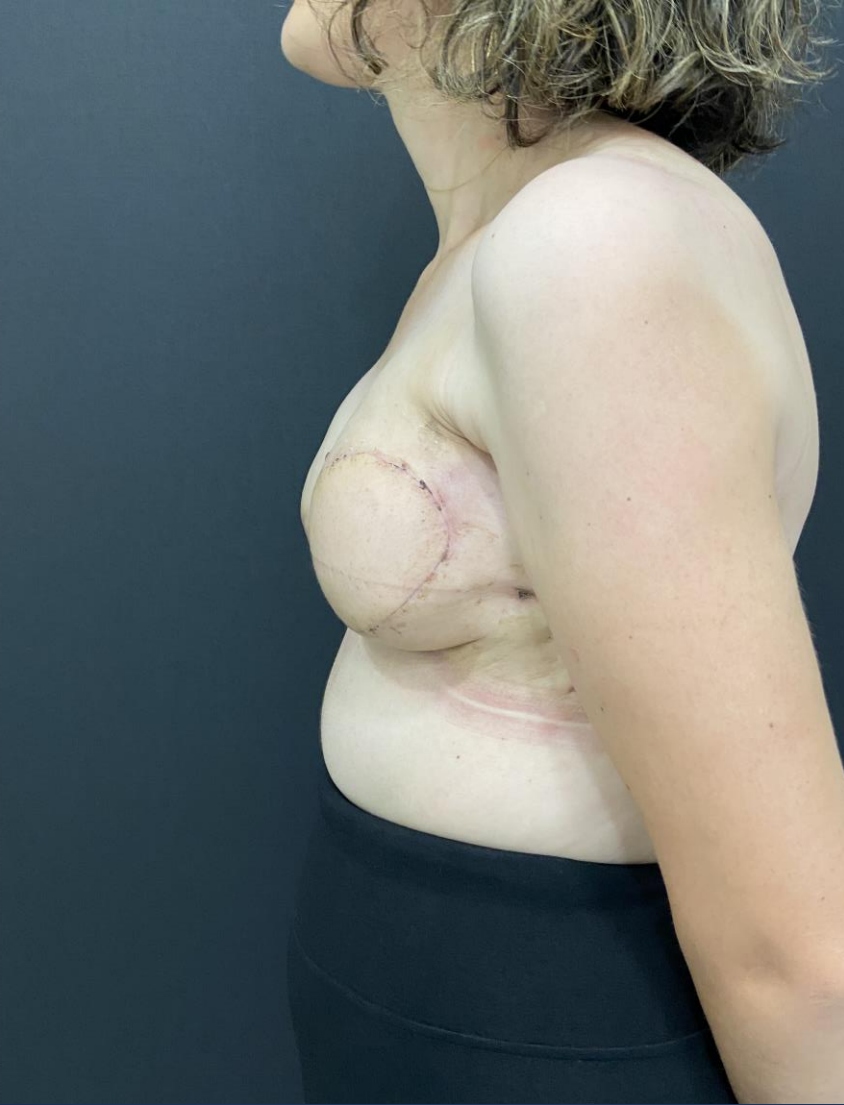

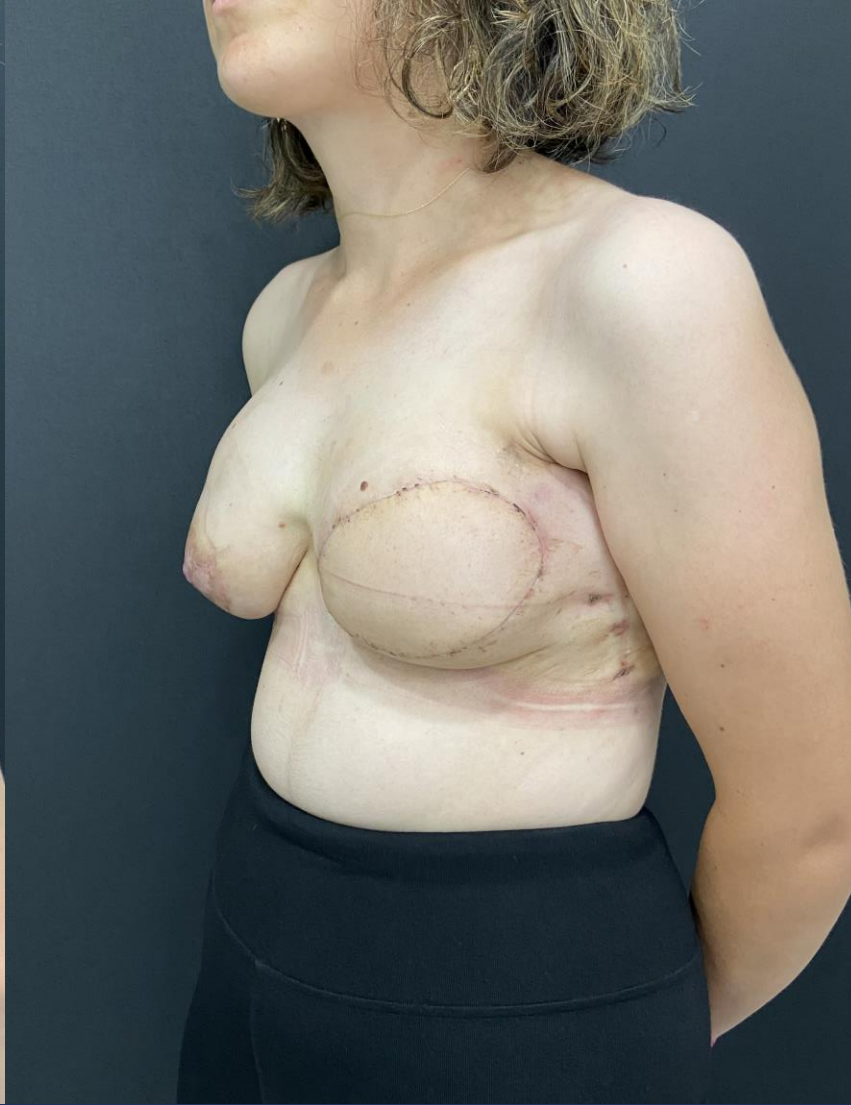

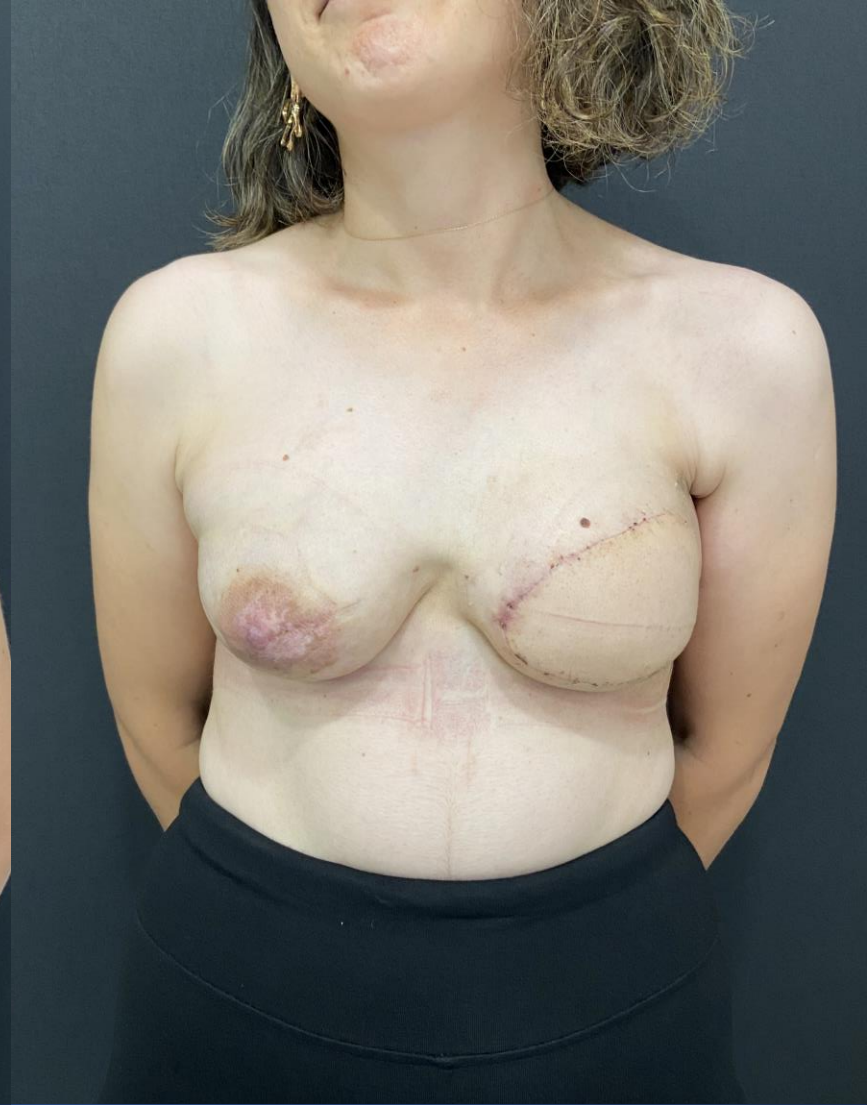

POSTOP 1. AY



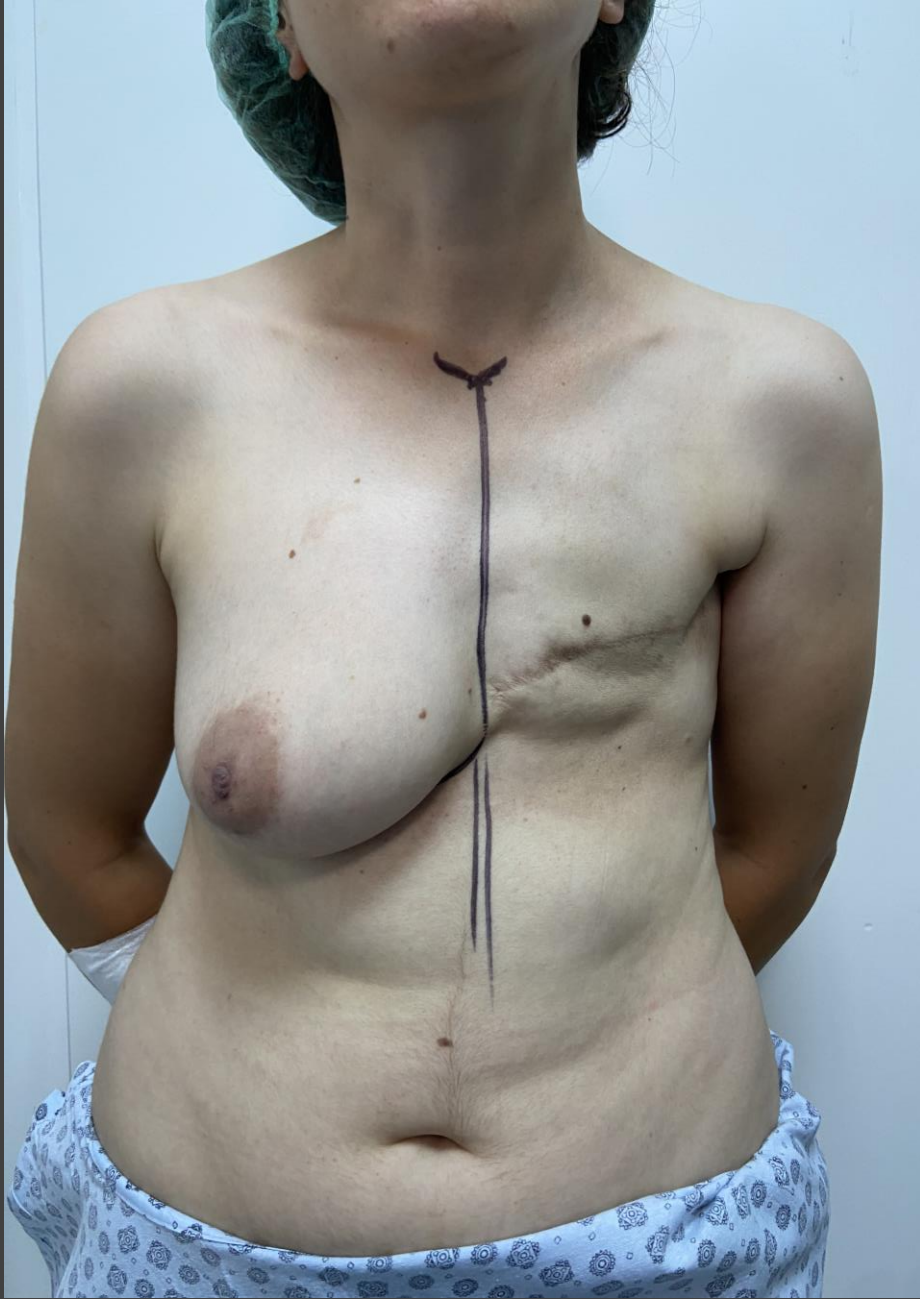

ÖNCESİ



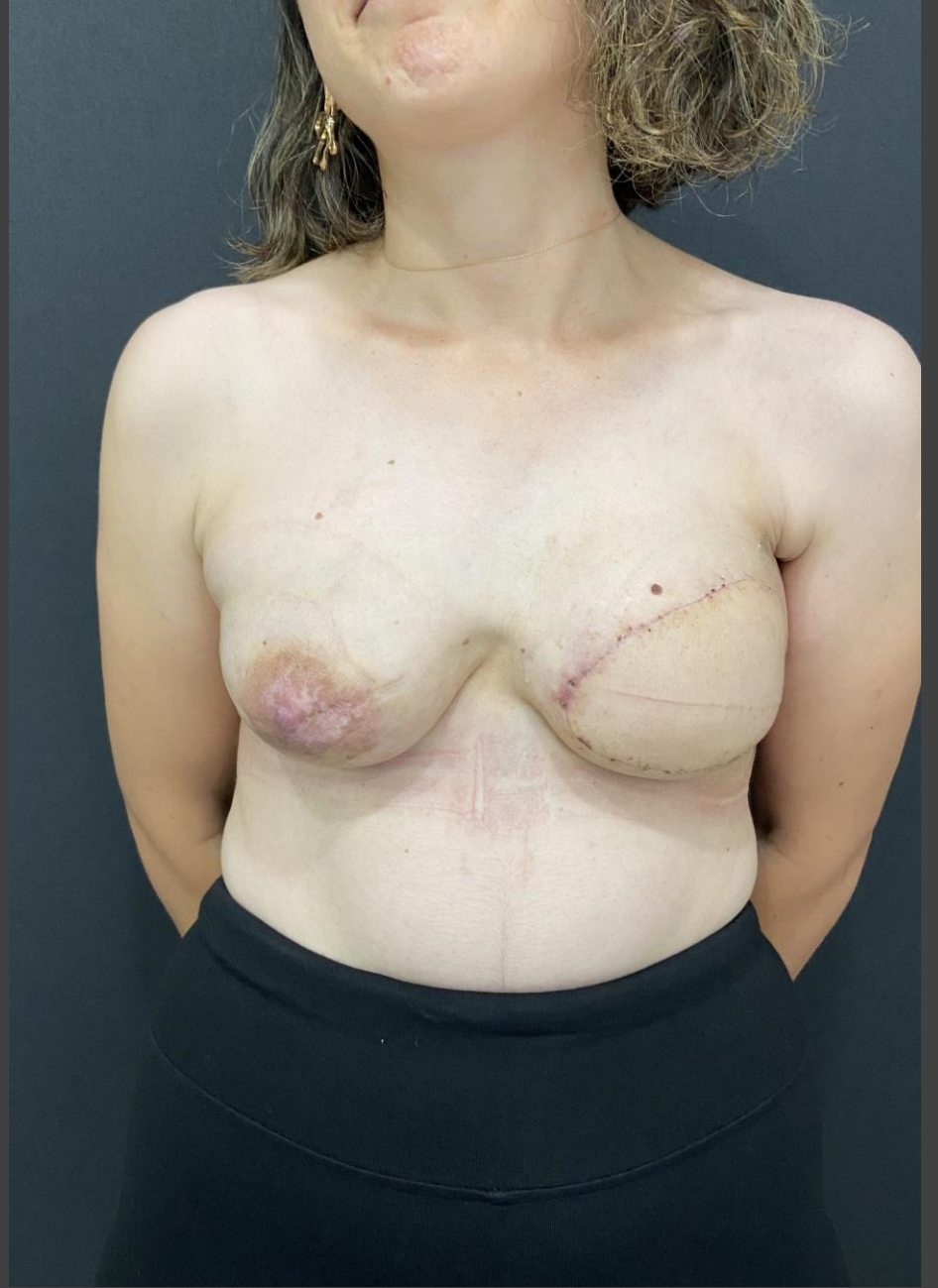

POST OP 1. AY

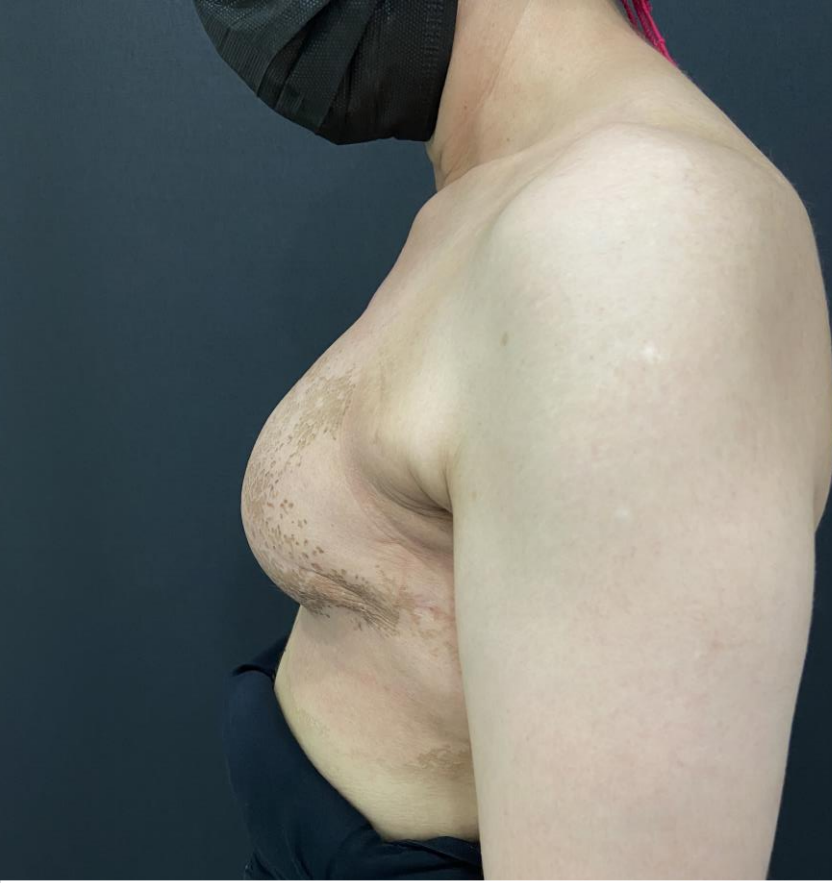

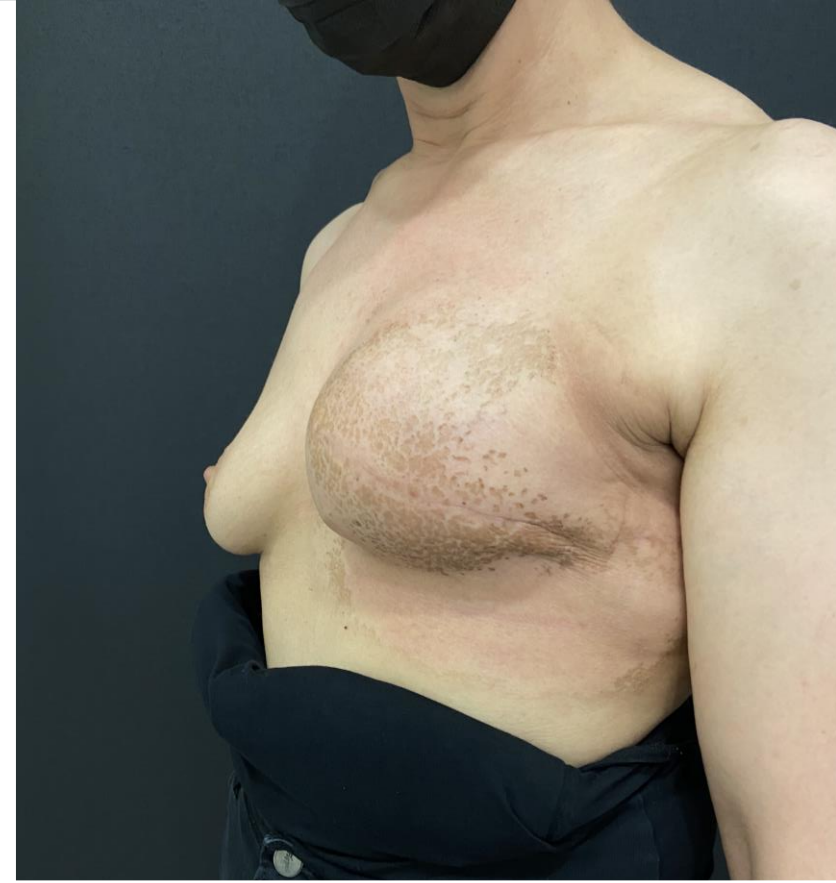

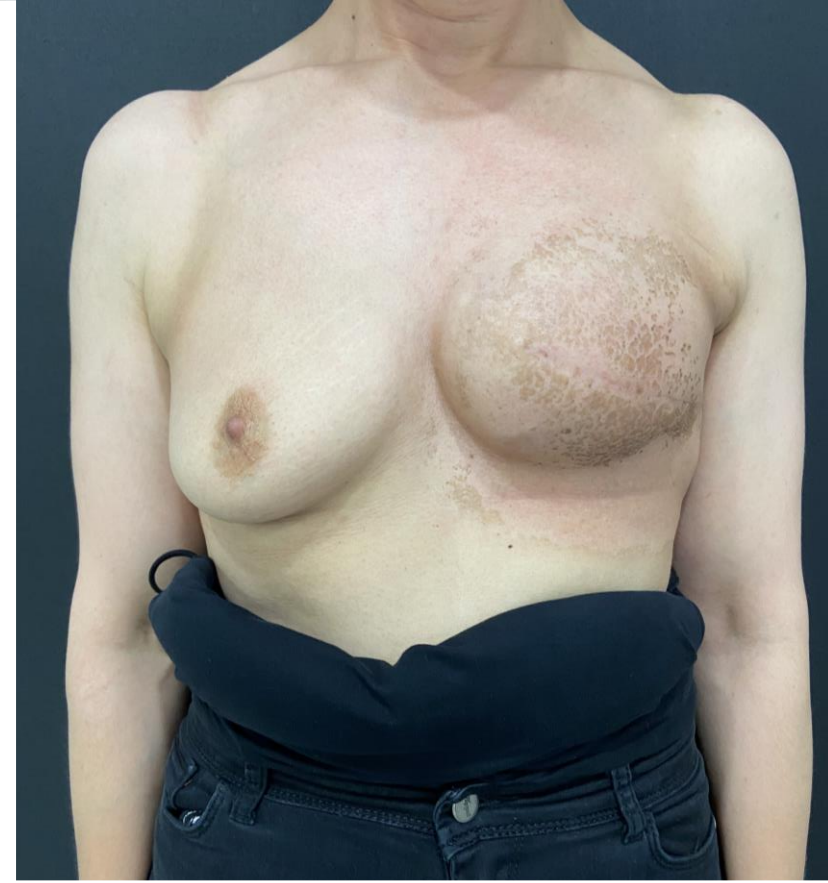

- İMMEĐİATE LATE (ERKEN-GEÇ) REKONSTRÜKSİYON
RADİYOTERAPİ
EKSPANDER(BALON) İMPLANT
TUTOPATCH /GALAFLEX/ADM/PROLENMESH ..



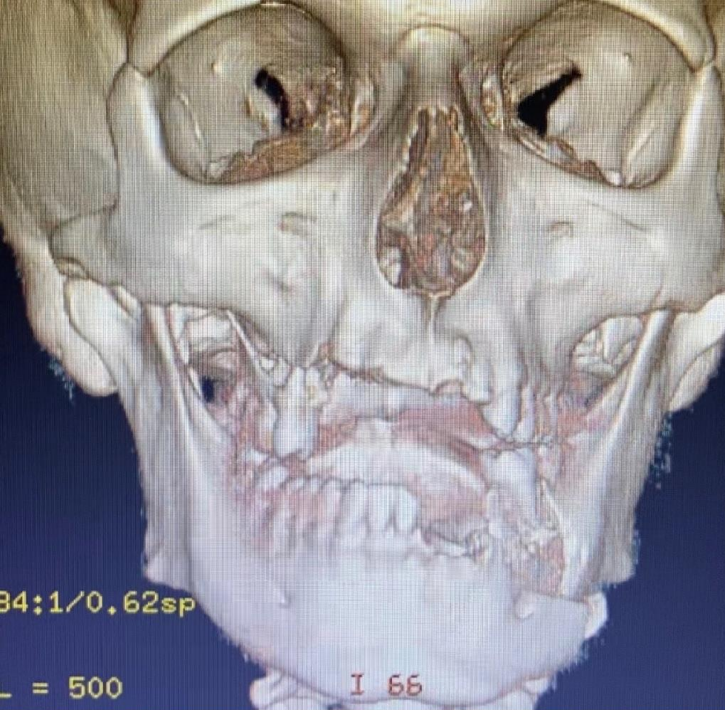

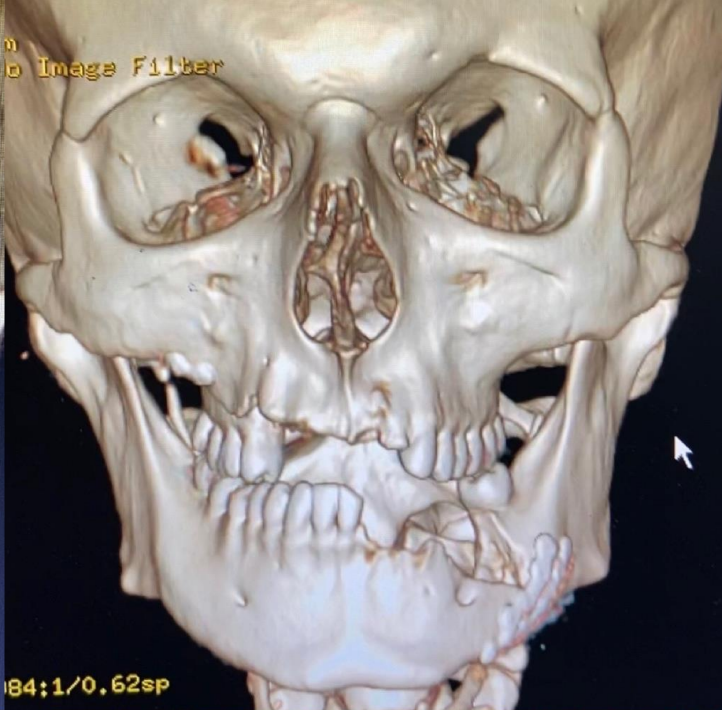

Maksillofasyal Cerrahi





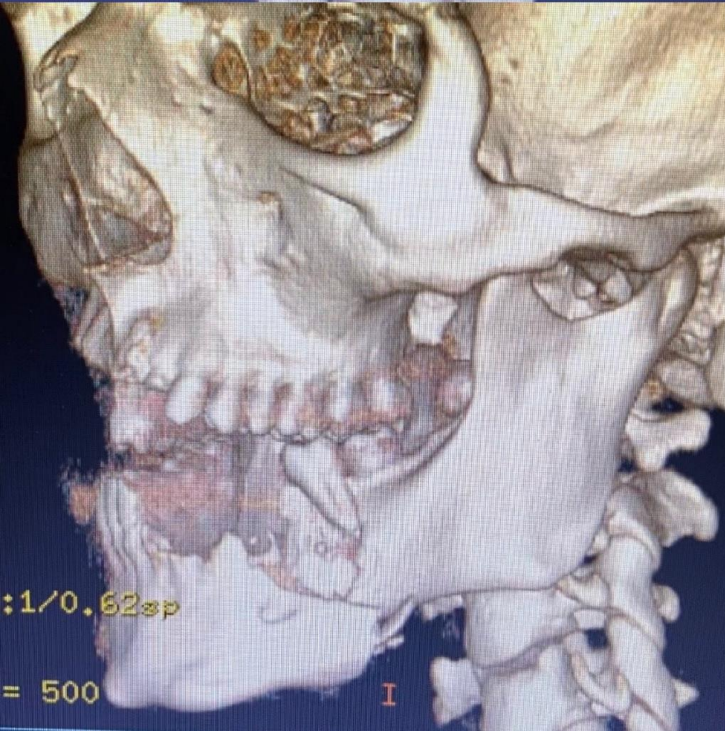

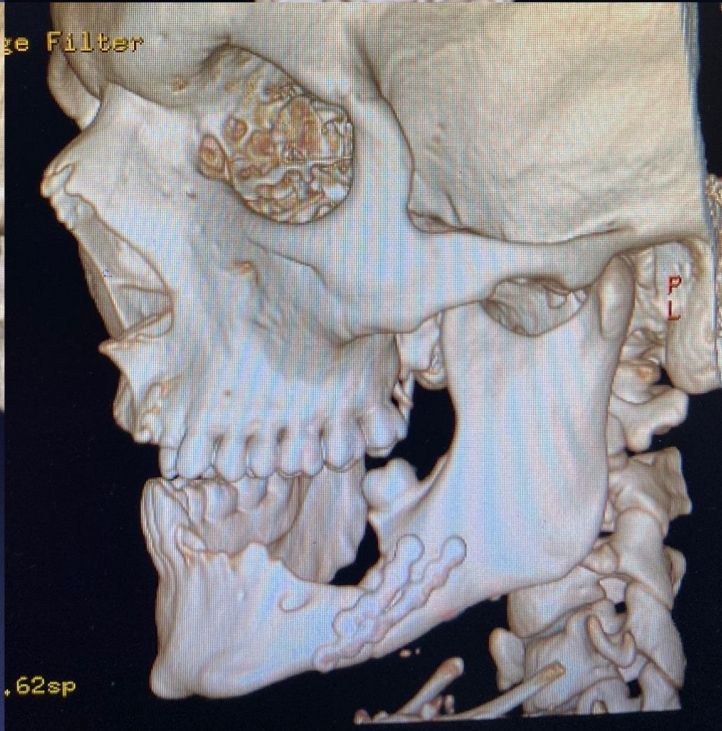

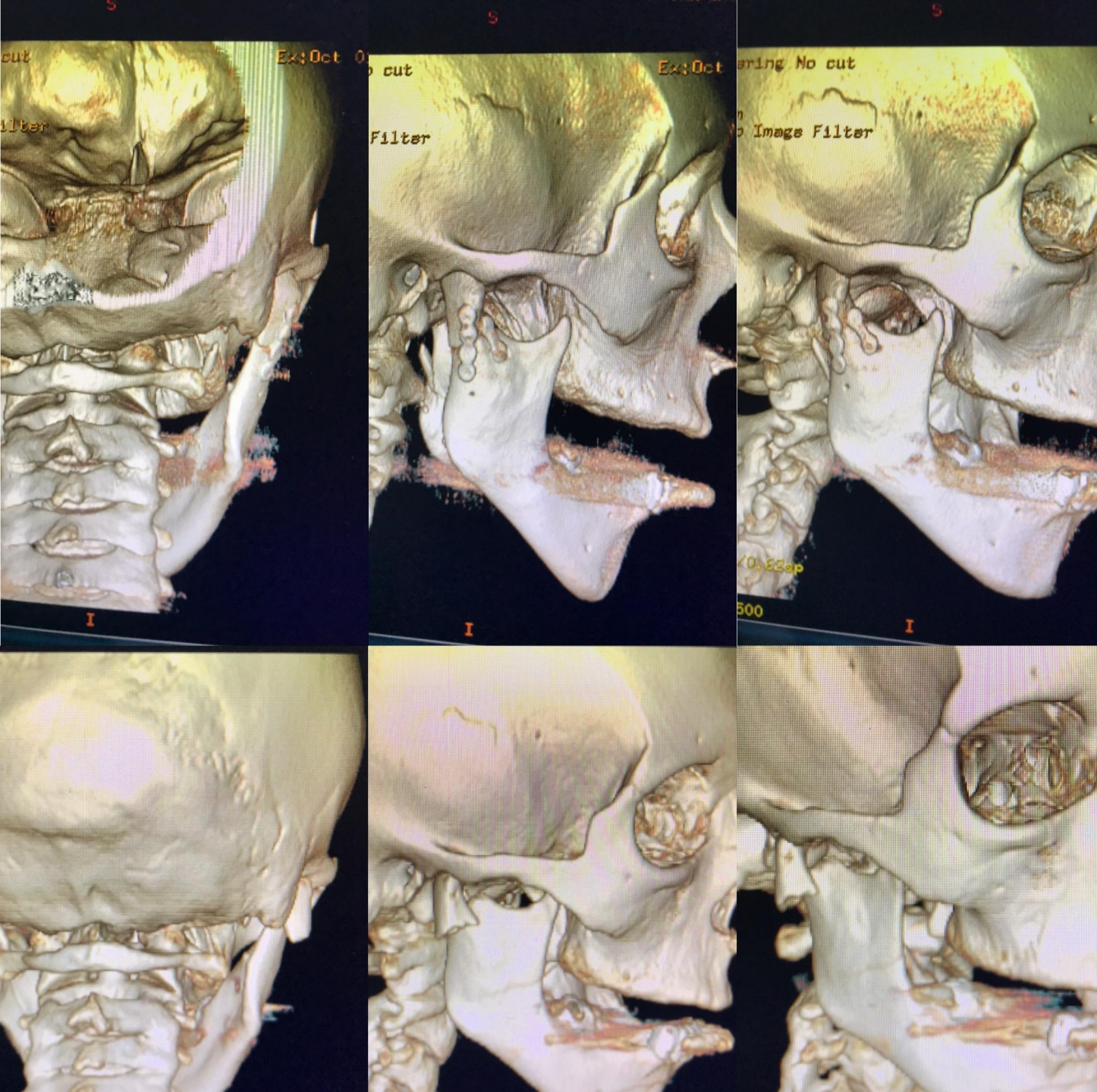

MANDİBULA KONDİL /SUBKONDİL KIRIKLARI

Türk Plastik Rekonstrüktif ve
Estetik Cerrahi Derneği



100
YIL
MILLÎ HAYATININ 100. YILI

ONDOKUZ MAYIS ÜNİVERSİTESİ
TIP FAKÜLTESİ

ZORLU REPLANTASYON OLGULARI

Dr. Enes Aqah Kodalak, Dr. Yusuf Kenan Yılmaz,
Dr. Gökhan Akkök, Dr. Hakan Aktaş, Dr. Emre Kıymık,
Dr. Sinan Topuz

TEK PARMMAK REPLANTASYONU



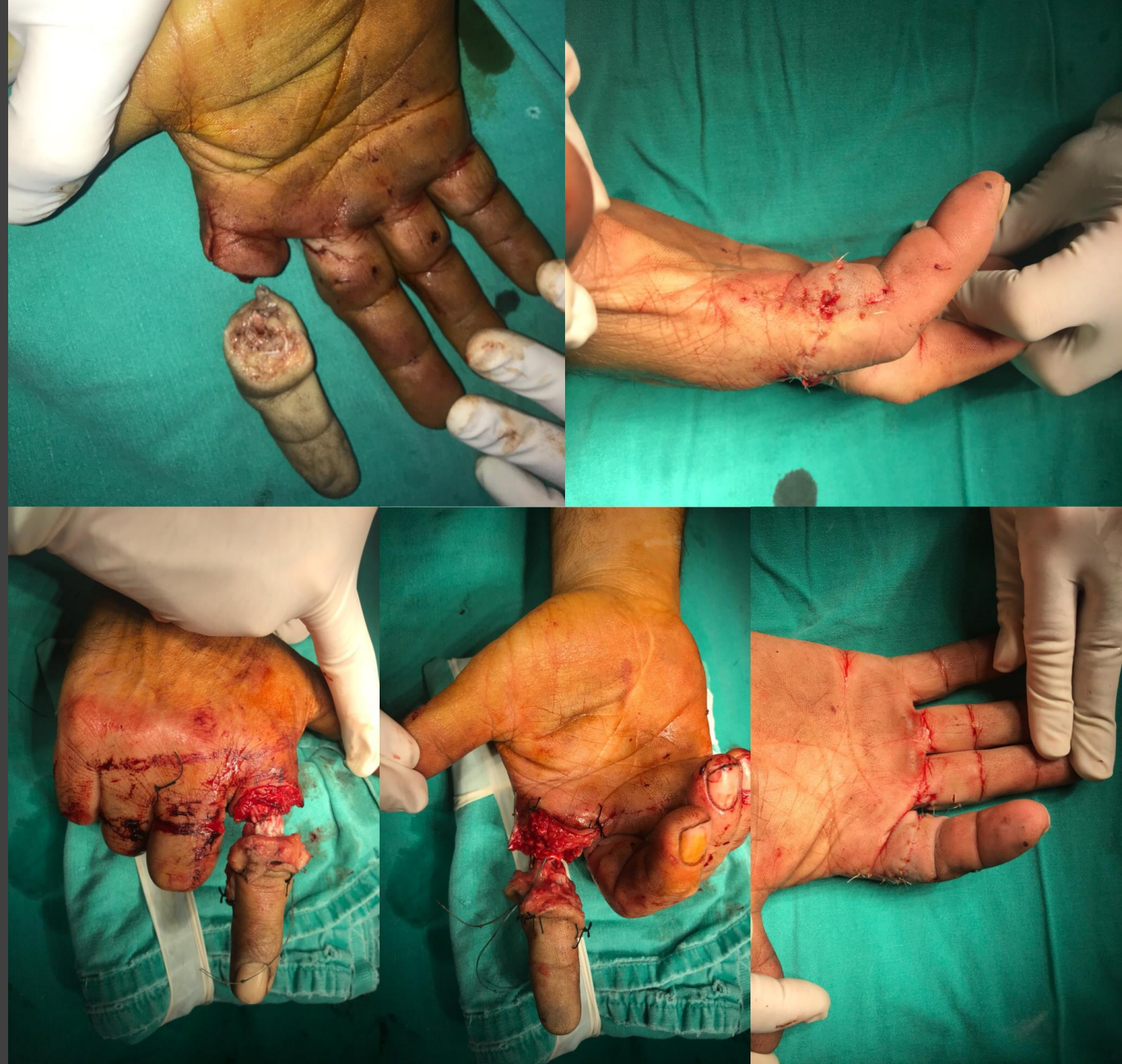

TEK PARMMAK REPLANTASYONU



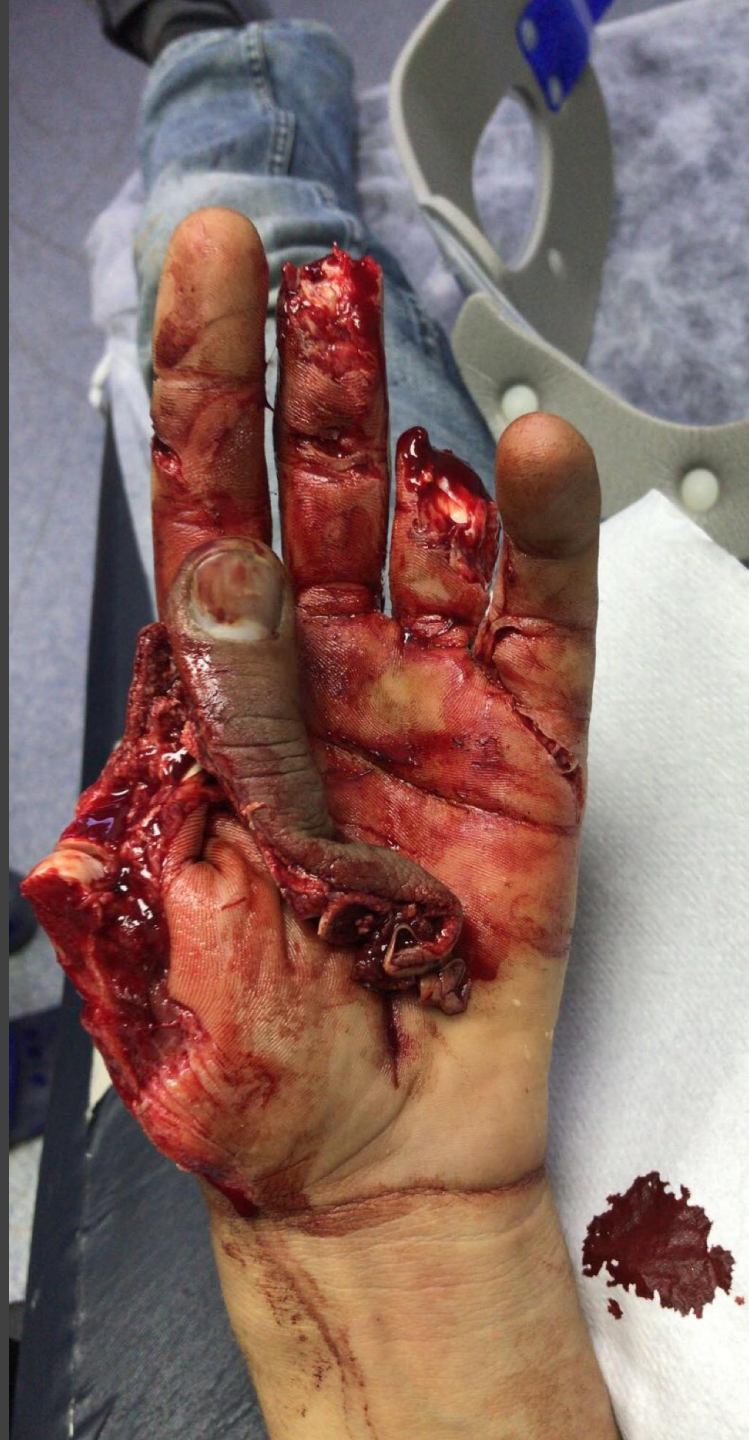

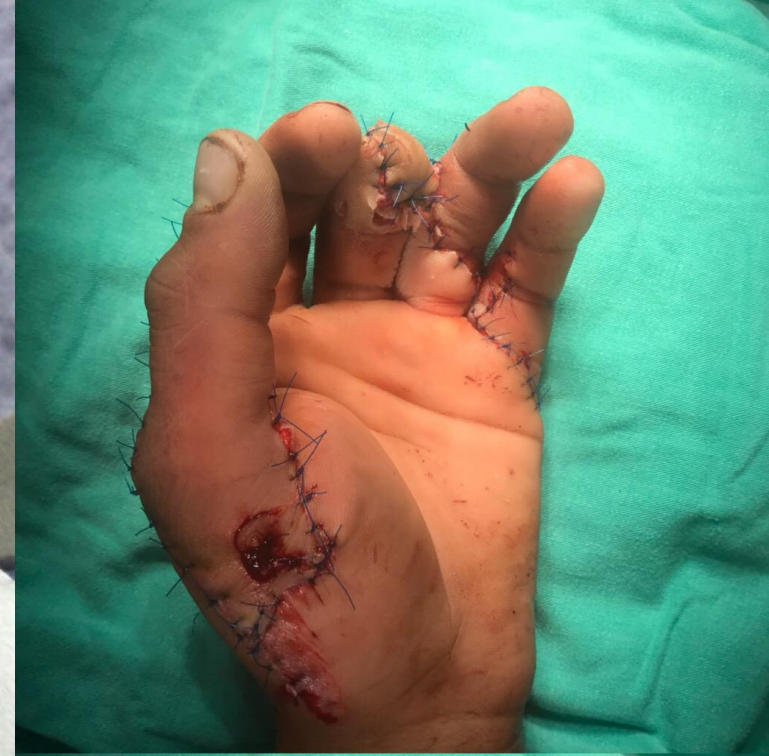

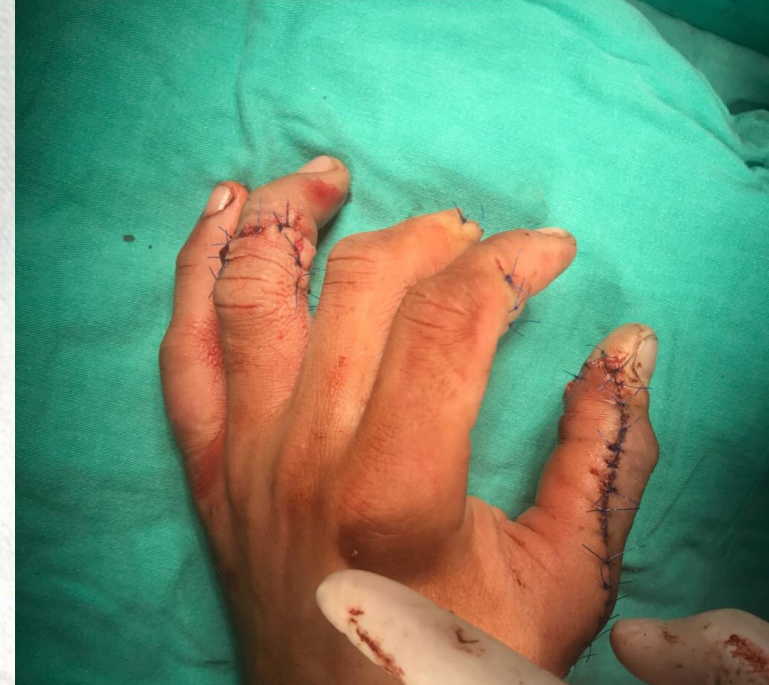

ÇOKLU PARMAK REPLANTASYONU



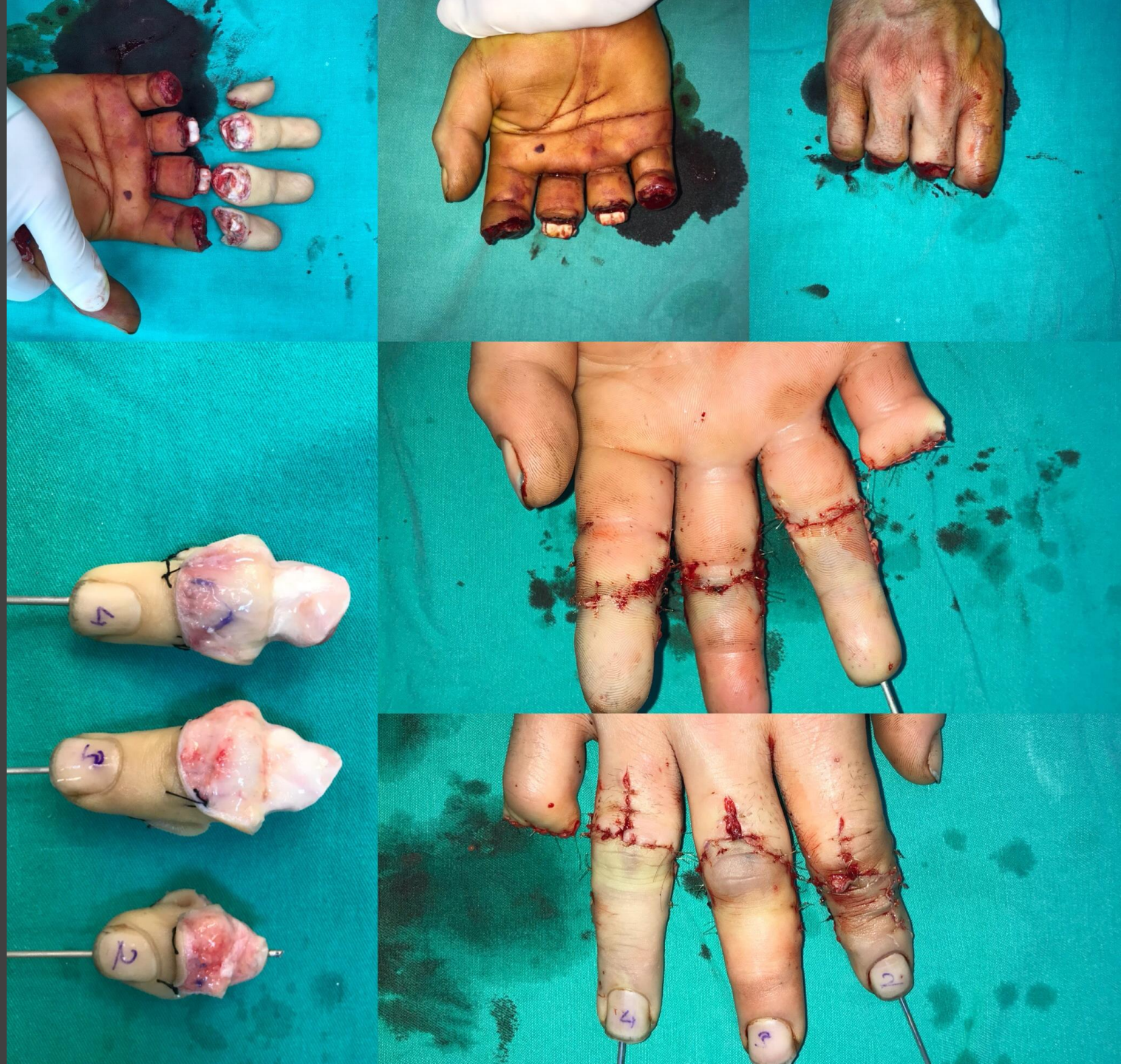

EL REPLANTASYONU



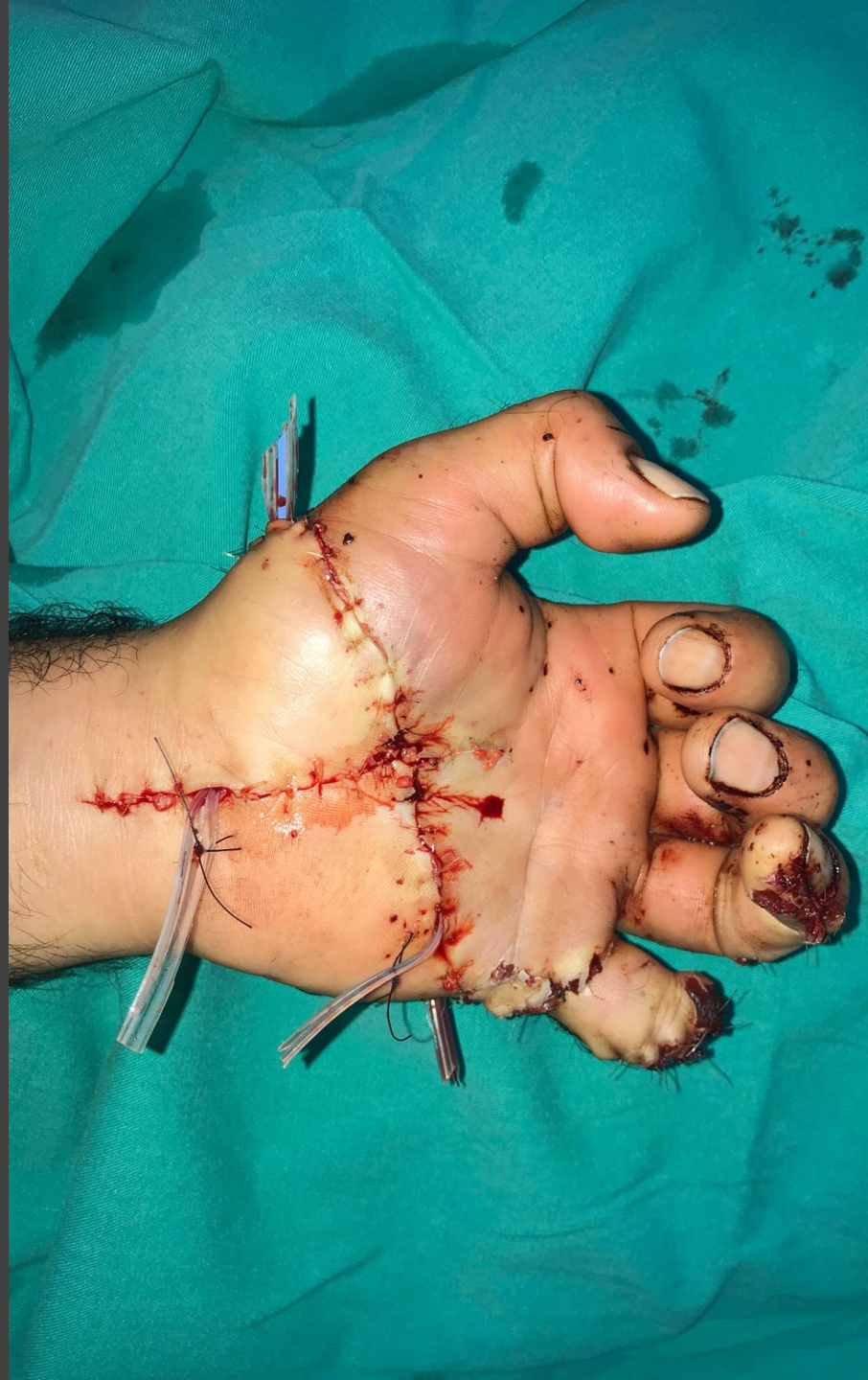

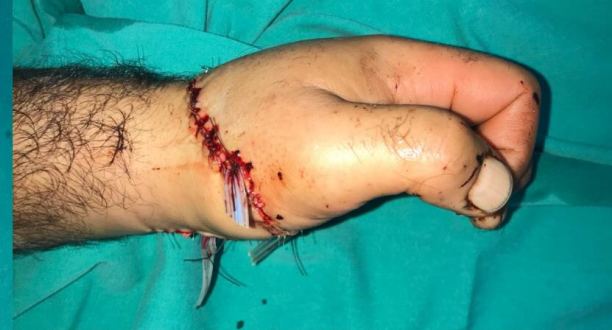

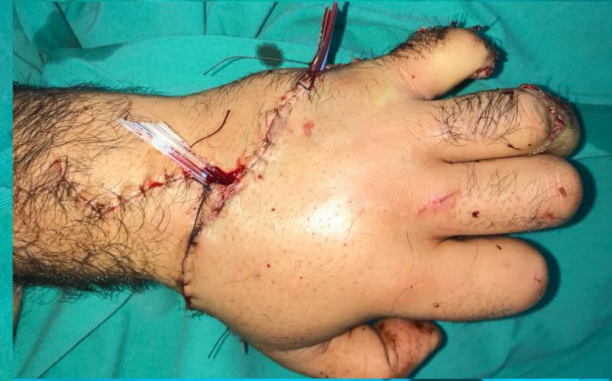

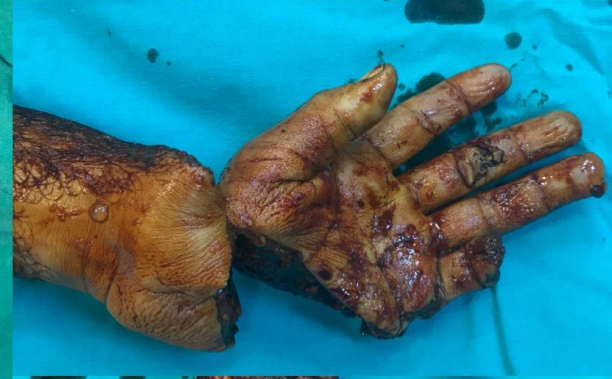

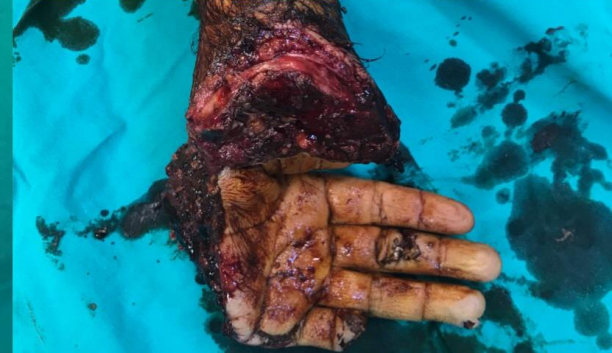

1/3 PROKSİMAL SEVİYE KOL AMPUTASYONU

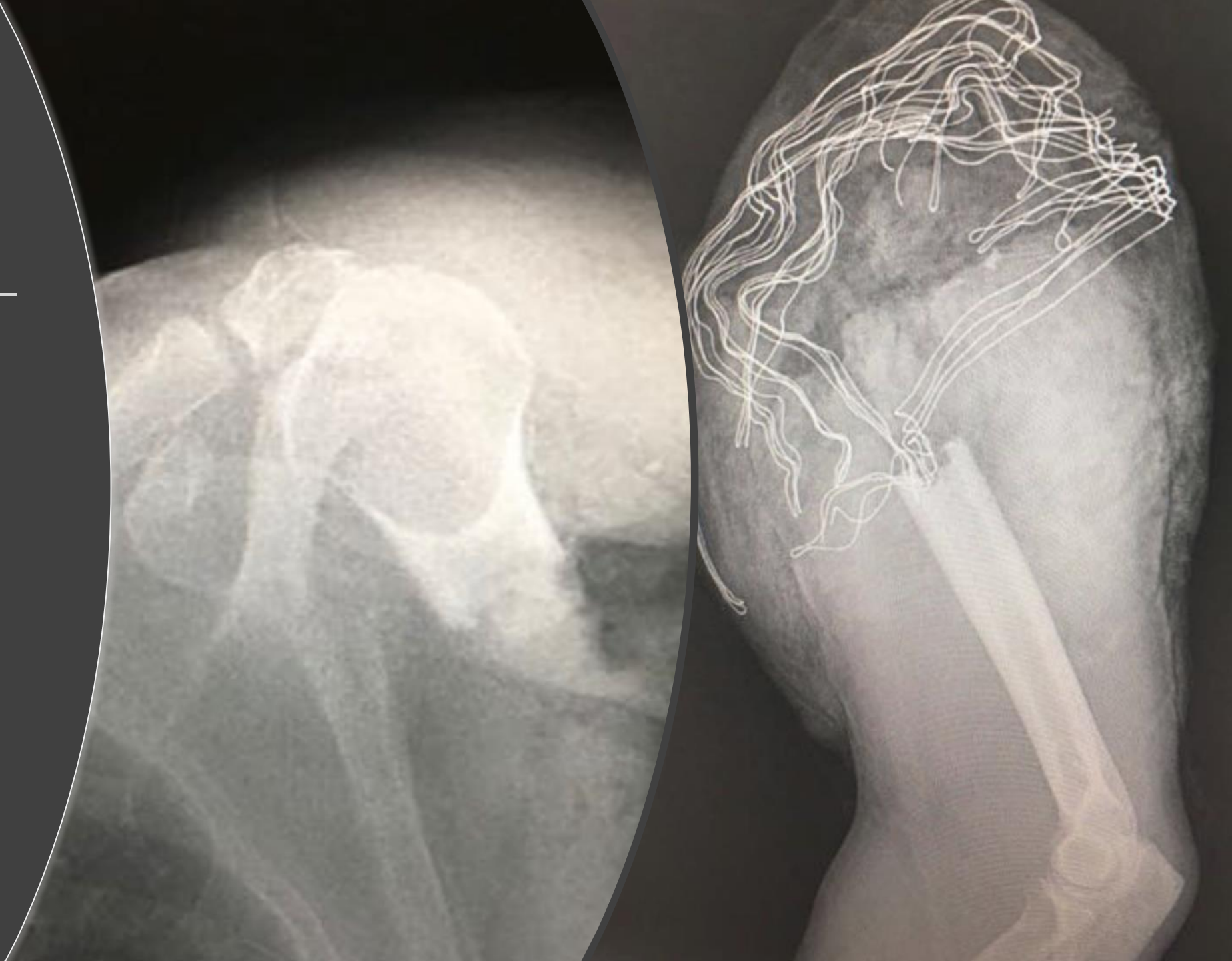

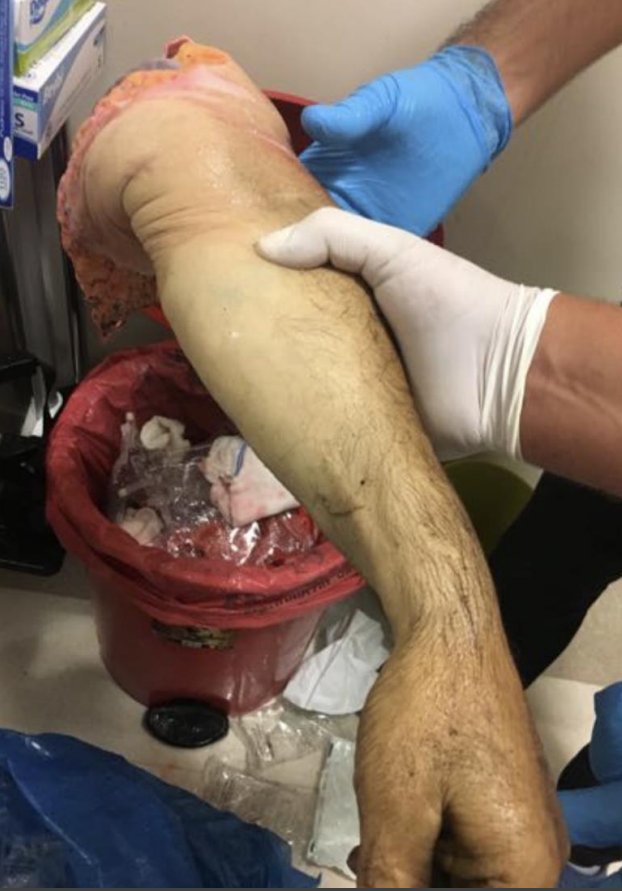

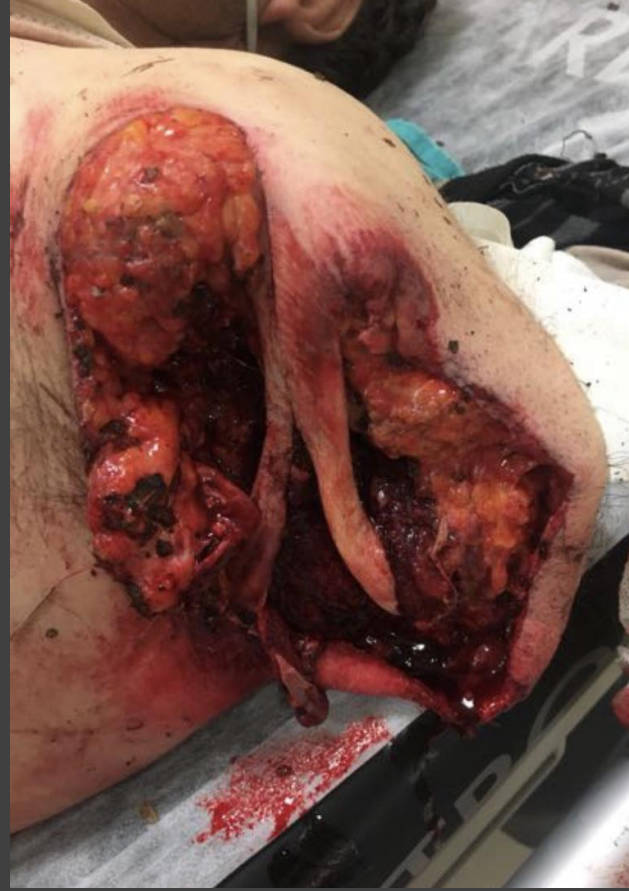

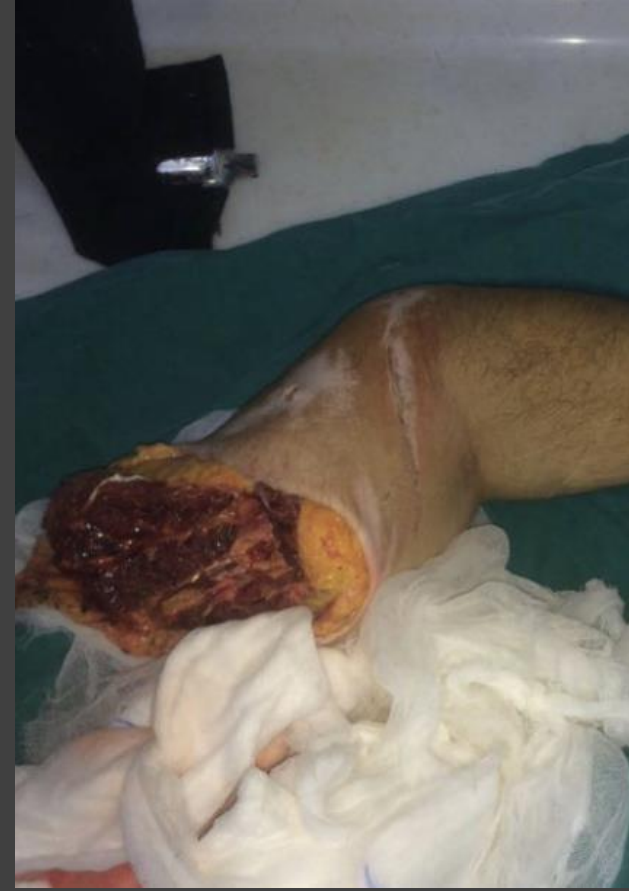

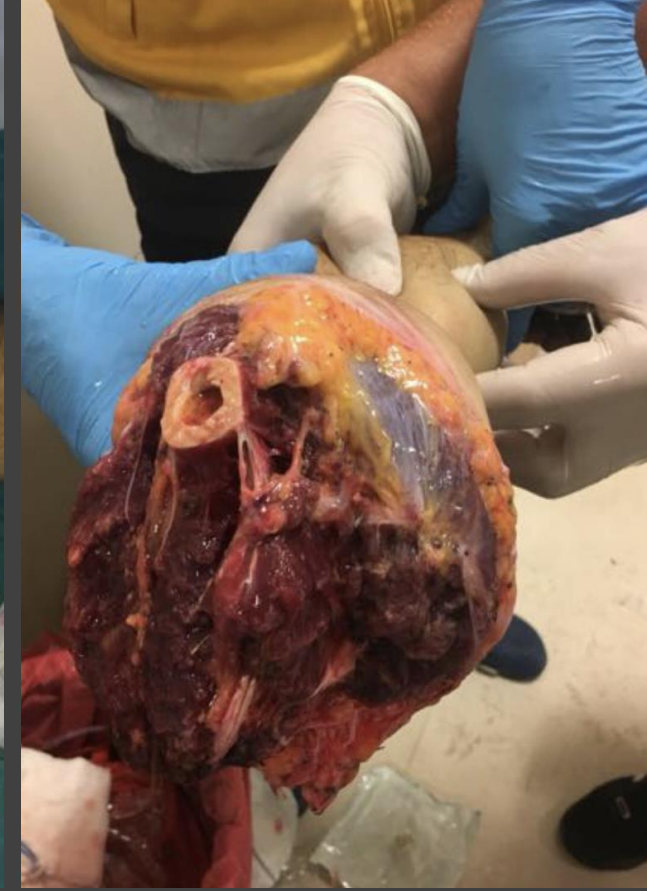

1/3 PROKSİMAL SEVİYE KOL AMPUTASYONU

- MAKSİMUM 4 SAAT İÇİNDE ARTERYEL KAN DOLAŞIMI SAĞLANMALI
- AMPUTAT TRANSPORTU ÇOK ÖNEMLİ

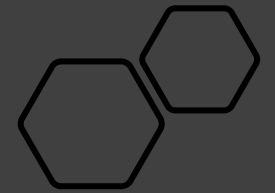

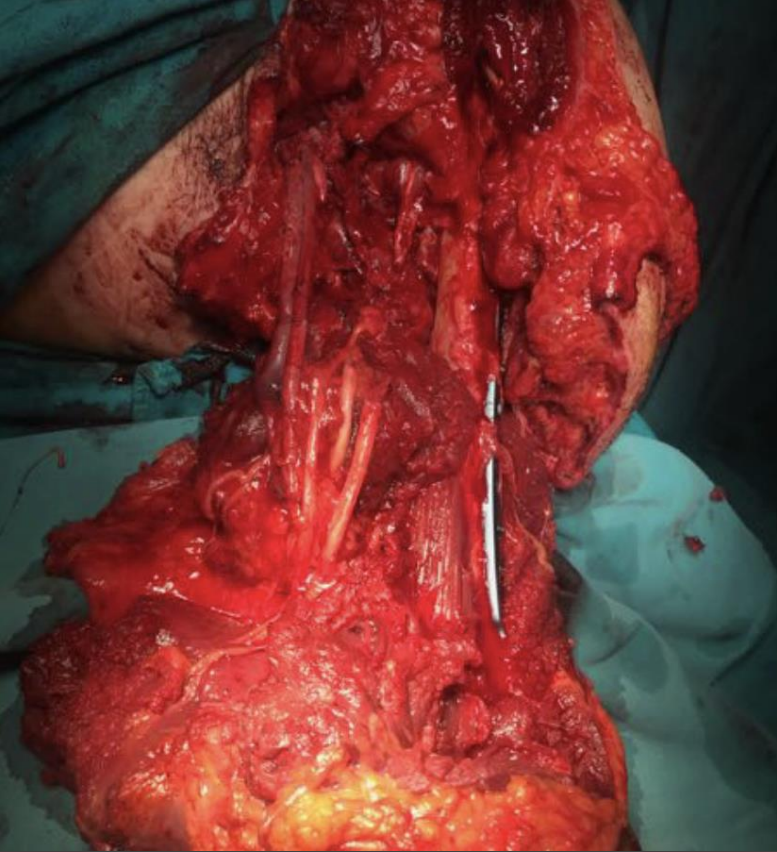

- BRAKİAL PLEXUS DİSTAL ONARIMI
- ARTER SİNİR VEN MİKROCERRAHİ ONARIMLARI.
- KAS ONARIMLARI

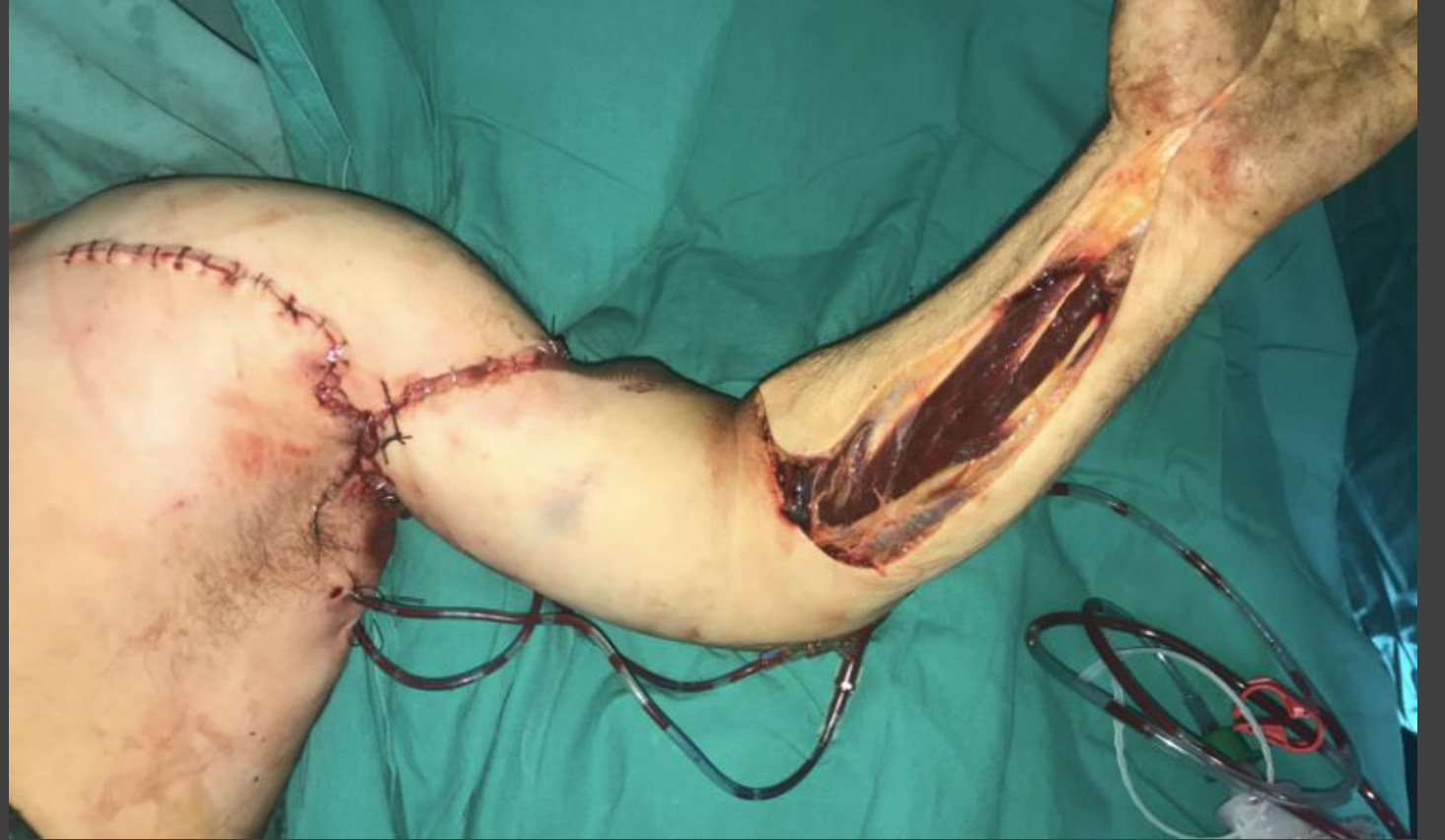

- FASİYOTOMİ AÇILIR.



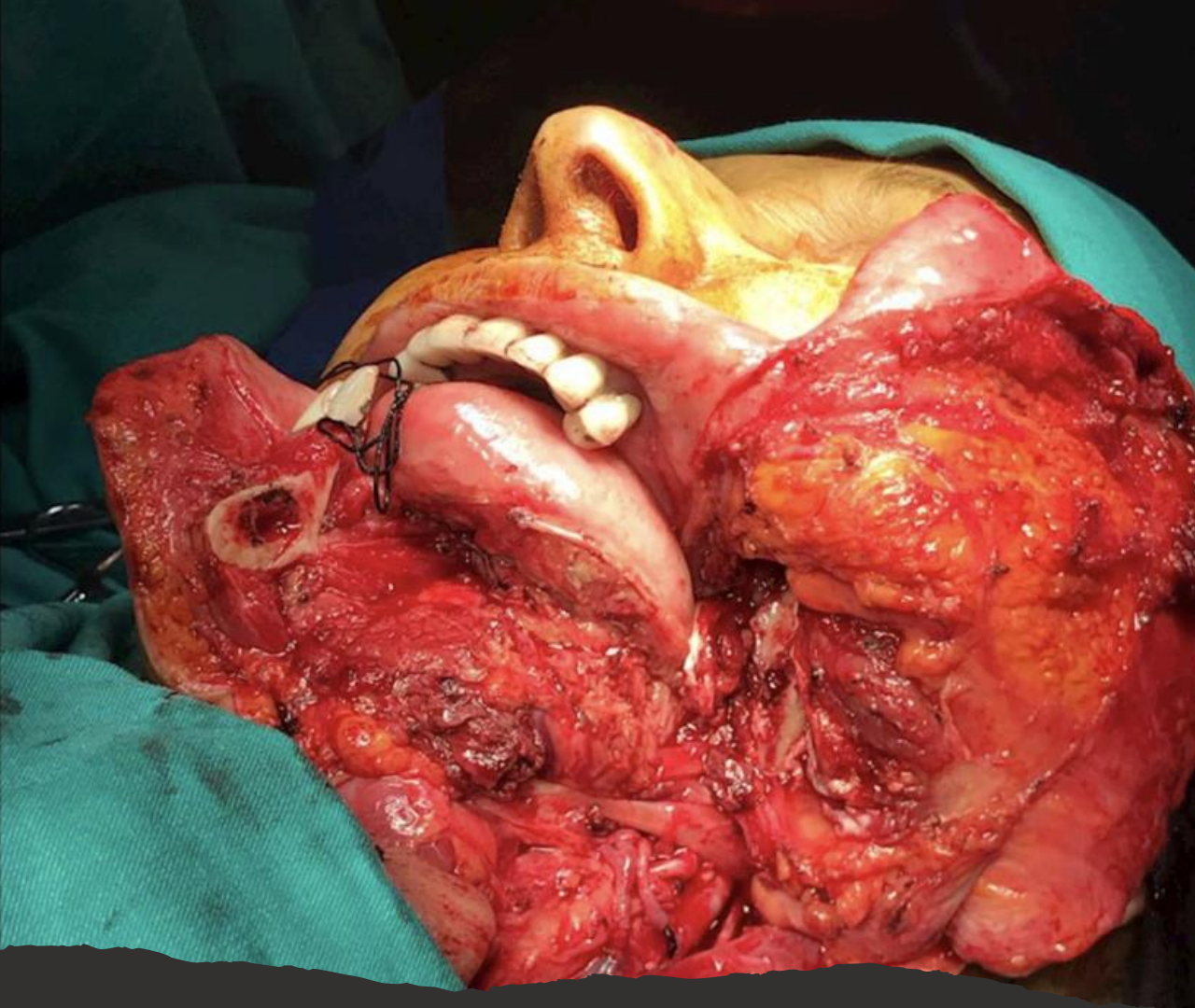

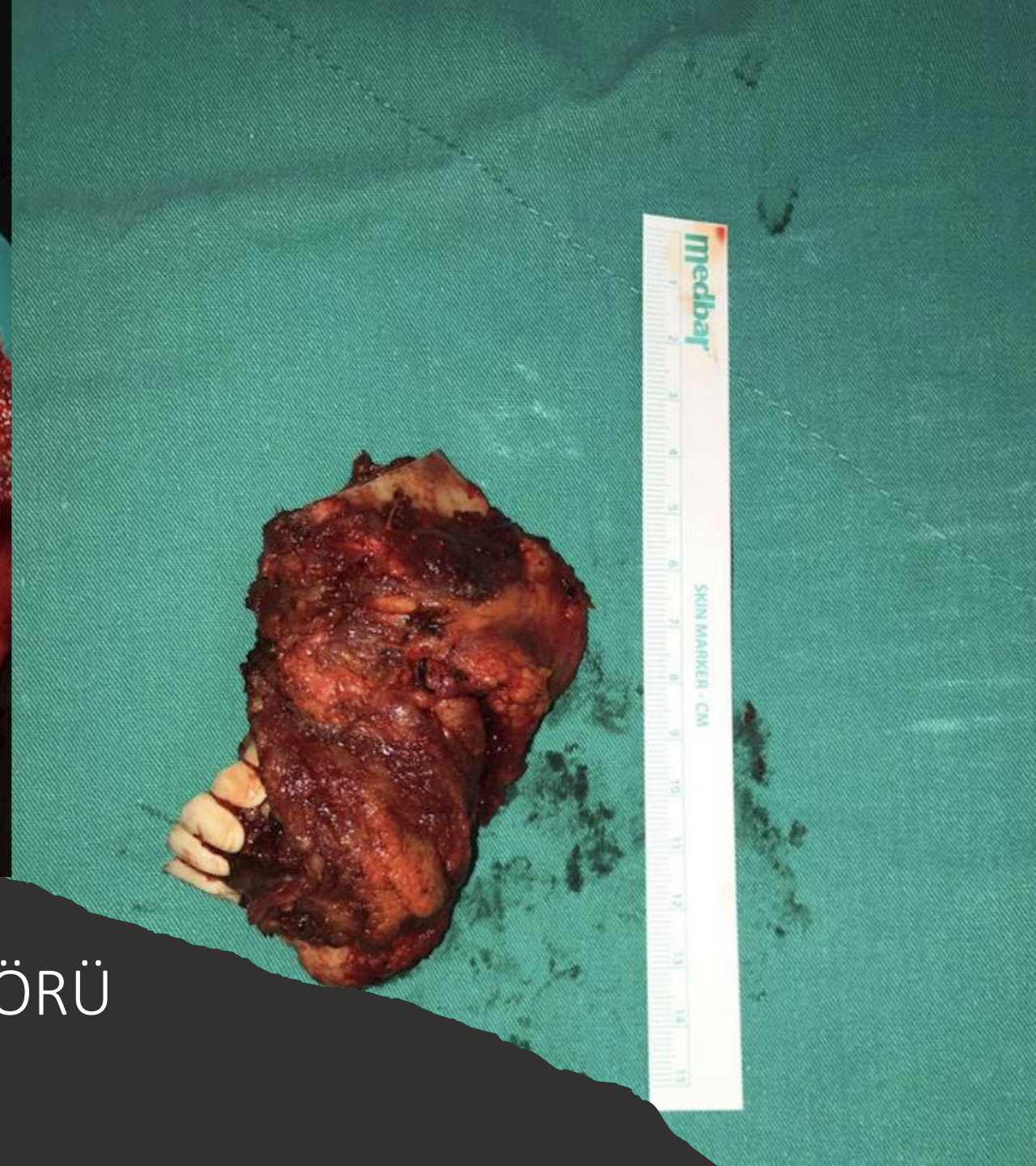

MANDİBULA – AĞIZ TABANI TÜMÖRÜ
SERBEST FLAP İLE ONARIM

SERBEST OSTEOKUTANÖZ FİBULA FLEBİ





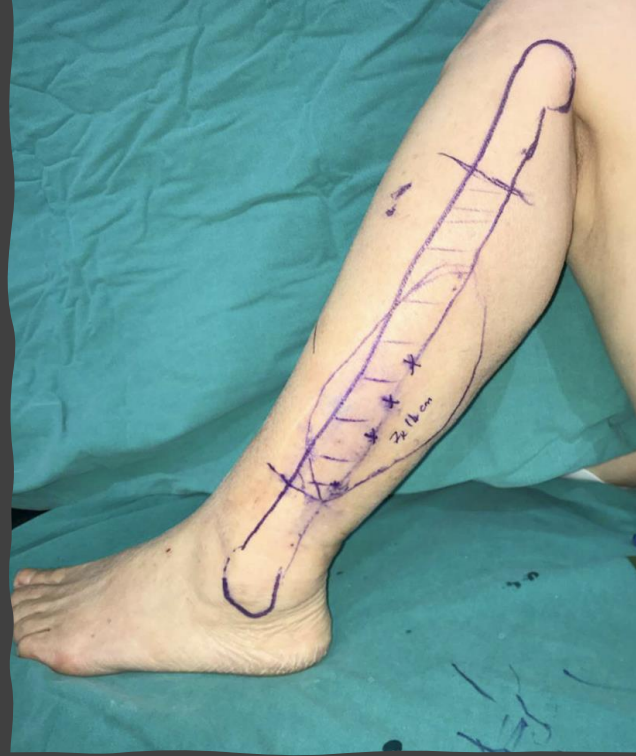

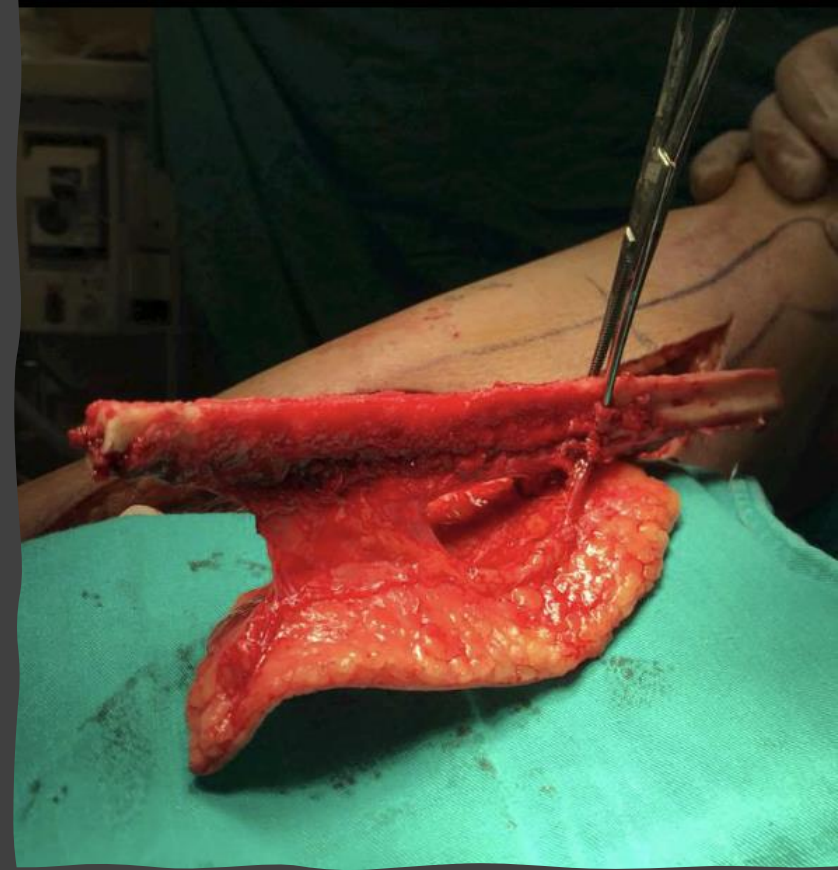

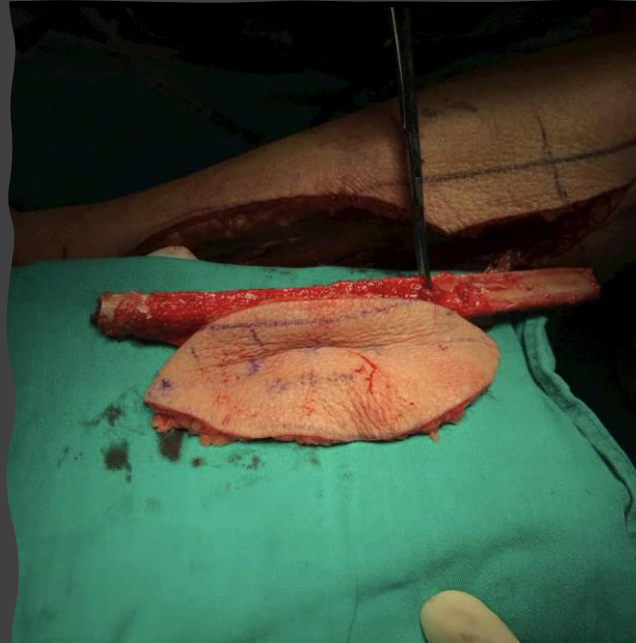

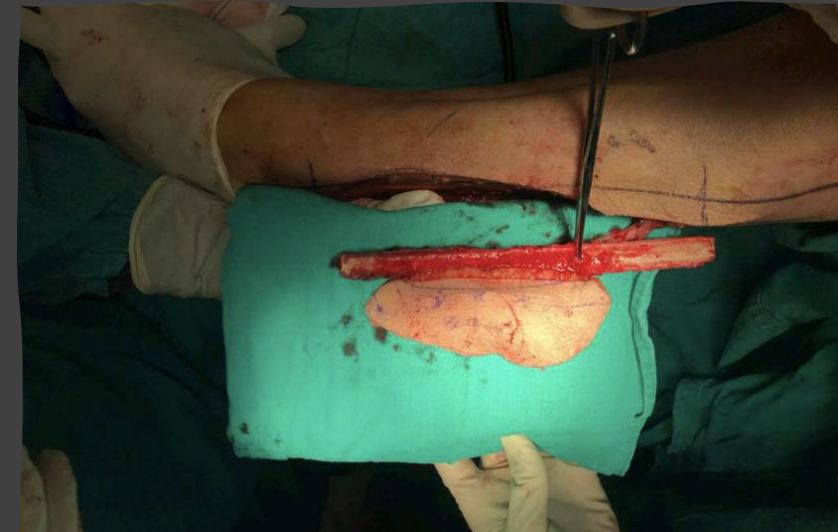

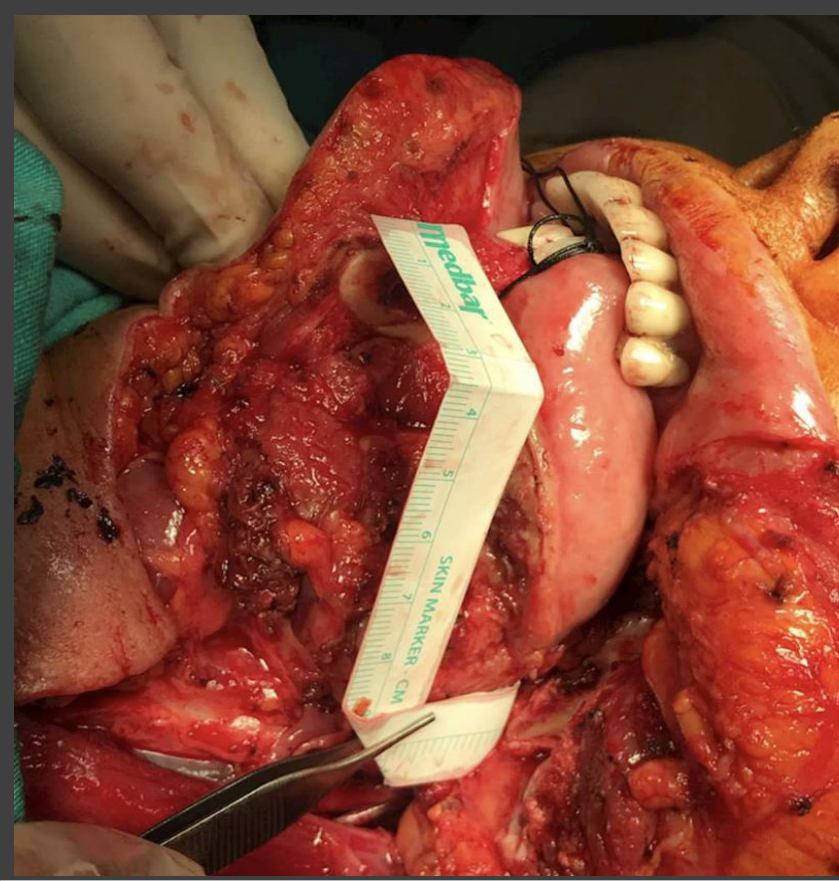

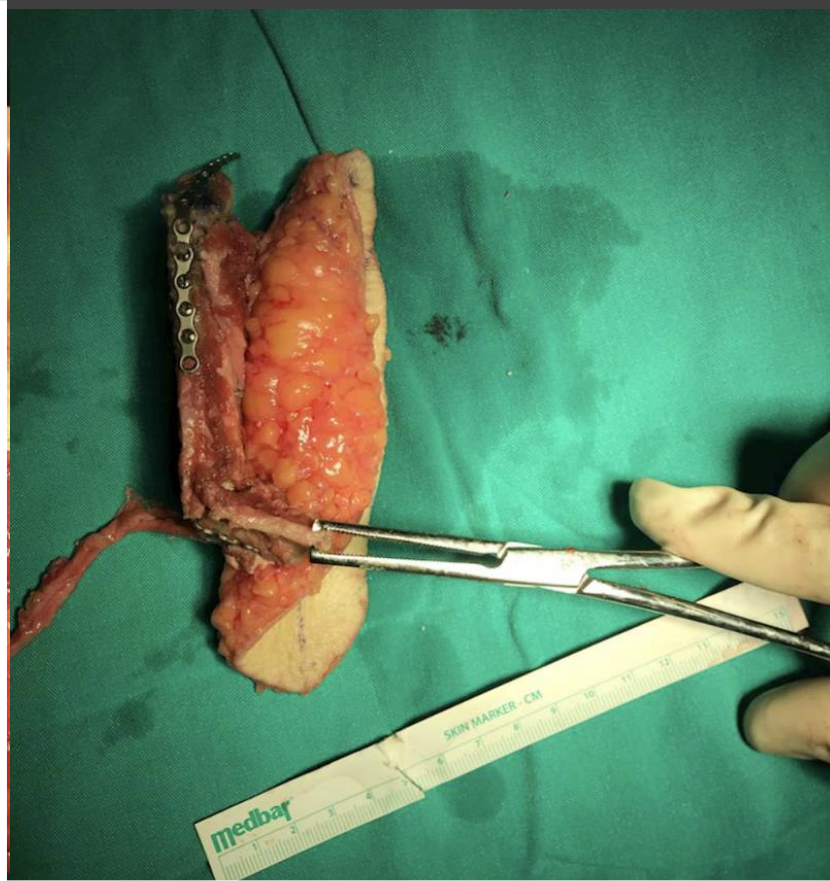

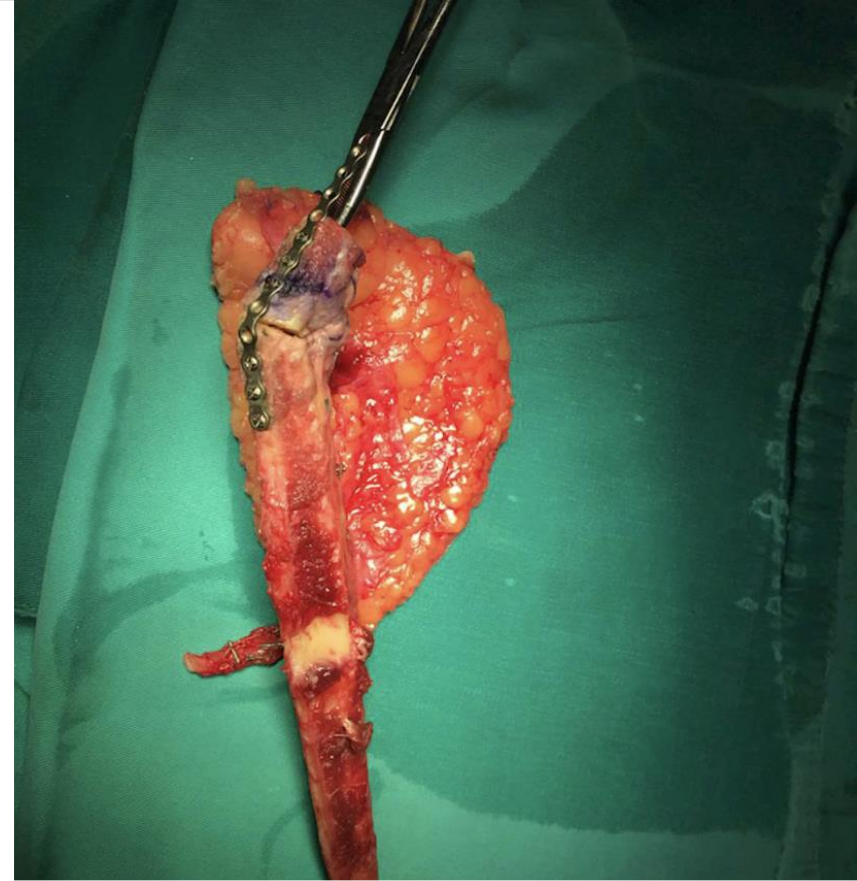

3 BOYUTLU TASARIM MANDİBULA REKONSTRÜKSİYONU





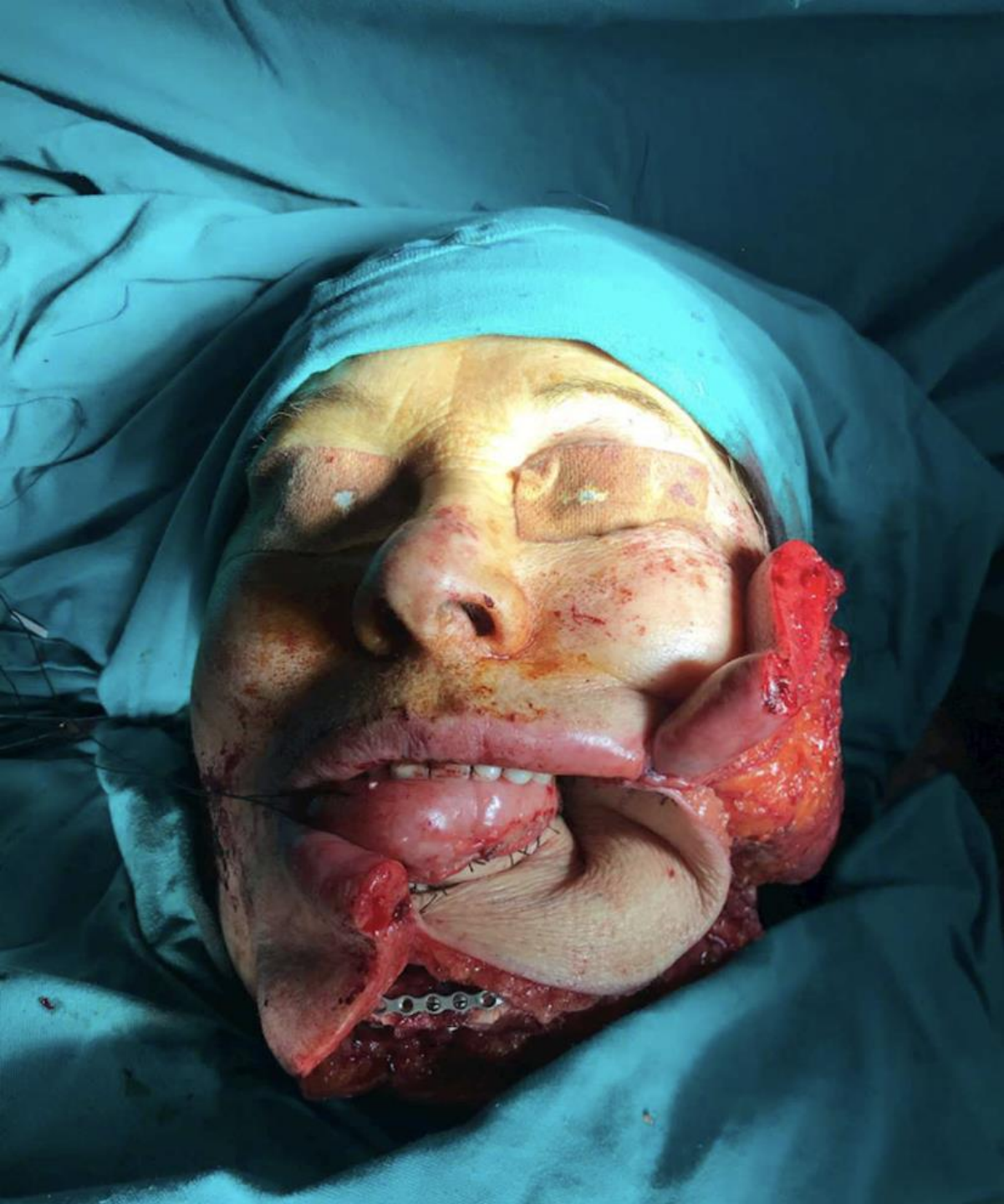

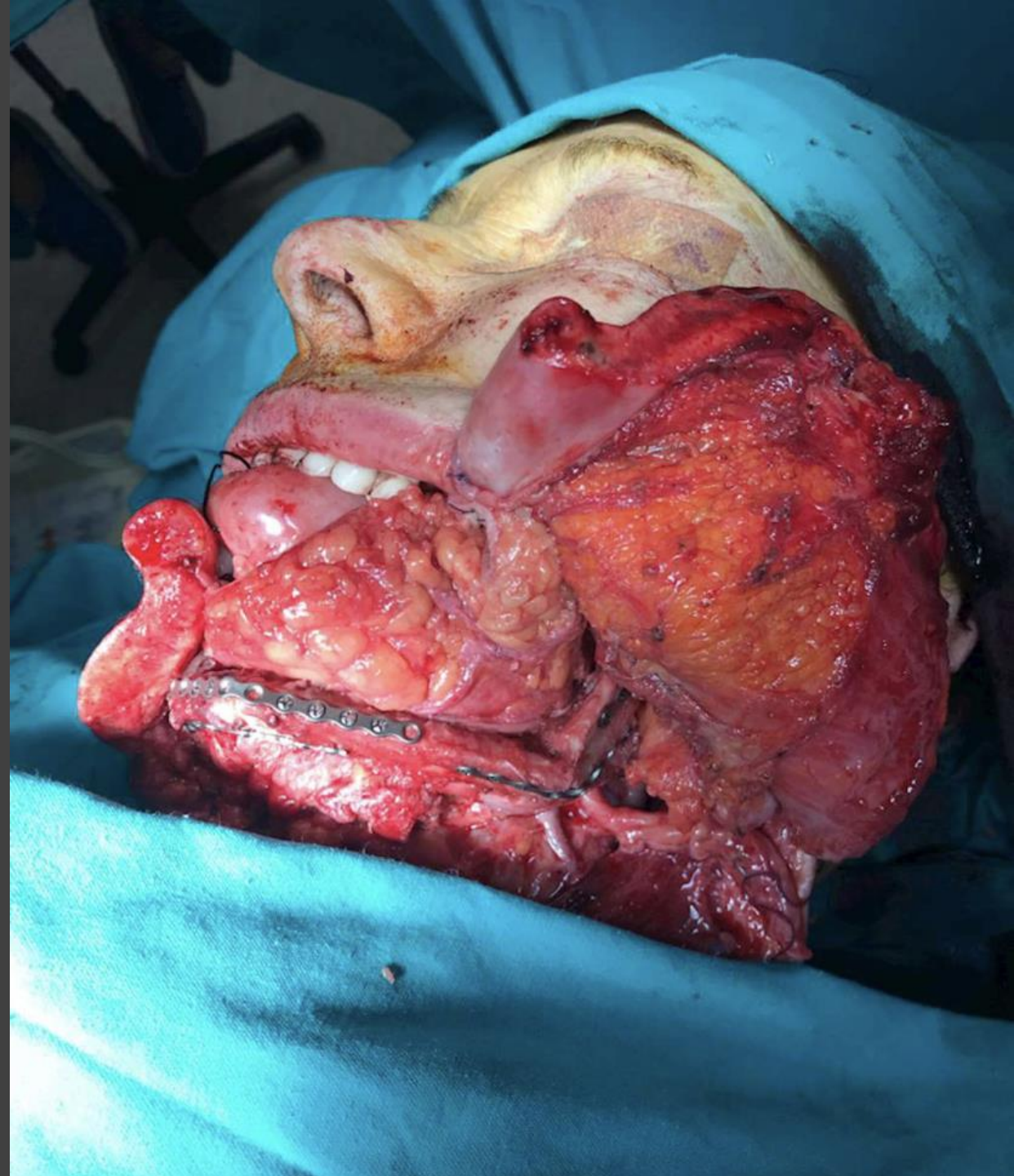

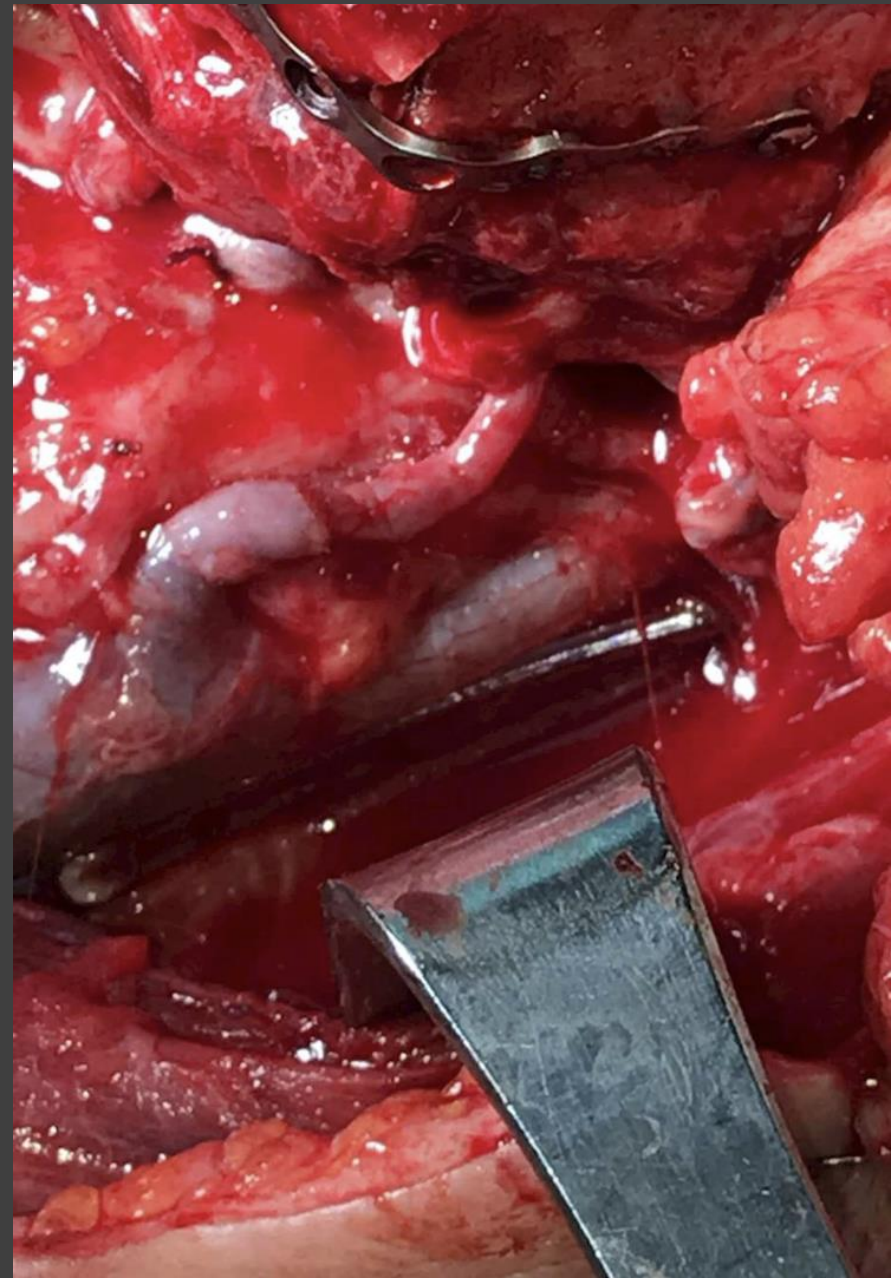

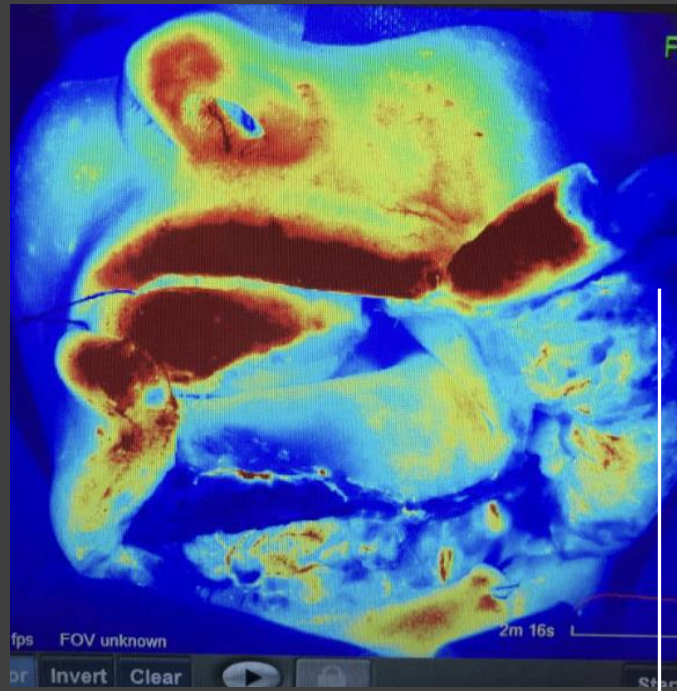

MİKROCERRAHİ ANASTAMOZLARI



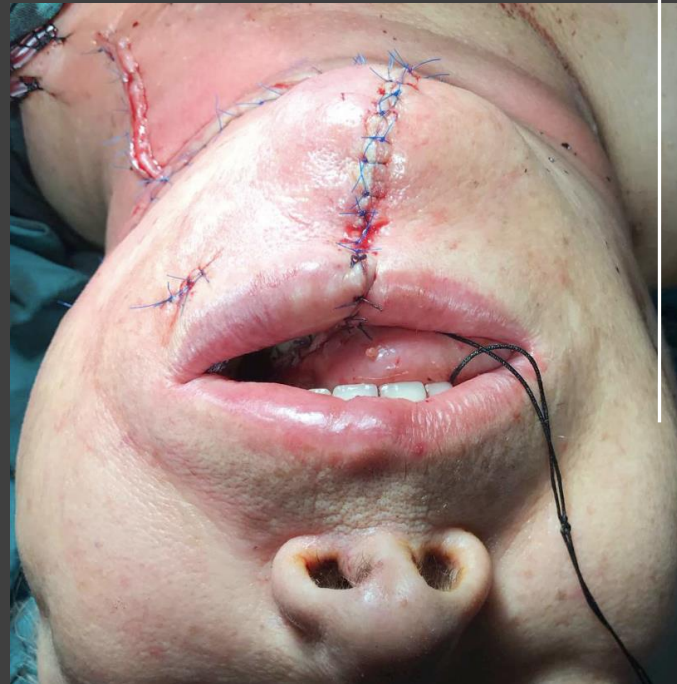

ATEŞLİ SİLAH YARALANMASI





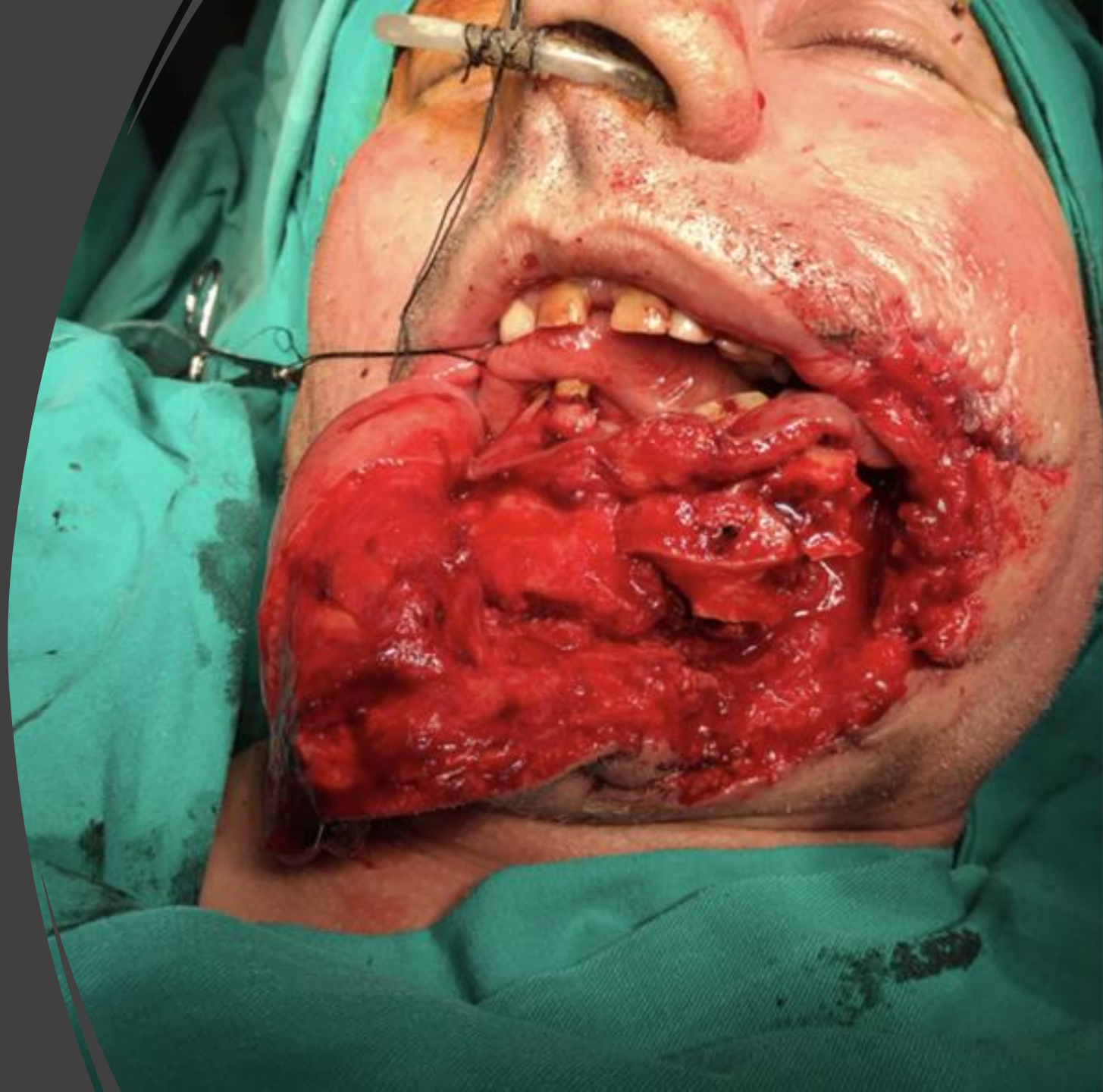

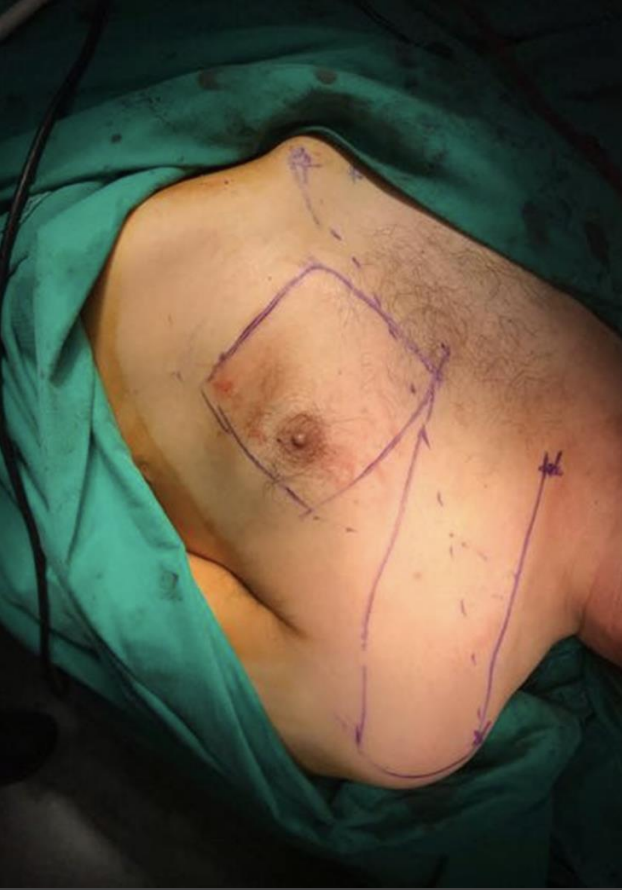

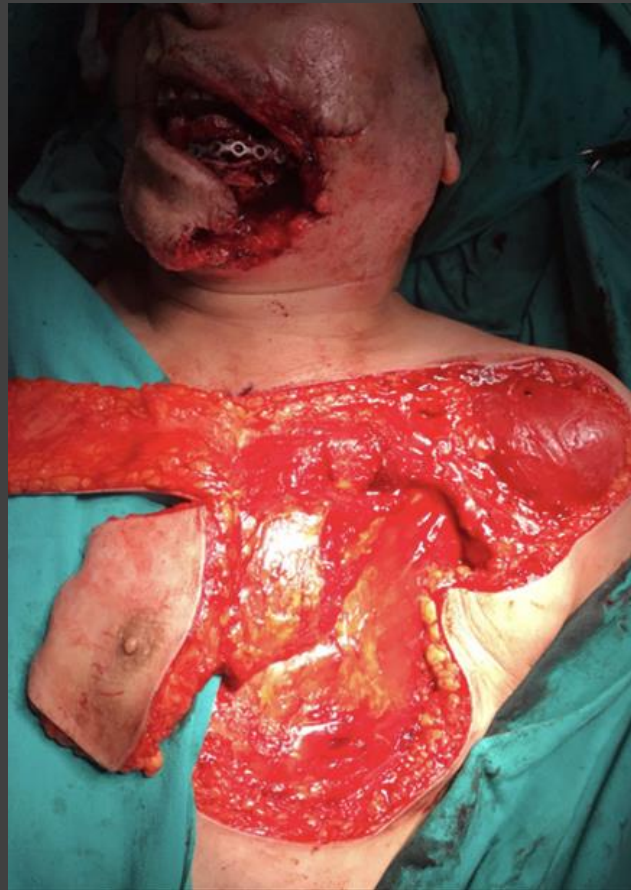

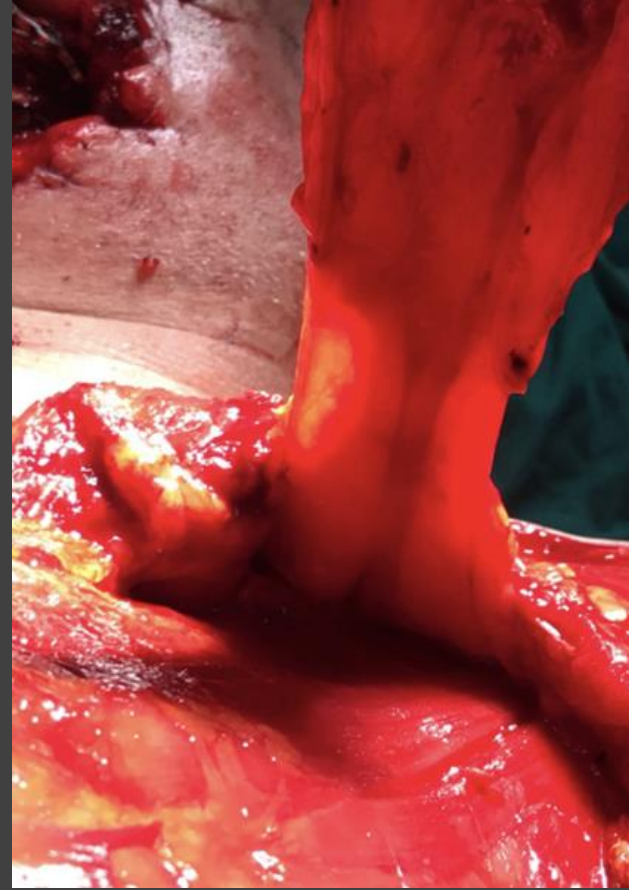

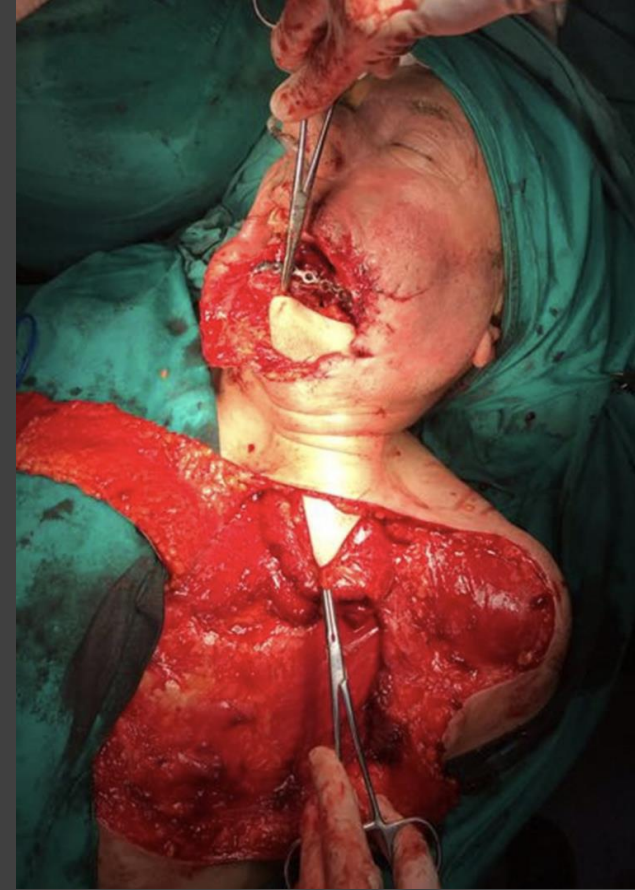

PEKTORALİS MAJOR
KAS-DERİ FLEBİ





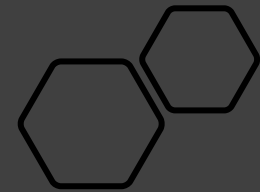

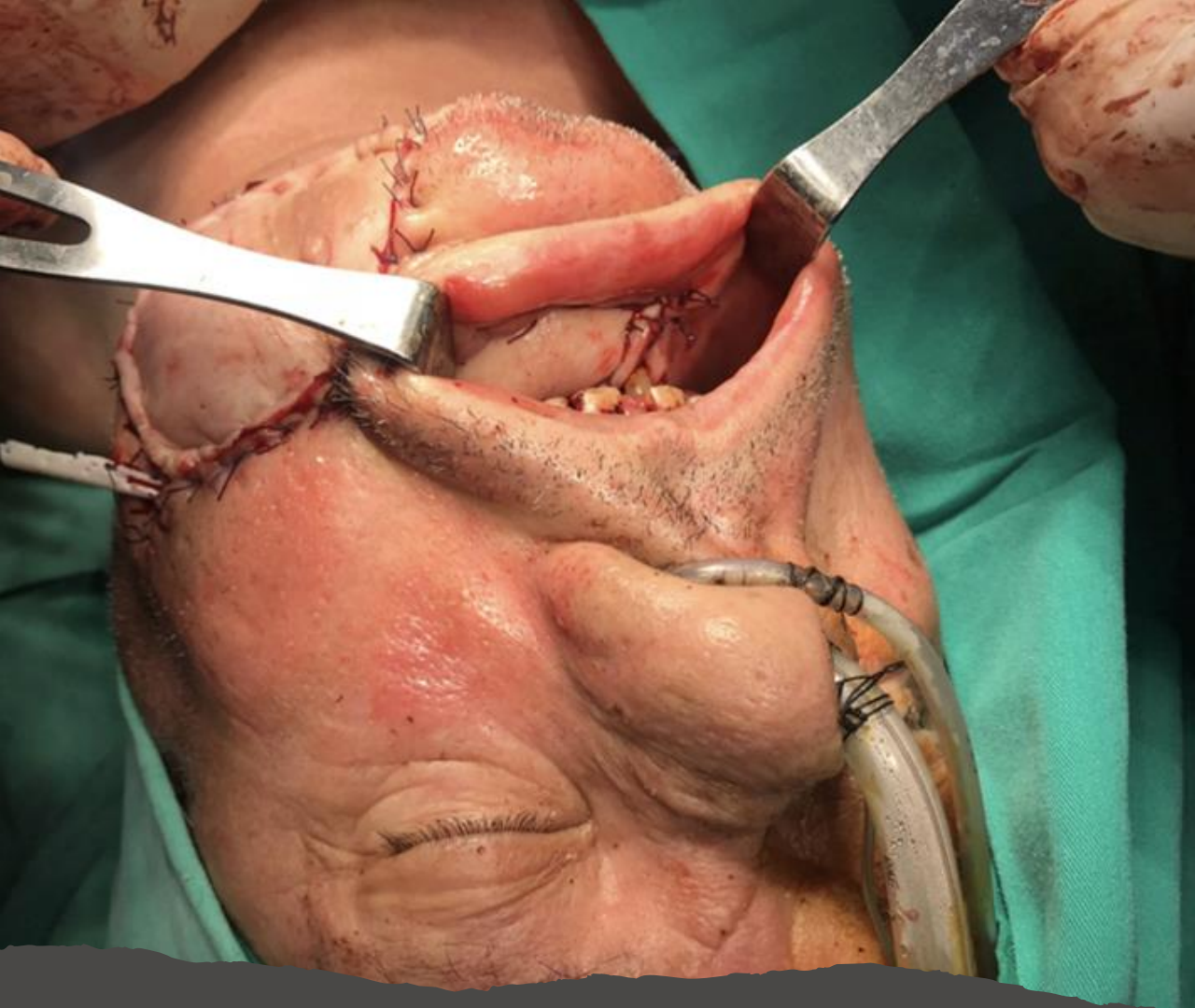

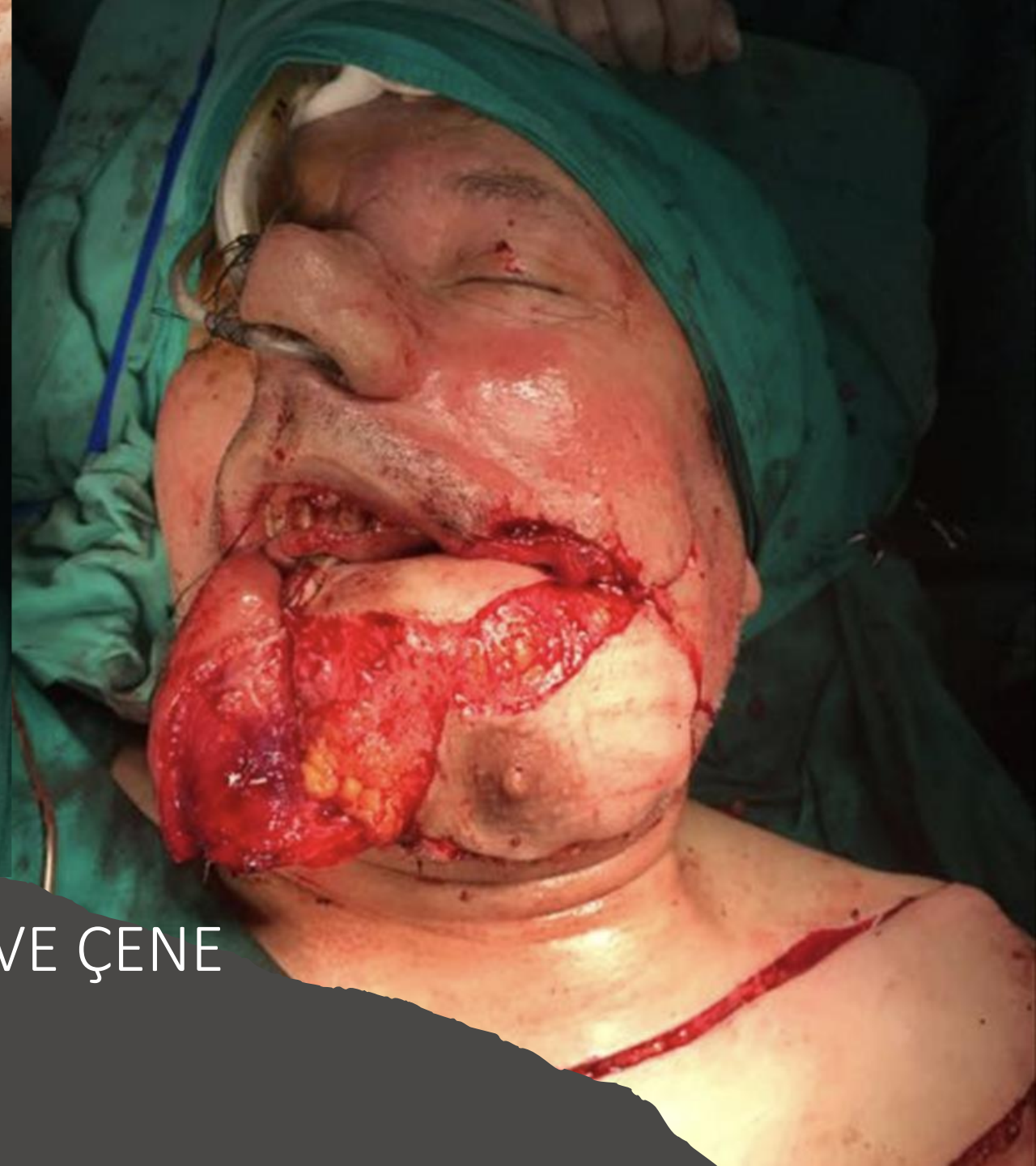

PEKTORAL FLEP İLE AĞIZ TABANI VE ÇENE
REKONSTRÜKSİYONU



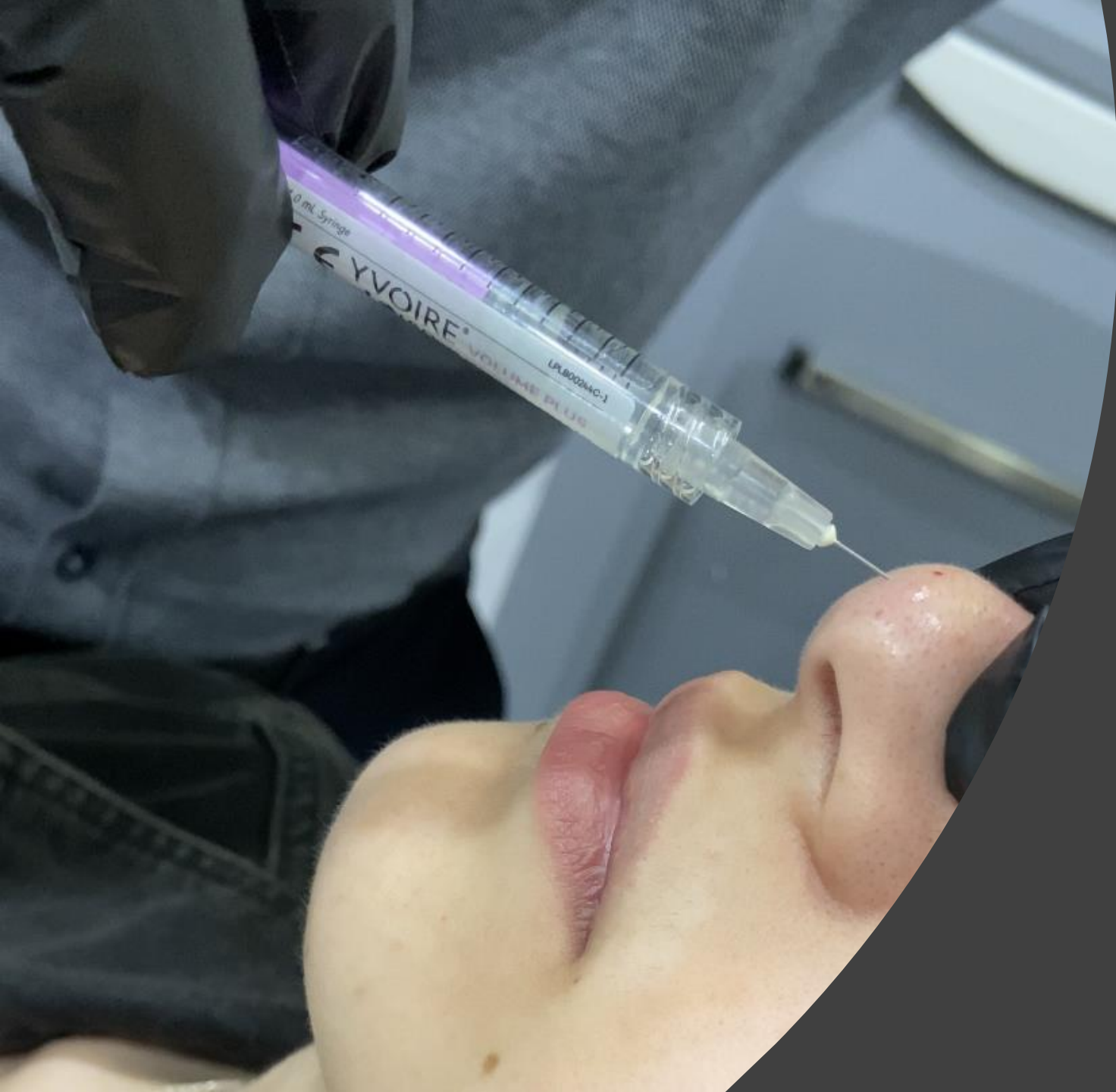

MEDİKAL ESTETİK

DOLGU UYGULAMALARI

- Dudak dolgusu
- Burun dolgusu
- Orta yüz dolgusu
- Göz altı dolgusu
- Şakak dolgusu
- Nazolabial dolgu
- Marionette lines
- Jawline dolgusu

Dudak Dolgusu



Dudak Dolgusu



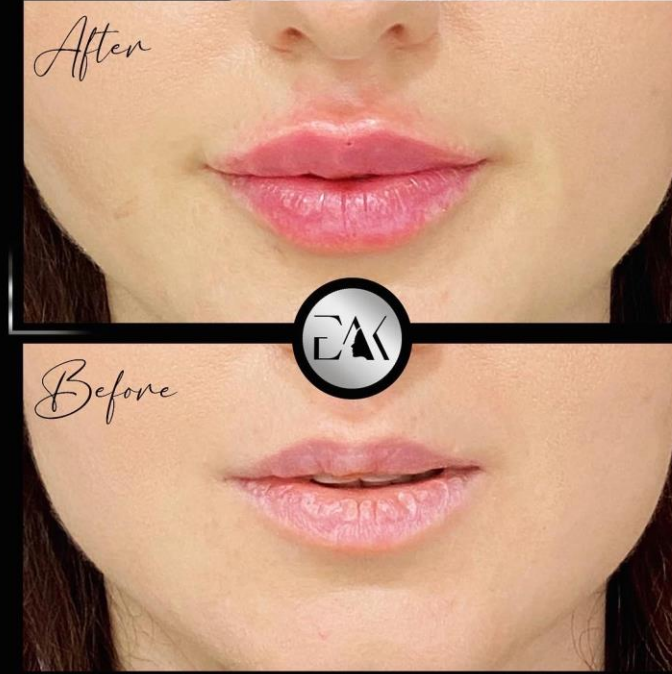

Dudak Dolgusu



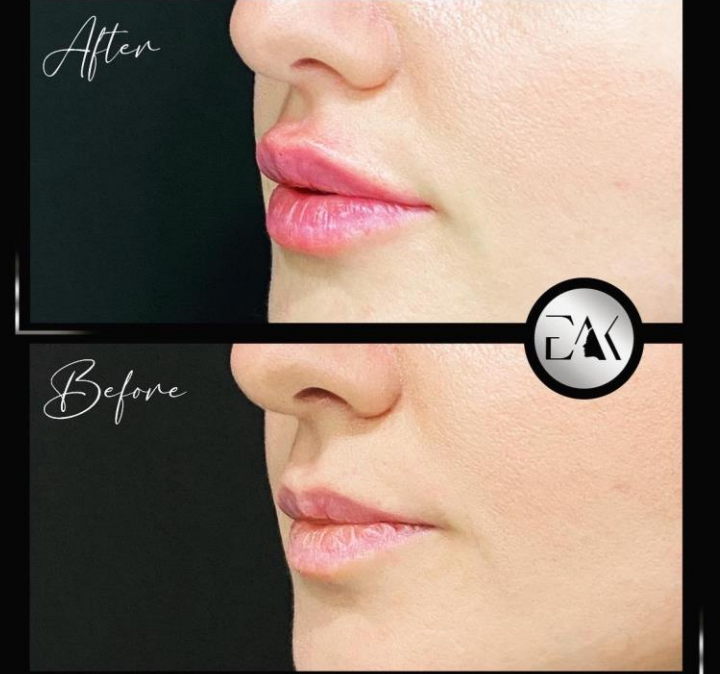

DUDAK DOLGUSU

BURUN DOLGUSU

Burun
+ Dolgusu

DR. AGAH



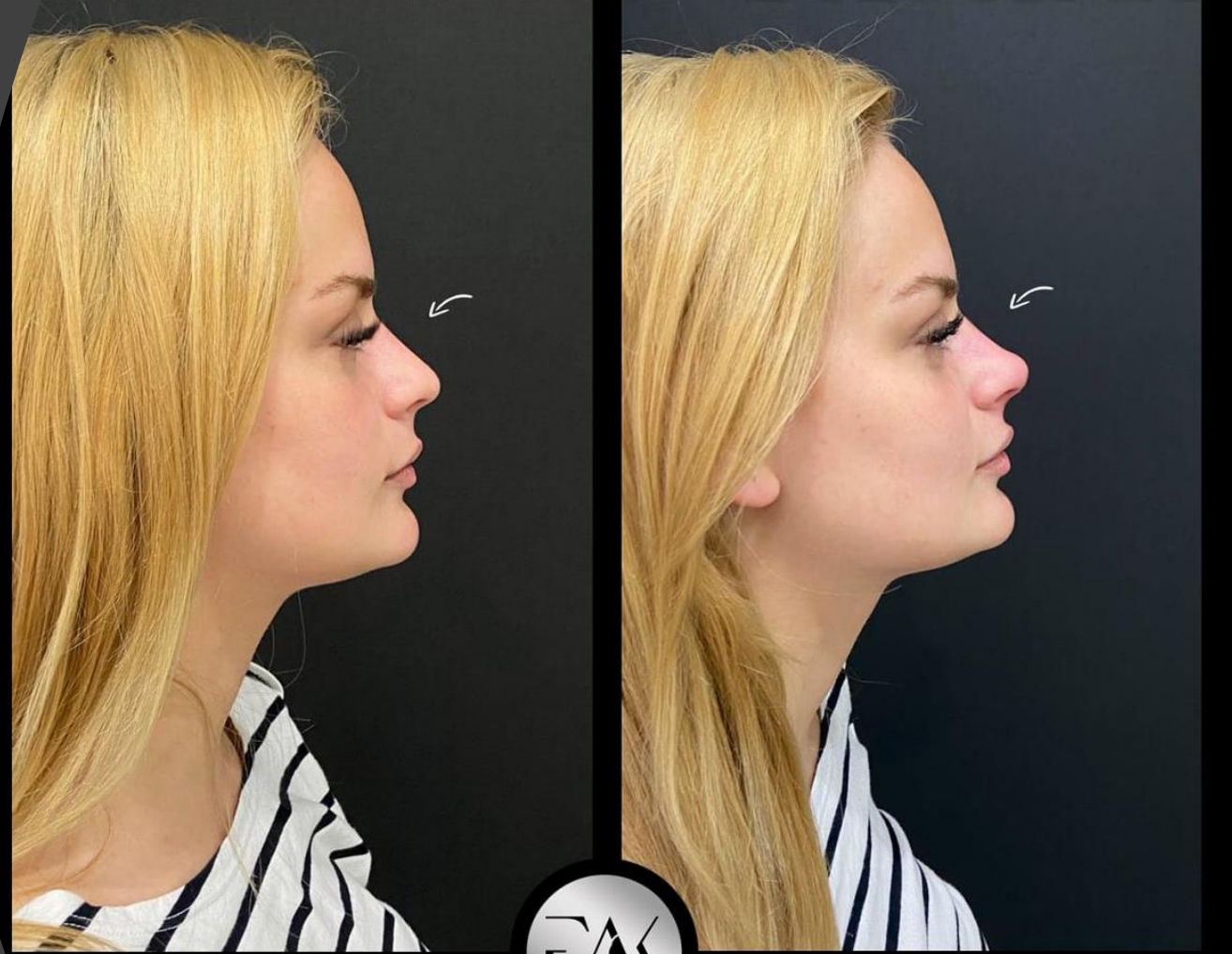

Before



After

#sagliğızelliğinikeşfet

- NASOLABIAL DOLGU
+ DUDAK DOLGUSU

Dudak
DOLGU

NAZOLABIAL
DOLGU

After



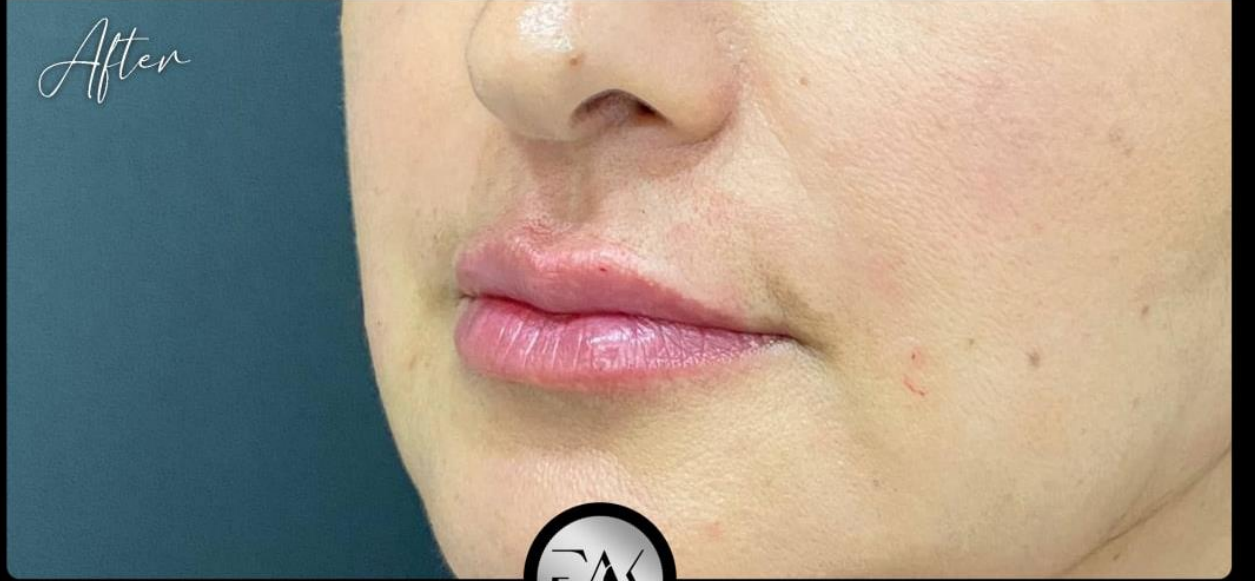

Before



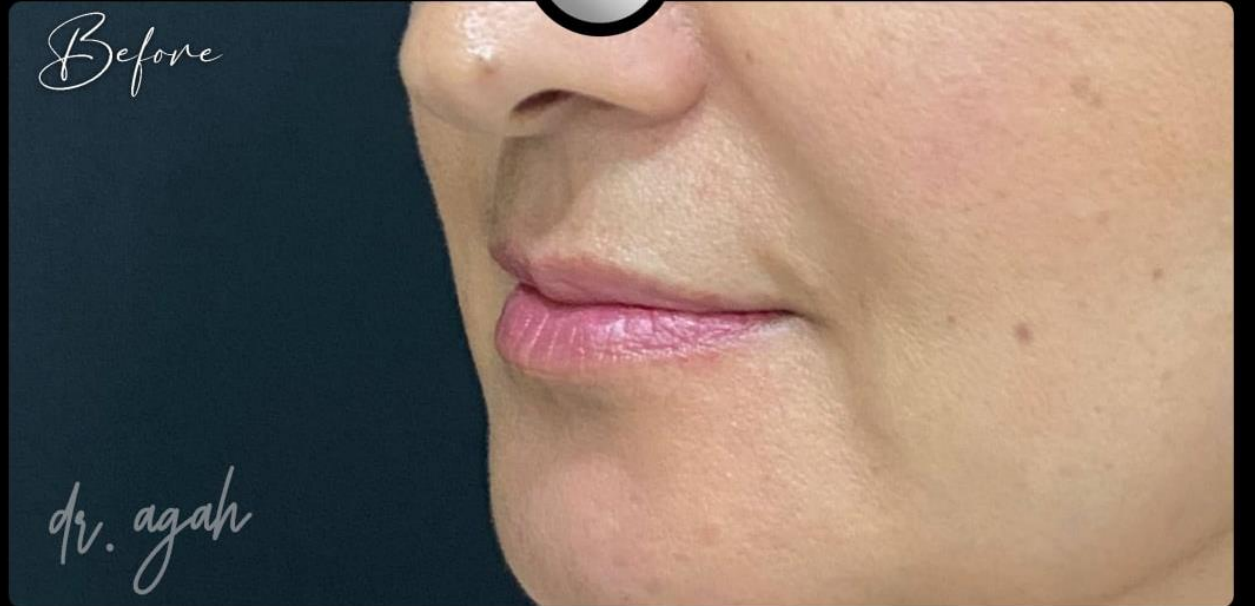

dr. agah

Botulinum Toksin Uygulamaları

- -ÜST-ORTA-ALT yüz uygulamaları
 - Terleme botoksu
 - Migren botoksu

PRP ve Mezoterapi uygulamaları



•TEŞEKKÜRLER...